A QUANTITATIVE STUDY OF MYOEPITHELIAL CELLS IN FINE NEEDLE ASPIRATE FROM BREAST LUMPS.

By

DR. TOSHI AGARWAL

Dissertation submitted to the

BLDE (Deemed to be University), Vijayapura, Karnataka



In partial fulfilment of the requirements for the award of the degree of

DOCTOR OF MEDICINE IN PATHOLOGY

Under the Guidance of

DR. SUREKHA B. HIPPARGI M.D, Professor Department of Pathology

BLDE (Deemed to be University), SHRI B.M. PATIL MEDICAL COLLEGE, HOSPITAL & RESEARCH CENTRE, VIJAYAPURA, KARNATAKA.

2021

DECLARATION BY THE CANDIDATE

I hereby declare that this dissertation entitled "A QUANTITATIVE STUDY OF MYOEPITHELIAL CELLS IN FINE NEEDLE ASPIRATE FROM BREAST LUMPS" is a bonafide and genuine research work carried out by me under the guidance of DR. SUREKHA B. HIPPARGI, Professor, Department of Pathology, BLDE (Deemed to be University) Shri B. M. Patil Medical College, Hospital & Research Centre, Vijayapura, Karnataka.

o forhi

Date: 29-09-2020

DR. TOSHI AGARWAL

Place: Vijayapura

CERTIFICATE BY THE GUIDE

This is to certify that the dissertation entitled "A QUANTITATIVE STUDY

OF MYOEPITHELIAL CELLS IN FINE NEEDLE ASPIRATE FROM

BREAST LUMPS" is a bonafide research work done by DR. TOSHI AGARWAL

in partial fulfilment of the requirements for the degree of **Doctor of Medicine** (Pathology).

Supporgi

Date: 29-09-2020

Place: Vijayapura

DR. SUREKHA B. HIPPARGI

Professor Department of Pathology, BLDE (Deemed to be University), Shri B. M. Patil Medical College, Hospital & Research Centre, Vijayapura, Karnataka

ENDORSEMENT BY HEAD OF DEPARTMENT

This is to certify that the dissertation entitled "A QUANTITATIVE STUDY OF MYOEPITHELIAL CELLS IN FINE NEEDLE ASPIRATE FROM BREAST LUMPS" is a bona fide research work done by DR. TOSHI AGARWAL under the guidance of DR. SUREKHA B. HIPPARGI, Professor, Department of Pathology, Shri B. M. Patil Medical College, Hospital & Research Centre, Vijayapura, in partial fulfilment of the requirements for the degree of Doctor of Medicine (Pathology).

SovA

Date: 29-09-2020

Place: Vijayapura

DR. S. U. ARAKERI

Professor and H.O.D, Department of Pathology, BLDE (Deemed to be University), Shri B.M. Patil Medical College, Hospital & Research Centre, Vijayapura, Karnataka

ENDORSEMENT BY PRINCIPAL /HEAD OF THE INSTITUTION

This is to certify that the dissertation entitled "A QUANTITATIVE STUDY OF MYOEPITHELIAL CELLS IN FINE NEEDLE ASPIRATE FROM BREAST LUMPS" is a bona fide research work done by DR. TOSHI AGARWAL under the guidance of DR. SUREKHA B. HIPPARGI, Professor, Department of Pathology, Shri B. M. Patil Medical College, Hospital & Research Centre, Vijayapura, in partial fulfillment of the requirements for the degree of Doctor of Medicine (Pathology).

Date: 29-09-2020

Place: Vijayapura

DR. ARAVIND V. PATIL

Principal, BLDE (Deemed to be University), Shri B.M. Patil Medical College, Hospital & Research Centre, Vijayapura, Karnataka.

COPYRIGHT

DECLARATION BY THE CANDIDATE

I hereby declare that the BLDE (Deemed to be University), Karnataka shall have the rights to preserve, use and disseminate this dissertation / thesis in print or electronic format for academic / research purpose.

of for his

Date: 29-09-2020

Place: Vijayapura

DR. TOSHI AGARWAL

© BLDE (Deemed to be University) VIJAYAPUR, KARNATAKA

ACKNOWLEDGEMENT

It is most appropriate to begin by expressing my gratitude to the Almighty for all His blessings.

I would like to express my sincere and deepest gratitude to my teacher and guide **Dr. SUREKHA B. HIPPARGI, Professor, Department of Pathology**, for her time, patience, suggestions, encouragement and invaluable guidance throughout my study. I could not have envisaged a better advisor and mentor for my study. I am equally obliged to **Dr. S. U. Arakeri, Professor and H.O.D, Department of Pathology** for her invaluable suggestions throughout this study. She has had a profound influence on both my personal growth and professional pursuits.

I am privileged to have such an approachable and supportive staff. I am thankful to **Dr. R.M. Potekar** Prof, **Dr. Prakash M. Patil** Assoc Prof, **Dr. Vijayalaxmi S. Patil** Assoc. Prof, **Dr. Savitri M. Nerune** Assoc prof, **Dr. Mamatha Kariyappa** Assoc prof, **Dr. Sneha Jawalkar** Asst Prof, **Dr. Satish Arakeri**, Asst Prof **Dr. Sai Kulkarni**, **Dr. Anil K. Reddy** and former faculty **Dr. B R Yelikar** Prof, **Dr. Mahesh H Karigoudar** Prof, for their advice, supervision, concern and feedback during this period.

I am deeply indebted to my parents **Dr. Anil Kumar Agarwal** and **Mrs. Neeru Agarwal** and my brother **Anirudh Agarwal** for their constant encouragement and moral support that helped me to complete my dissertation work.

Special thanks to my dearest friends **Dr. Silky Singh, Dr. Vartika Ratan Kothia, Dr. Prajwal Patil, Dr. Bithika Dey** and **Dr. Maitreyi Ojha Sharma** my seniors **Dr. Shilpa Gupta, Dr. Prashant Rajput** and **Dr. Afra Taqdees** and juniors who have helped me during my work.

I also express my sincere thanks to **Dr. Mohd Shahnawaz, Assistant Prof. Dept. of Community Medicine** for sharing her expertise at statistics and making it seem uncomplicated.

I am also extremely fortunate to have a caring, approachable and supportive department, who has advised and mentored me and made it possible for me to expedite this dissertation.

I am grateful to all the Technicians and non-teaching staff of the Department of Pathology.

Last but not the least, my sincere gratitude to all my study subjects for their contribution to this study.



Date: 29-09-2020

DR. TOSHI AGARWAL

Place: Vijayapura

LIST OF ABBREVATIONS

| FNAC - Fine Needle Aspiration Cytology | TDLU-Terminal Duct Lobular Unit | | |
|--|---|--|--|
| ME Cells – Myoepithelial Cells | MGG- May Grunwald Geimsa | | |
| ROC – Receiving Operating Characteristics | H & E – Haematoxylin and eosin | | |
| DCIS – Ductal Carcinoma In Situ | PAP- Papanicolaou's and Pap | | |
| LCIS – Lobular Carcinoma In Situ | N:C Ratio- Nucleo- Cytoplasmic Ratio | | |
| IDC – Infiltrating Ductal Carcinoma | IHC - Immunohistochemistry | | |
| ILC - Infiltrating Lobular Carcinoma | HPF – High Power Field | | |
| ADH – Atypical Ductal Hyperplasia | RT-PCR- Reverse Transcriptase Polymerase | | |
| TP – True Positive | Chain Reaction | | |
| TN – True Negative | DNA- Deoxyribonucleic acid | | |
| FP – False Positive | RNA- Ribonucleic Acid | | |
| FN – False Negative | SMA – Smooth Muscle Actin | | |
| NPV – Negative Predictive Value | HMW- High Molecular Weight | | |
| PPV – Positive Predictive Value | NST – No Special Type | | |
| | | | |
| | | | |

ABSTRACT

BACKGROUND

Fine needle aspiration cytology (FNAC) is a treasured tool in the evaluation of breast abnormalities. The main goal of breast FNA is to differentiate between benign or malignant lesions. Clinical and/or radiological findings are also correlated to avoid unnecessary surgery and to provide with a preoperative diagnosis of malignancy to allow proper patient counselling and definitive clinical management.

The bimodal pattern of aggregates of cohesive epithelial cells myoepithelial cells and scattered single, bare, bipolar nuclei are diagnostic of benign tumor and non-neoplastic breast lesion. Studies in regard with the quantification and differentiation among different benign lesions on the basis of quantification of ME cells are quite few. This aspect therefore merits further investigations.

OBJECTIVES OF THE STUDY

To quantify the myoepithelial cells (ME cells) and to know the diagnostic utility of myoepithelial cells in aspirates of various breast lesions.

MATERIALS AND METHODS

All patients with breast lumps referred to the cytology section of the department of the Pathology Shri B.M. Patil Medical College, Hospital and Research Centre, BLDE (Deemed to be University) Vijayapura, for aspiration cytology were studied. A total of 124 cases were studied. A 22 or 23 gauge needle was used with 10 ml syringe for aspiration of material. Smears from aspirates were stained and mounted for microscopic evaluation.

Quantitative estimation of ME cells per 1000 ductal cells with at least 20hpf (x40) were scanned and areas with the least overlapping of cells were selected. Number of ME cells was correlated with the cytological diagnosis. ME cells were counted as the cell with same or smaller size than that of epithelial cells with bipolar shape, dense, homogeneous chromatin, smooth nuclear outline without any nucleoli, with definable cytoplasm, distributed within the epithelial clusters.

RESULTS

124 cases were included in the present study. The cases were between 04-84 years of age. The maximum number of cases were in 21-30 years age group (37.1%). The right breast was involved more than the left breast having 62 cases (50%) and 59 cases (47.6%) respectively, followed by 3 cases (2.4%) having bilateral involvement. Overall most common quadrant involved was superolateral (51 cases, 41.1%).

Out of 124 cases, 100 cases (80.6%) were benign and 24 cases (19.4%) were malignant. The mean of ME cells in benign lesions was 342.3 ± 130.7 , whereas the mean of ME cells in malignant lesions was 3.1 ± 5.7 . The difference in the number of ME cells in benign and malignant lesions was significant (<0.001).

Histopathology correlation was available for 30 cases (both benign and malignant), out of which 25 cases (83.3%) were concordant and 5 cases (16.7%) were discordant.

CONCLUSION

On quantification of ME cells, it was found that the mean of ME cells in benign lesions is greatly more when compared to malignant tumor and this difference was significant. Also it was found that there was a significant difference of mean of ME cells between benign non-neoplastic and benign neoplastic lesions. Hence, the quantification of ME cells helps to differentiate among various breast lesions.

KEYWORDS

Breast lumps, myoepithelial cells, benign, malignant, tumors.

| <u>SR.</u> <u>NO.</u> | TABLE OF CONTENTS | PAGE NO. |
|--------------------------|------------------------|-------------|
| 1. | Introduction | 1 |
| 2. | Objective of the Study | 2 |
| 3. | Review of Literature | 3 |
| 4. | Materials and Methods | 36 |
| 5. | Results | 21 |
| 6. | Discussion | 48 |
| 7. | Conclusion | 55 |
| 8. | Summary | 56 |
| 9. | Bibliography | 57 |
| 10. | Annexure - I | 62 |
| 11. | Annexure - II | 63 |
| 12. | Annexure - II | 65 |
| 13. | Key to Master Chart | 66 |
| 14. | Master Chart | 67 |

| TABLE NO. | LIST OF TABLES | <u>PAGE NO.</u> |
|-----------|---|-----------------|
| 1. | Cytological findings of benign/malignant Breast lesions | 9 |
| 2. | Distribution of cases according to Age | 24 |
| 3. | Distribution of Benign cases according to Age | 25 |
| 4. | Distribution of Malignant cases according to Age | 26 |
| 5. | Distribution of cases according to Sex | 27 |
| 6. | Distribution of cases according to Laterality | 28 |
| 7. | Distribution of cases according to Quadrant | 29 |
| 8. | Distribution of cases according to Single/Multiple breast lumps | 30 |
| 9. | Distribution of cases according to Benign/Malignant | 31 |
| 10. | Distribution of cases & ME cells according to Cytological Diagnosis | 32 |
| 11. | Presence/Absence of no. of ME cells in Benign/Malignant cases | 36 |
| 12. | Mean of ME cells in Benign/Malignant | 37 |
| 13. | Mean of ME cells in Benign non-neoplastic, Benign neoplastic & Malignant lesions | 37 |
| 14. | Test Characteristics | 39 |
| 15. | TP, FN, FP, TN | 40 |
| 16. | Cytohistological correlation showing Concordance and Discordance | 41 |
| 17. | Cytohistological correlation in Benign & Malignant cases | 42 |
| 18. | Cytohistological correlation: Case Wise | 43 |

| CHART NO. | LIST OF CHARTS | PAGE NO. |
|-----------|--|----------|
| 1. | Distribution of cases according to Age | 24 |
| 2. | Distribution of Benign cases according to Age | 25 |
| 3. | Distribution of Malignant cases according to Age | 26 |
| 4. | Distribution of cases according to Sex | 27 |
| 5. | Distribution of cases according to Laterality | 28 |
| 6. | Distribution of cases according to Quadrant | 29 |
| 7. | Distribution of cases according to Single/Multiple breast lumps | 30 |
| 8. | Distribution of cases according to Benign/Malignant | 31 |
| 9. | Distribution of cases according to Cytological Diagnosis | 33 |
| 10. | Case wise distribution of no. of ME cells/1000 ductal cells | 34 |
| 11. | Presence/ Absence of No. of ME cells in Benign/Malignant cases | 36 |
| 12. | Mean of ME cells in Benign/Malignant | 37 |
| 13. | Mean of ME cells in Benign non-neoplastic, Benign neoplastic &Malignant lesions | 38 |
| 14. | Test Characteristics | 39 |
| 15. | TP, FN, FP, TN | 40 |
| 16. | Cytohistological correlation showing Concordance and Discordance | 41 |

| FIGURE | LIST OF FIGURES | PAGE NO. |
|---------------|---|----------|
| <u>NO.</u> | | |
| 1. | Ductal epithelial cells in sheets 1000x Geimsa | 44 |
| 2. | ME cells Fibroadenoma 1000x PAP | 44 |
| 3. | Fibroadenoma 400x Geimsa | 44 |
| 4. | Benign pairs and Bipolar nuclei 1000x Geimsa | 44 |
| 5. | Gynecomastia 400x Geimsa | 45 |
| 6. | Atypical Ductal Hyperplasia, 400x PAP | 45 |
| 7. | Benign ductal proliferation without atypia 400x Geimsa | 45 |
| 8. | Benign ductal proliferation without atypia 1000x Geimsa | 45 |
| 9. | Benign Phyllodes tumor 1000x PAP | 46 |
| 10. | Papillary Neoplasm 100x PAP | 46 |
| 11. | Infiltrating Ductal Carcinoma. 1000X Geimsa | 46 |
| 12. | Infiltrating Ductal Carcinoma. 1000X PAP | 46 |
| 13. A &13 B | High Grade Invasive Carcinoma, 1000x Geimsa | 47 |
| 14. | ME cells 1000x PAP | 49 |
| 15. A &15 B | Invasive Carcinoma NST 400x H&E | 53 |

Introduction

Breast lesions are one of the most common lesions in women. There is a high incidence of breast cancer in developed and developing countries.¹

Fine needle aspiration cytology (FNAC) has most effective, simple, prompt, cost-effective and accurate diagnostic technique for diagnosis of breast lesions.¹ Sometimes there is difficulty in diagnosing lesions falling under a gray zones, so myoepithelial cells complement to distinguish between neoplastic and non- neoplastic as well as benign and malignant on cytological smears.²

Clinicians accept the requirement of acquiring prompt pathological correlation of any breast lump inferred to be benign or malignant. Type of disease is the most important prognostic factor at the time of presentation, so a reliable preoperative diagnosis is made for proper treatment and to reduce unnecessary surgical excision and proper management.³

Triple test includes FNAC along with the combination of clinical examination and mammography for diagnosing breast lesions like breast malignancies, which moreover highlights the importance of FNAC as a diagnostic and screening tool.¹

The presence of myoepithelial cells has long been recognized as a prominent feature of benign breast disease which distinguishes it from malignant lesions. However, its quantification has rarely explored. So, the quantification of myoepithelial cells will aid our understanding in distinguishing various lesions of the breast.²

Objective of the study:

To quantify the myoepithelial cells (ME cells) and to know the diagnostic utility of myoepithelial cells in aspirates of various breast lesions.

<u>Review of Literature</u>

<u>History -</u>

In the UK Dudgeon and Patrick⁴ in 1927 proposed the rapid microscopic diagnosis by needling of tumors. FNAC was first introduced in 1930's by Martin and Ellis^{5.}

Masood et al¹⁰ in 1995using immunocytochemistry (a monoclonal antibody against muscle specific actin) identified myoepithelial cells and demonstrated a significant difference of the number of myoepithelial cells in benign versus malignant tumors.

Olin PP et al⁸ in 1998 told that the fetal breast epithelial cells that form the breast bud express transforming growth factor a (TGF-a), a mitogen and differentiation factor that may mediate the growth-promoting effect of estrogen on the developing breast.

Cowin and Wysolmersld⁶ in 2010 and Van Keymeuelen et al⁷ in 2011 reviewed molecular mechanisms guiding embryonic mammary gland development and the potential role of stem cells in normal mammary development and maintenance.

Hoda SA et al⁹ in 2014 commented that myoepithelial cells appear to arise from basal cells between weeks 23 and 28 of gestation.

Education and examinations in FNAC techniques in breast have become an essential part of the skills of pathologists in today's practicing era.¹¹

INDICATIONS OF FNAC IN BREAST LESIONS

- 1. It is useful for the diagnosis as well as evacuation of simple cyst.
- 2. The investigation of any palpable lump, clinically benign or malignant.
- 3. The preoperative confirmation of clinically suspected cancer.
- 4. The investigation of suspected recurrence or metastasis in previously diagnosed cancer.
- 5. To obtain cells for special analysis and research e.g. hormone receptor studies, D.N.A analysis, IHC, cell kinetics and molecular studies.³

ADVANTAGES OF FNAC

1. Immediate diagnosis relieves patient's anxiety³.

- 2. Minimally invasive
- 3. Inexpensive/cost effective¹¹
- 4. The definite treatment can be planned in advance with the consent of the patient.
- 5. The need for frozen section diagnosis is reduced.
- 6. It renders unnecessary need for excision biopsy in advanced cases, elderly patients or in cases where treatment is non- surgical.³

LIMITATIONS OF FNAC

- 1. Quality of samples and smears highly define the results and accuracy.
- 2. Proper training and experience is essential to get adequate material for diagnosis
- 3. Small samples obtained with a fine needle may not be representative even when image-guided aspiration is performed in case of heterogeneous pathological processes.
- 4. Multiple biopsies help, but a limited number of passes are advised to minimize trauma.
- 5. Cytological smears may not represent some lesions as they are recognized on some specific microarchitectural pattern
- 6. Exact typing of various hyperplastic and low-grade neoplastic lesions is sometimes not possible.¹¹
- 7. Inability to distinguish DCIS from IDC &ADH from DCIS¹²
- 8. Precise cytological criteria are not defined in some rare conditions. Particularly in difficult areas of diagnosis, such as soft tissue tumors pediatric tumors, malignant lymphoma, etc., when patients are referred to higher centers.
- 9. Analysis of histological follow-up is recommended for a high level of diagnostic accuracy sufficient enough to form the basis for major therapeutic decisions.¹¹

All FNAC should be diagnosed in light of the clinical picture and other investigations to minimize false negatives.

CONTRAINDICATIONS OF FNAC

- 1. There are no contraindications of FNAC
- 2. Even anticoagulation therapy is not a contraindication but it should be noted.³

Complications of FNAC

- 1. Complications are uncommon
- 2. Hemorrhage, infraction can be seen.
- 3. Rarely hematomas, pneumothorax is seen.
- 4. Very rarely tumor implantation is seen.³
- 5. FNB does cause some disruption of tissue, even with good technique. A range of changes including hemorrhage, infarction and epithelial implantation resembling invasion have been described.¹³
- 6. In patients with breast prostheses, accidental puncture of a breast prosthesis (silicone) can be avoided by careful positioning of the lesion, ultrasound guidance, and using the non-aspiration technique.¹⁴
- The venous compression, dependence of the breast and inability to compress the site during stereotactic biopsy encourage bruising.³
- 8. Following FNAC, displaced epithelial fragments in tissue sections may potentially mimic stromal invasion giving a false diagnosis of invasive carcinoma in histological sections.¹²

DIAGNOSTIC ACCURACY

Due to the high sensitivity and specificity FNAC of the breast is a good diagnostic technique. The diagnostic accuracy is operator dependent to some extent. The sensitivity of the technique ranges from 68% to 99%.¹ The specificity of FNAC is as high as 99%.¹⁵⁻¹⁷.The false-negative rate of FNAC is about 3–5%, and as high as 30%.¹⁸

False negatives can be avoided if the FNAC is done by trained cytologists and multiple sampling is performed. Clinical history should also be taken into account and any clinically suspicious mass that is negative on cytology, should be repeated. False-positive rate in breast is near about 4%.^{16,19}.

Cytology may not provide a definitive specific diagnosis but it helps in categorizing and giving a differential diagnosis for disease and suggest the appropriate further investigations, saving time and resources. Consequently, it has become as indispensable as surgical histopathology.¹¹

ADEQUACY OF SMEAR

Zajdela et al²² in 1987 in his study told that material on smear was considered inadequate for diagnosis when the

smear was acellular or when it contained only adipocytes. Also, he performed aspiration cytology on 7877 breast masses from 1954 to 1980> Cases with insufficient cellular material were 249 out of 3579 cases i.e. 6.9% for histologically benign and 226 out of 4293 case i.e. 5.2% for histologically malignant cases. The average score being 6%.

Layfield et al²⁰ in 1997 proposed of adequacy criterion "Six or more cell clusters (cumulative total) or the presence more than 10 intact bipolar cells per 10 medium-power fields (\times 200)"

The National Cancer Institute (NCI) in 1997 sponsored conference in Bethesda on the uniform approach of breast did not recommend any specific number of cells for the adequacy of breast FNAC.²¹

Eckert R, Howell, LP et al²³ in 1999 concluded that quantitative parameters like overall cellularity (numbers of cell clusters), proportions of different-sized epithelial clusters (small, medium and large), and proportions of epithelial to fibro-fatty elements alone are insufficient measures for determining specimen adequacy in FNA of palpable breast lesions. Rather, adequacy remains based upon factors such as confidence of needle placement, cell preservations, correlation with clinical and mammographic findings.

NORMAL ANATOMY & HISTOLOGY

The breast or mammary gland is covered by skin and subcutaneous tissue and rests on the pectoralis muscle, from which it is separated by a fascia. The functional unit of the organ is the single gland, a complex branching structure that is arranged into lobes²⁴ and which is made up of two major components: the terminal duct–lobular unit (TDLU) and the large duct system. The TDLU is formed by the lobule and terminal ductule and represents the secretory portion of the gland. It connects with the subsegmental duct, which in turn leads to a segmental duct, and this to a collecting duct, which empties into the nipple. A fusiform dilation located beneath the nipple between the collecting and the segmental duct is known as the lactiferous sinus.²⁵

NORMAL CYTOLOGY

Ductular epithelial cells:

- Small cohesive groups.
- Monolayer sheets.²⁶

- Seen as epithelial fragments that represent cast of terminal ductules.
- Nucleus irregularly distributed within the aggregates, generally crowded or multilayered.³
- Size small, 8-10 micron²⁶
- Shape round to oval.
- Chromatin dark, granular.
- Nucleoli not visible or small.
- Minor variation in size or shape of nucleus may be seen.
- Cytoplasm- Visible but without distinct cell borders, Amount- scanty, Color pale, may show blue granulation MGG.³

Acinar cells

Generally seen during lactation.

Poorly cohesive, mainly dispersed

Nucleus - round to vesicular, central, larger than ductular cells.

Nucleoli – central, small distinct.

Cytoplasm – fragile, vacuolated, finely granular. Amount- Abundant³

Myoepithelial cell

The breast ducts and acini are lined by two layers of cells. A luminal layer of epithelial cells and a basal layer of

flattened ME cells. ME cells are scattered between the epithelial fragments.

- Size small
- Shape bipolar.
- Nucleus dense, homogeneous darker staining.
- Nucleoli not seen.
- Cytoplasm scanty to absent.³

Single bare nuclei

Scattered in the background. Also known as stroma cell nuclei or stripped nuclei.²⁶

• Size – same or smaller than those of the epithelial cells.

- Shape- bipolar shape, although most of the nuclei are truly naked, occasionally pale blue cytoplasm is seen on each pole.²³
- Nucleus very smooth nuclear outline.
- Chromatin dense and homogeneous.
- Nucleoli not seen³.

Benign Pairs

Naked myoepithelial nuclei or 'bare bipolar nuclei' in the background, may occur as 'benign pairs' when the oval nuclei moderately touch each other on one extremity; also known as dyads.

- Size Similar to ME cells/ bipolar nuclei
- Shape- Bipolar- ovoid
- Nuclei -oval
- Chromatin fine
- Nucleoli absent²⁷

| Table 1 : Cytological findings of benign/malignant Breast lesions | | | |
|---|---|--------------------------------------|--|
| Features | Benign Pattern | Malignant Pattern | |
| Cellularity | Low | Usually high | |
| Cohesion | More cohesive | Less cohesive | |
| Pattern of cells | Flat sheets | Overlapping, often 3D, irregular. | |
| Cell Population | Mixture of cells, epithelial, myoepithelial cells | Uniform cell population | |
| Background | Clean | Necrosis and macrophages. | |
| Nucleus | Small round | Variable, often larger, pleomorphic | |
| Nuclear membrane | Smooth | Irregular | |
| Chromatin | Fine/Smooth | Irregular/Clumped | |
| Nucleoli | Inconspicuous | Mostly conspicuous | |
| Myoepithelial cell | Seen frequently | Not seen | |
| Bare bipolar nuclei | Present | Absent | |

Smears characteristics of benign versus malignant breast lesions.²⁶

The nearest absolute criteria of benignancy is a biphasic pattern with stromal bipolar cells. Benign conditions are exceptions with few or no stromal cells. Sometimes aspirates will be poorly cellular. Difficulty arises in scanty aspirates. Sometimes aspirates of carcinomatous lesions contain a population of small naked nuclei, some of which may be ovoid and mistaken for bipolar cells. Careful examinations of the nature of chromatin and nucleoli avoid the pitfall. Some malignant aspirates will be contaminated with hyperplastic but benign tissue resulting in a population of bipolar cells that distract attention from the population of malignant cells.²⁶

Nor Ashidi et al²⁸ evaluated cellularity, background information, cohesiveness, significant stromal component, clump thickness, nuclear membrane, bare nuclei, normal nuclei, mitosis, nucleus stain, uniformity of cell, fragility and number of cells in the cluster in 1300 reported breast pre-cancerous cases.

They developed a diagnosis system which produced excellent diagnosis performance with 100% accuracy, 100% sensitivity and 100% specificity.

Ohtani H et al²⁹ in 1980 told that ultrastructurally myoepithelial cells consist of bundles of microfilaments 50-70 A in diameter and associated with dense bodies being a common feature; Dense bundles of tonofilments, 80-100 A in diameter; Adjacent myoepithelial or carcinoma cells are connected by typical desmosomes.

Studies were done on the presence or absence of myoepithelial cells in different breast lesions.

In 1982 Barry A et al³⁰ told that for the detection of myoepithelial and epithelial cells by an

immunocytochemical method for fixed and paraffin-embedded human breast biopsies with the use of antibodies to myosin and keratin, respectively, and of basement membranes using antibodies to laminin and type IV collagen is reported. With the help of these markers, myoepithelial cells can be clearly distinguished in the normal breast and in benign breast diseases sclerosing adenosis, epitheliosis, and fibroadenoma. The major cellular component in sclerosing adenosis is formed by myoepithelial cells. They came to the conclusion that mature myoepithelial cells from a very minor component of the majority of infiltrating ductal carcinoma in contrast to benign breast diseases.

RB Nagle et al³¹ in 1986 characterized breast carcinoma by two monoclonal antibodies distinguishing myoepithelial from luminal epithelial cells. KA 1 and KA 4, two monoclonal antibodies were raised against the human epidermis were biochemically and immunologically characterized to show reactivity with specific cytokeratin polypeptides. These antibodies could distinguish between myoepithelial and luminal epithelial cells. They found that cytokeratin 5 and KA 4 antibody cytokeratin 19 were recognized by KA 1 antibody. They also found out that KA 4 antibody reacted with the epithelial cells in normal mammary tissue. In contrast, only myoepithelial and basal epithelial cells of acini, duct, and sinus were decorated by KA 1 antibody. However, Luminal cells were stained by KA 1 in ductules. 73 invasive Lobular and ductal carcinoma were studied and it was concluded that all of them reacted with KA 4 antibody but only five of these were positive in the same tumor cells with KA in-situ carcinomas, KA 4 stained the tumor cells in a homogenous pattern. KA 1 antibody reacted only with the surrounding myoepithelium. In epithelial hyperplasia, the proliferating cells were decorated by KA 1 and KA 4 antibody enders.

Thus it can again be concluded from this study that myoepithelial cells which are stained with KA 1 are more commonly found in benign conditions than in malignant ones.

Tsuchiya et al³² in 1987 reported that most naked nuclei are derivative of stromal cells.

Gottileb C et al³³ in 1990 studied myoepithelial cells in the differential diagnosis of benign and malignant breast lesions, immunohistochemically. They said that the differentiation between non-invasive carcinomas, sclerosing adenosis, radial scars, occurring in sclerosing adenosis, and invasive carcinoma can be difficult. For diagnosis of complex benign breast proliferation as well as intraepithelial neoplasia in sclerosing adenosis, identification of myoepithelial cell layer is helpful. They concluded that muscle actin was uniformly reliable in staining myoepithelial cells, as well as other actin-containing cells such as myofibroblasts and vascular smooth muscle. Being poorly sensitive and less specific than muscle actin, HMW keratin was less reliable, for labeling of the myoepithelial cells. Myoepithelial cells were easily identified at the periphery of ductules in all complex benign

breast lesions.

The presence of myoepithelial cells distinguished intraepithelial neoplasia involving scalloping adenosis from invasive carcinomas. Well-differentiated invasive carcinoma lacked a myoepithelial cell layer.

Tavassoli, Fattaneh A et al³⁴ in 1991 studied myoepithelial lesions of the breast:

31 breast lesions were studied for their clinical and pathological features which are composed of a prominent population of myoepithelial cells either along with epithelial cells or in pure form. The lesions were divided into three categories: Myoepitheliosis, Adenomyoepithelioma, and malignant mesothelioma (myoepithelial carcinoma) where purely ME cells are found in the latter lesion. Three multifocal, microscopic lesions located in the peripheral duct system were designated as Myoepitheliosis. Twenty-seven solitary, palpable grossly, predominantly centrally located lesions qualified as Adenomyoepithelioma. These were subdivided further into spindle cell, tubular and lobulated variants. Two lesions in the latter group had a carcinoma arising within them. Only one case, which was characterized by a solitary mass composed of an Infiltrating spindle cell proliferation, qualified as malignant mesothelioma (myoepithelial carcinoma).

McCluggage WG et al³⁵ in 1997 studied the FNAC features in two cases each of mammary adenoid cystic carcinoma and Adenomyoepithelioma. In both cases of adenoid cystic carcinoma, aspirants consisted of clusters that were tightly cohesive and cells arranged around spheres and interconnecting cylinders of cellular material. Both the aspirates of Adenomyoepithelioma were composed of large tightly cohesive clusters of cells with small amounts of stromal material. All four aspirates consisted of dual population of epithelial and myoepithelial cells and many bare nuclei were present. Histology showed the characteristic features of adenoid cystic carcinoma and Adenomyoepithelioma. Confirmation for the presence of large numbers of myoepithelial cells was done by IHC staining of histology sections for S-100 protein and alpha-smooth muscle actin within all four lesions, providing indirect evidence that bare nuclei in breast aspirates represent myoepithelial cells and many bare nuclei within a

breast aspirate which is generally indicative of a benign lesion. This is in contrast, as adenoid cystic carcinoma is a malignant tumor, and Adenomyoepithelioma, while generally exhibiting benign behavior, is capable of local recurrence and distant metastasis.

Moriki T et al³⁶ in 1999 reported that A fundamental feature of benign aspirate is the presence of a dual population of myoepithelial cells (naked, bipolar nuclei) and ductal epithelial cells which are variable within limits but cohesive and orderly.

Barbareschi, Mattia et al³⁷ in 2001 used p63, a p53 homolog which is a selective nuclear marker of myoepithelial cells of the human breast. They reported that p63 is a member of the p53 gene family, and its germline mutations are associated with severe mammary developmental defects.

Immunohistochemically 384 samples were investigated by Barbareschi et al of normal and diseased human breast, using four antibodies recognizing all p63 isoforms.

Furthermore, snap-frozen tissue samples from 3 fibroadenomas and 10 invasive ductal carcinomas with their paired non-neoplastic tissues and 3 corresponding lymph node metastases were evaluated for the expression of p63 mRNA by RT-PCR. They found that in all benign lesions, p63-immunoreactive cells formed a continuous basal rim along the epithelial structures. Stromal cells, and myofibroblasts, were consistently unreactive.

A peripheral rim of p63-immunoreactive cells was discontinuously present surrounding lobular and ductal carcinoma in situ, when compared to the normal structures.

Invasive breast carcinomas were consistently devoid of nuclear p63 staining, with the exception of the two adenoid-cystic carcinomas, of the two ductal carcinomas with squamous metaplasia, and of 11 (4.6%) ductal carcinomas not otherwise specified, showing p63 immunoreactive in a minor fraction (5-15%) of the neoplastic cells.

Thus it was concluded that in comparison with other myoepithelial markers, p63 was the most specific, sensitive and reliable marker being restricted exclusively to myoepithelial cell in both histological cytological preparations whereas antibodies to smooth muscle actin and, to a lesser extent, calponin also decorated stromal myofibroblasts. Thus they further conclude from this study that the number of myoepithelial cells are lesser in malignant conditions even when confirmed with nuclear markers. However, a study done by Reis-Filho JS et al³⁸ in 2002 of P 63 immunosuppression in cells with naked nuclei concluded that the majority was of myoepithelial origin.

Bocker W et al³⁹ in 2002 Origin of myoepithelial cell – A committed stem cell in the terminal duct gives rise to luminal and myoepithelial cells.

Bofin AM et al⁴⁰ in 2004 studied 133 FNAC specimens from breast tumors and found that nuclear morphology, sign of invasion, myoepithelial cells and degree of cellular dissection are the most potent factors discriminating between benign epithelial proliferation, atypical intraductal hyperplasia, ductal carcinoma in-situ, and invasive carcinoma.

Bofin AM et al said that myoepithelial cells which are seen in the ductal fragments, appear as smaller, darker, and oval-shaped nuclei at the periphery of intact ductal structures, as opposed to naked nuclei. Such cells were present in non-proliferative/proliferative breast disease (87%), atypical intraductal hyperplasia, ducal carcinoma in situ (53%), and infiltrating ductal carcinoma (26%).

They found naked bipolar only in 5 of the 30 cases of DCIS and observed myoepithelial cells in fragments of ductal cells in 15 cases. In invasive carcinoma, either type of cells were rarely present.

Pattari SK et al² in 2008 conducted a study of 71 cases of FNAC of palpable breast lesion, which were histologically proven. There were 30 invasive carcinomas, 25 cases of benign lesions, 11 cases of proliferative breast lesions and 5 cases of carcinoma in situ. Quantitative estimation and analysis of myoepithelial cell were correlated with the final diagnosis.

The mean number of myoepithelial cells per 1000 ductal cells on cytology smears was 5.1 ± 5.5 in malignant, 30.8 \pm 25 in carcinoma in situ, 28.3 \pm 20.2 in proliferative breast disease and 38.4 \pm 38.8 in benign breast lesions (Mean \pm Standard Deviation)

In SMA stained histopathology sections, ME cells in benign were 741.12 \pm 248, in proliferative breast disease were 238 \pm 172, in carcinoma in situ were 121.6 \pm 115 and in malignant cases 15.6 \pm 25.1.

Thus he concluded that the number of ME cells in FNAC smear was significantly different between benign and malignant lesions as well as between proliferative breast disease and malignant lesions, but the difference was not significant between benign and proliferative breast disease on cytology smears.

But in histopathology sections stained for smooth muscle actin, a significant difference in the number of ME cells was found between benign and malignant conditions (p=0.000), benign group versus proliferative breast disease group was also found.(p=0.000) as well as between Proliferative breast disease and Invasive malignant lesion (p=0.000).

Agarwal P et al⁴¹ in 2017 studied 50 cases in her study and found out that ME cells were maximum in cases of benign breast disease with non-specific descriptive (359.1) followed by fibroadenoma (161.1) and granulomatous mastitis (92). No. of ME cells were very less in ductal carcinoma with a mean of 5.8, and there was statistically significant difference between the mean of myoepithelial cells/1000 ductal cells in benign and malignant lesions.

Reported Cytohistological Correlation.

Jayaram et al⁴² in 1996 performed FNAC on breast lumps and reported that out of 93 cytologically benign cases, 3 (3.22%) were malignant and out of 61 malignant cases, 1 case (1.66%) was benign on histology.

Kollur SM et al⁴³ in 2006 did a retrospective analysis of 110 cases of FNA smears, diagnosed as fibroadenoma of which surgical pathology follow-up was done in 33. The cytohistological correlation was obtained in 26 of 33 (79%) cases.

O Obaseki DE et al⁴⁴ in 2010 performed 103 FNA of breast masses during the study period. Following biopsies were done on 43 of these cases giving a biopsy rate of 41.8%. The absolute and complete sensitivities of this study were 84.6% and 97.4% respectively. The full specificity for biopsy cases was 75%. The PPV for malignancies came out to be 100% with a false positive rate of 0%; however, 2.6 was the false-negative rate with a suspicious rate of 9.7%. The inadequacy rate was 19.4%.

Common pitfalls in the interpretation of cytology of the breast.

Sneige, N.⁴⁵ in 1993 in his study found out that some cases like adenosis, duct hyperplasia, nipple adenoma, and fibroadenoma-shared some of the features seen in malignant tumors, such as hypercellularity, cell atypia, and loss of cell cohesion.

The conditions associated with false-positive diagnosis include:

Papillary lesions -Definite cytological diagnosis left to histology. Distinction between intraductal papilloma,

Papillary in-situ and well-differentiated invasive papillary carcinoma cannot be made on cytology.

Fibroadenoma with atypical features – This is the lesion most commonly mistaken for cancer. However, the presence of bare bipolar nuclei should prevent a diagnosis of Malignancy.

Mass or thickness associated with lactation – A clinical history is most important to prevent a false positive cytological diagnosis. During pregnancy, lactation, or post lactation, most of the cells are acinar and dispersed with prominent nucleoli. However, the presence of abundant cytoplasm, vacuolation and a lipo-proteinaceous background should prevent misdiagnosis, especially when used in conjunction with the triple test.

Radical scar with hyperplasia – Differentiation from a well-differentiated carcinoma can be difficult. Bare bipolar nuclei are usually a feature. It is important that a definite diagnosis of malignancy is not made if bare bipolar nuclei are present with the atypical cells.⁴⁶⁻⁴⁸

Foxcroft⁴⁹ in 2007 in his study found out that As phyllodes tumors mimic fibroadenomas, there diagnoses often becomes difficult and they only become evident when enlarged in size over a period of time significantly.

Classification of breast lesions⁹

Benign Non-Neoplastic

- 1. Mastitis
- 2. Granulomatous mastitis
- 3. Galactocele
- 4. Gynecomastia
- 5. Epithelial hyperplasia
 - Atypical ductal hyperplasia
 - Benign proliferative breast disease
 - Benign non proliferative breast disease
 - Benign proliferative breast lesion without atypia
 - Lactating adenoma

Benign Neoplastic

1. Fibroadenoma

- 2. Benign Phyllodes tumor
- 3. Papillary neoplasm

Malignant

- 1. Infiltrating ductal carcinoma (IDC)
- 2. Ductal carcinoma in situ (DCIS)
- 3. Papillary carcinoma

The various lesions in the breast are discussed as follows:

Mastitis³

- It shows a benign bimodal population.
- Regenerative epithelial atypia.
- Chronic/acute inflammatory cells.
- Population of epithelioid cells, plasma cells, multinucleated giant cells, histiocytes are associated in case of granulomatous pattern.
- Microorganisms seen in case of infectious mastitis.

Granulomatous mastitis²⁶

- Ductal cells- reactive
- Nucleus- enlarged
- Nucleoli- distinct.
- Pattern of epithelioid cells- sheets/clusters
- Nuclei- elongated
- Cytoplasm- abundant
- Giant cells- multinucleated, Langhans type
- Other cells- inflammatory cells like lymphocytes, plasma cells, neutrophilic granulocytes

Galactocele³

Occasional dispersed cells in the background of granular and proteinaceous material are seen.

Cyst containing foamy histiocytes and inflammatory cell and lipid micelles are seen.³

According to Gray W et al²⁶ the aspirate is composed of milk with abundant granular secretory material along with foamy macrophages and calcified debris in "old" lesions.

Gynecomastia of male breast³

- Cellularity- variable, scant to markedly cellular
- Pattern of epithelial fragments- flat/ monolayered sheets, can be finger-like projections (like in fibroadenoma)
- Bare bipolar nuclei- present
- Nucleus- show atypia and moderate variation.
- Adipose tissue may be present.

Cibas et al⁵⁰ reported that gynecomastia resembles fibroadenoma and have a group of ductal cells having a small oval nucleus with scant cytoplasm.

Atypical Ductal Hyperplasia²⁶

- Cellularity- High with crowding and overlapping 3D epithelial aggregates.
- Cohesion Decreased.
- Nucleus- show anisonucleosis
- Nucleoli prominent

Benign ductal proliferative lesion without atypia⁵⁰

- Pattern sheets or tight clusters without overlap of cells.
- Cellular spacing regular
- Chromatin finely granular.
- Nucleoli- inconspicuous/small

Fibroadenoma³

- Cellularity high.
- Pattern large branching sheets.
- Stroma fibromyxoid.

- Cohesion strong.
- Nucleus overcrowding, overlapping.
- Size may be mildly enlarged.
- Chromatin bland, granular
- Nucleoli 1 or 2 indistinct.
- Myoepithelial cell frequently seen within aggregates
- Bare bipolar nuclei- more numerous than usual glandular breast tissue except for fibrotic and sclerosed fibroadenomas.

Importance of ME cell in fibroadenoma -Rogers and Lee in 1992 reported a series of 16 cases where low-grade invasive carcinomas have a loose fibromyxoid stroma and mimicked fibroadenoma. The presence or absence of single bipolar nuclei, typical of non-neoplastic breast tissue is of great importance in this context.⁵¹ Occasional fibroadenoma show decreased cohesion, nuclear enlargement with anisonucleosis and nuclear

enlargement and prominent nucleoli which can be the common cause of false-positive diagnosis. The presence of bipolar nuclei becomes important in these cases.²⁶

Phyllodes tumor

- Cellularity- high.
- Biphasic population of epithelial and stromal cells.
- Stromal cells hypercellular, spindle-shaped cells
- Atypia of stromal cells- malignant phyllodes.
- Epithelial hyperplasia
- Bare bipolar nuclei- Numerous¹²

The clinical features along with cytological characteristics like cellularity of the stromal fragments and possible atypia of the stromal help in differentiating it from cellular fibroadenoma as both the conditions have very cellular smears which make the differentiation impossible.²⁶

Shabb NS⁵² in 1997 in his study found that bare bipolar nuclei are constantly present. The diagnosis of Phyllodes tumor was preferred over fibroadenoma when many Phyllode fragments were present.

Papillary Neoplasm⁵⁰

- Cellularity- moderate to marked
- Pattern- papillary clusters, cribriform or tubular and also singly scattered
- Cells- uniform tall, columnar cells
- Nuclei- elongated, uniform
- Other cells hemosiderin-laden macrophages.
- Myoepithelial cells- absent/few
- Bipolar cells absent.

Infiltrating ductal carcinoma³

- Cellularity: Moderate to high
- Architecture: irregular clusters and single cells, crowding and overlapping noted
- Cohesion: poor.
- Nuclear atypia: Moderate to severe
- Nucleus: Large and pleomorphic.
- Pleomorphism: moderate to severe.
- Nuclear membrane: irregular.
- Nuclear chromatin: irregular distribution
- Nucleoli: prominent

Ductal carcinoma in situ (DCIS)

To distinguish between benign from malignant cells, one should not rely upon a single morphological feature. A complete cytological picture with "pattern of smear", nuclear and cytoplasmic details along with clinical and radiological findings leads to correct diagnosis²⁶

Papillary carcinoma

- Cellularity- High
- Pattern monotonous and appear clonal. Large papillary cell clusters forming arborizing arrays bearing

overlapping, palisaded cells on fibrovascular core.

- Nucleus hyperchromatic, anisonucleosis
- Chromatin- coarse
- Nucleoli –prominent.
- Bipolar and myoepithelial cell absent.²⁶

Materials and methods

SOURCE OF DATA

The study was carried out at the department of Pathology, BLDE (Deemed to be University) Shri B.M Patil Medical College, Hospital and research center, Vijayapura from 1st December 2018 to 31st May 2020.

METHODS OF COLLECTION OF DATA.

All patients with breast lumps referred to the cytology section of the department of the Pathology Shri B.M. Patil Medical College, Hospital and Research Centre, BLDE (Deemed to be University) Vijayapura, for aspiration cytology, were studied.

Quantification of myoepithelial cells was done unbiased with the final cytological diagnosis.

The cytohistological correlation was done whenever histopathology of the corresponding cases was available. A total of 124 cases were studied. The breast lumps were palpated and the overlying skin was thoroughly cleaned with an antiseptic solution.

A 22 or 23 gauge needle was used with a 10 ml syringe for aspiration of material. Smears from aspirates were stained with May - Grunwald –Giemsa, Papanicolaou's stain and hematoxylin and eosin and were mounted with D.P.X. for microscopic evaluation.

Quantitative estimation of myoepithelial cells per 1000 ductal cells with at least 20hpf (x40) were scanned and areas with least overlapping of cells were selected. Number of myoepithelial cells was correlated with the cytological diagnosis.

Myoepithelial cells were counted as the cell with the same or smaller size than that of epithelial cells with bipolar shape, dense, homogeneous chromatin, smooth nuclear outline without any nucleoli, with definable cytoplasm, distributed within the epithelial clusters or scattered singly in the background.

SAMPLE SIZE

With 95% confidence level and margin of error of $\pm 10\%$, a sample size of 65 subjects was allowed for the study A Quantitative study of myoepithelial cells in fine needle aspirates from breast lumps with finite population correction.²

By using the formula:

 $n = z^2 p(1-p)$ d^2

where

Z= z statistic at 5% level of significance

d is the margin of error

p is the anticipated prevalence rate

Statistical analysis

All characteristics were summarized descriptively. For continuous variables, the summary statistics of N, mean, standard deviation (SD) were used. For categorical data, the number and percentage was used in the data summaries and data were analyzed by Chi-square test was used for the association, comparison of means using t-test, ANOVA and diagrammatic presentation.

The formula for the chi-square statistic used in the chi-square test is:

$$\chi_c^2 = \sum \frac{(O_i - E_i)^2}{E_i}$$

The difference of the means of analysis variables between two independent groups was tested by unpaired t-test. The t statistic to test whether the means are different can be calculated as follows:

$$t = \frac{(\overline{x_1} - \overline{x_2}) - (\mu_1 - \mu_2)}{\sqrt{\frac{s_1^2}{n_1} + \frac{s_2^2}{n_2}}}$$

where
$$\overline{x_1} = \text{mean of sample 1}$$

 $\overline{x_2} = \text{mean of sample 2}$
 $n_1 = \text{number of subjects in sample 1}$
 $n_2 = \text{number of subjects in sample 2}$
 $s_1^2 = \text{variance of sample 1} = \frac{\sum (x_1 - \overline{x_1})^2}{n_1}$
 $s_2^2 = \text{variance of sample 2} = \frac{\sum (x_2 - \overline{x_2})^2}{n_2}$

ROC analysis was done and Sensitivity- specificity was calculated to check relative efficiency.

Type of study

Hospital-based, cross-sectional study.

INCLUSION CRITERIA:

All the patients with breast lump presented to the cytology section of the Department of Pathology in BLDE (Deemed to be University) Shri B.M. Patil Medical College, Hospital and Research center, Vijayapura.

EXCLUSION CRITERIA:

Nil

Results

| Table 2: Distribution of Cases according to Age | | | | | |
|---|-----|------|--|--|--|
| Age(Years) | Ν | % | | | |
| ≤20 | 18 | 14.5 | | | |
| 21-30 | 46 | 37.1 | | | |
| 31-40 | 26 | 21 | | | |
| 41-50 | 17 | 13.7 | | | |
| >50 | 17 | 13.7 | | | |
| Total | 124 | 100 | | | |

1. Distribution of Cases according to Age

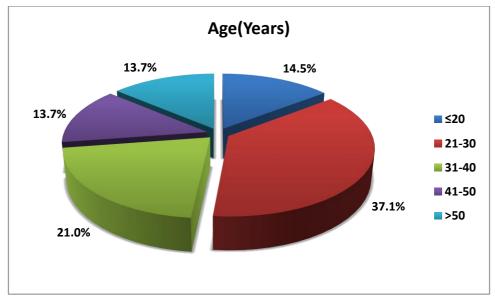

Chart 1: Distribution of Cases according to Age

124 cases were included in the present study. The cases were between 04-84 years of age. The youngest patient was 04 years old and the oldest patient was 84 years old. Maximum number of cases were in 21-30 years age group (37.1%). The details of which are mentioned in the Table 2 & Chart 1.

2. Distribution of Benign Cases according to Age

| Table 3: Distribution of Benign Cases according to Age | | | | | |
|--|-----|-------|--|--|--|
| Age(Years) | N | % | | | |
| ≤20 | 17 | 17.0 | | | |
| 21-30 | 46 | 46.0 | | | |
| 31-40 | 22 | 22.0 | | | |
| 41-50 | 10 | 10.0 | | | |
| >50 | 5 | 5.0 | | | |
| Total | 100 | 100.0 | | | |

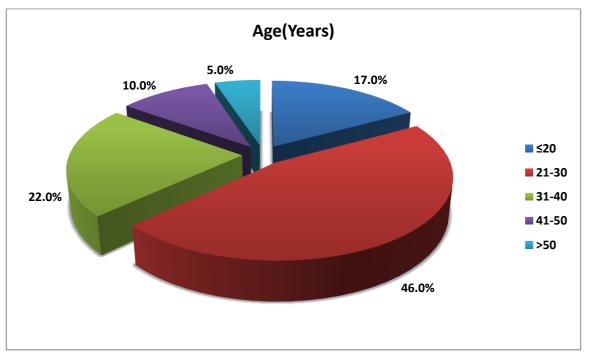

Chart 2: Distribution of Benign Cases according to Age

The age of all benign cases ranged from 12 to 80 years with majority of cases in between 21-30 years (46%) The details of which are mentioned in the Table 3 & Chart 2.

3. Distribution of Malignant Cases according to Age

| Table 4: Distribution of Malignant Cases according to Age | | | | | |
|---|----|-------|--|--|--|
| Age(Years) | N | % | | | |
| ≤20 | 1 | 4.2 | | | |
| 21-30 | 0 | 0.0 | | | |
| 31-40 | 4 | 16.7 | | | |
| 41-50 | 7 | 29.2 | | | |
| >50 | 12 | 50.0 | | | |
| Total | 24 | 100.0 | | | |

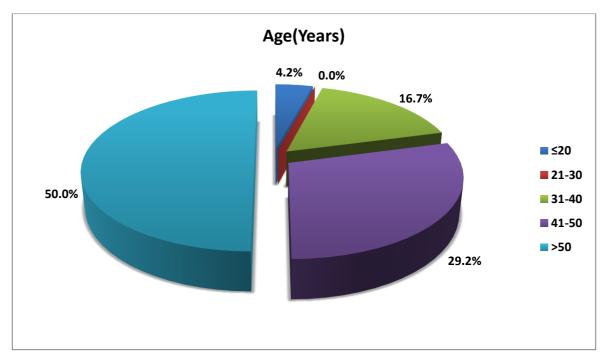

Chart 3: Distribution of Malignant Cases according to Age

The age of all malignant cases ranged from 04 to 84 years with majority of cases >50 years (50%) The details of which are mentioned in the Table 4 & Chart 3.

4. Distribution of cases according to Sex

| Table 5: Distribution of cases according to Sex | | | | |
|---|-----|-----|--|--|
| Sex | Ν | % | | |
| Male | 10 | 8 | | |
| Female | 114 | 92 | | |
| Total | 124 | 100 | | |

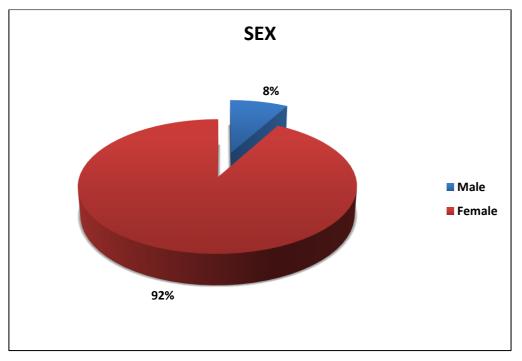

Chart 4: Distribution of cases according to Sex

Out of 124 cases, 114 patients (92%) were females and 10 patients (8%) were males. Table 5 & chart 4

5. Distribution of cases according to Laterality

| Table 6: Distribution of cases according to Laterality | | | | | | | |
|--|-----|------|--|--|--|--|--|
| Laterality N % | | | | | | | |
| Left | 59 | 47.6 | | | | | |
| Right | 62 | 50 | | | | | |
| BL | 3 | 2.4 | | | | | |
| Total | 124 | 100 | | | | | |

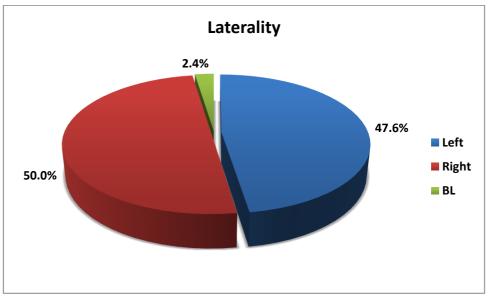

Chart 5: Distribution of cases according to Laterality

Right breast was involved more than the left breast having 62 cases (50%) and 59 cases (47.6%) respectively. Bilateral involvement of breast was noted in 3 cases (2.4%). The details of which are mentioned in the Table 6 & Chart 5.

6. Distribution of cases according to Quadrant

| Table 7: Distribution of cases according to Quadrant | | | | | | | | | | |
|--|----|--------|-----|--------|---|--------|-------------|--------|---------|--|
| | | | Sic | le | | | | | | |
| Quadrant | L | eft | Ri | ght | | BL | - - - | Fotal | p value | |
| | Ν | % | Ν | % | Ν | % | Ν | % | - | |
| All quadrants | 3 | 5.1% | 4 | 6.5% | 0 | 0.0% | 7 | 5.6% | | |
| Central | 4 | 6.8% | 10 | 16.1% | 3 | 100.0% | 17 | 13.7% | | |
| Inferolateral | 8 | 13.6% | 13 | 21.0% | 0 | 0.0% | 21 | 16.9% | - | |
| Inferomedial | 5 | 8.5% | 0 | 0.0% | 0 | 0.0% | 5 | 4.0% | 0.002* | |
| Superior | 2 | 3.4% | 1 | 1.6% | 0 | 0.0% | 3 | 2.4% | 0.002 | |
| Superolateral | 24 | 40.7% | 27 | 43.5% | 0 | 0.0% | 51 | 41.1% | - | |
| Superomedial | 13 | 22.0% | 7 | 11.3% | 0 | 0.0% | 20 | 16.1% | | |
| Total | 59 | 100.0% | 62 | 100.0% | 3 | 100.0% | 124 | 100.0% | | |

Note: * significant at 5% level of significance (p<0.05)

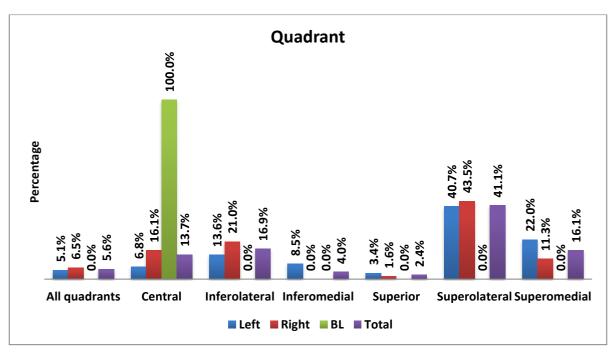

Chart 6: Distribution of cases according to Quadrant

Out of 59 cases of left breast lumps, majority were in superolateral quadrant (24 cases, 40.7%) followed by

superomedial (13 cases, 22.0%), Followed inferolateral (8 cases, 13.6%) and inferomedial (5 cases each, 8.5%). Out of 62 cases of right breast, the majority (27 cases, 43.5) were in superolateral quadrant, followed by inferolateral (13 cases, 21.0%), followed by central (10 cases, 16.1%), followed by superomedial quadrant (7 cases, 11.3%). Overall most common quadrant involved was superolateral (51 cases, 41.1%).

Out of 124 cases, 59 cases (47.58%) were in left breast, 62 cases (50%) were in right breast and 2.4% were central. Details of which are mentioned in Table 7 and Chart 6.

7. <u>Distribution of cases according to Single/Multiple breast lumps</u>

| Table 8: Distribution of cases according to Single/Multiple breast lumps | | | | | | |
|--|-----|------|--|--|--|--|
| Single/MultipleN% | | | | | | |
| Multiple | 6 | 4.8 | | | | |
| Single | 118 | 95.2 | | | | |
| Total | 124 | 100 | | | | |

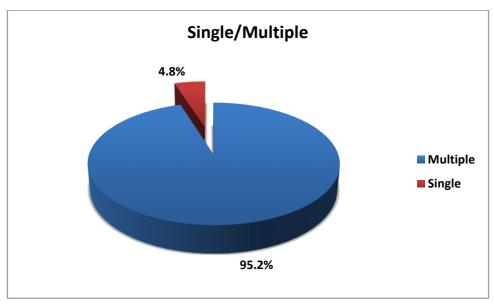

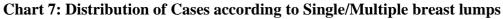

Out of 124 cases, 118 cases (95.2%) had single lump in the breast and 6 cases (4.8%) has multiple (2) lumps in the affected breast. Table 8 & chart 7.

8. Distribution of cases according to Benign/Malignant

| Table 9: Distribution of cases according to Benign/Malignant | | | | | | |
|--|-----|-------|--|--|--|--|
| Benign/Malignant N % | | | | | | |
| Benign | 100 | 80.6 | | | | |
| Malignant | 24 | 19.4 | | | | |
| Total | 124 | 100.0 | | | | |

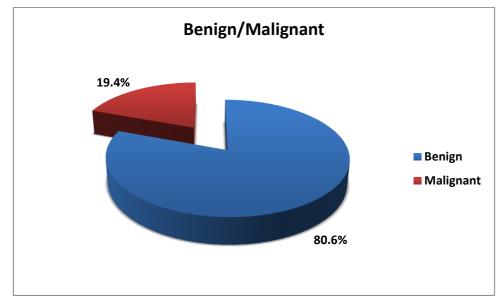

Chart 8: Distribution of cases according to Benign/Malignant

Out of 124 cases, 100 cases (80.6%) were benign and 24 cases (19.4%) were malignant. Table 9 & chart 8

9. Distribution of cases and ME cells according to Cytological Diagnosis

| J | Cable 10: Distribution of cases and N | AE cells acc | cording to C | ytological D | agnosis | |
|--------------------|---------------------------------------|--------------|--------------|--------------|----------|--------|
| | | | |] | ME cells | |
| | | | | | | P |
| Diagnosis cytology | 7 | Ν | % | Mean | SD | value |
| | Acute mastitis | 2 | 1.6 | 215.0 | 21.2 | |
| | Acute Suppurative Inflammation | 5 | 4 | 201.4 | 53.5 | - |
| | Benign cystic lesion of breast | 2 | 1.6 | 0.0 | 0.0 | - |
| | Epidermal cyst | 1 | 0.8 | 0.0 | 0.0 | - |
| Danian Man | Galactocele | 2 | 1.6 | 0.0 | 0.0 | - |
| Benign Non | Granulomatous mastitis | 3 | 2.4 | 325.0 | 25.0 | - |
| Neoplastic | Gynecomastia | 6 | 4.8 | 121.7 | 160.1 | - |
| | Epithelial Hyperplasia | 25 | 20.5 | 291.1 | 142.7 | - |
| | Simple cyst with suppurative | | | | | - |
| | inflammation | 1 | 0.8 | 0.0 | 0.0 | |
| | Total | 47 | 37.9 | 156.8 | 141.9 | - |
| | Benign phyllodes tumor | 1 | 0.8 | 9.0 | 0.0 | < 0.00 |
| Danian Maanlaatia | Fibroadenoma | 50 | 40.3 | 369.6 | 76.1 | 1* |
| Benign Neoplastic | Papillary Neoplasm | 2 | 1.6 | 25.0 | 7.1 | - |
| | Total | 53 | 42.7 | 352.1 | 45.2 | - |
| | Ca with prominent mucinous | | | | | _ |
| | features/ Ductal ca with mucinous | | | | | |
| | change | 1 | 0.8 | 0.0 | 0.0 | |
| | Ductal carcinoma | 5 | 4 | 4.0 | 5.7 | |
| Malignant | High grade invasive carcinoma | 1 | 0.8 | 0.0 | 0.0 | - |
| | Infiltrating Ductal Carcinoma | 3 | 2.4 | 0.0 | 0.0 | 1 |
| | Invasive carcinoma NST | 12 | 9.6 | 4.3 | 7.1 | 1 |
| | Papillary carcinoma | 2 | 1.6 | 2.0 | 2.8 | 1 |
| | Total | 24 | 19.4 | 3.1 | 5.7 | 1 |
| | Total cases | 124 | 100 | | | |

Note: * significant at 5% level of significance (p<0.05)

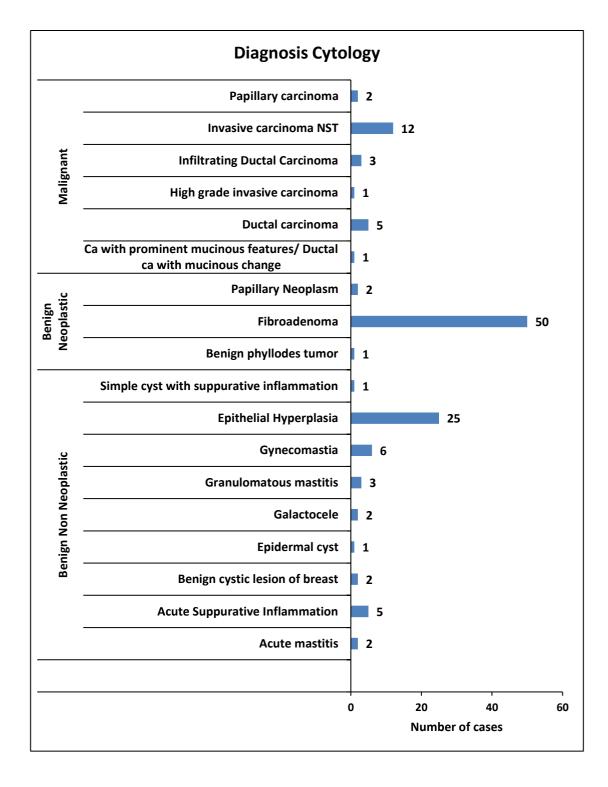

Chart 9: Distribution of cases according to Cytology Diagnosis

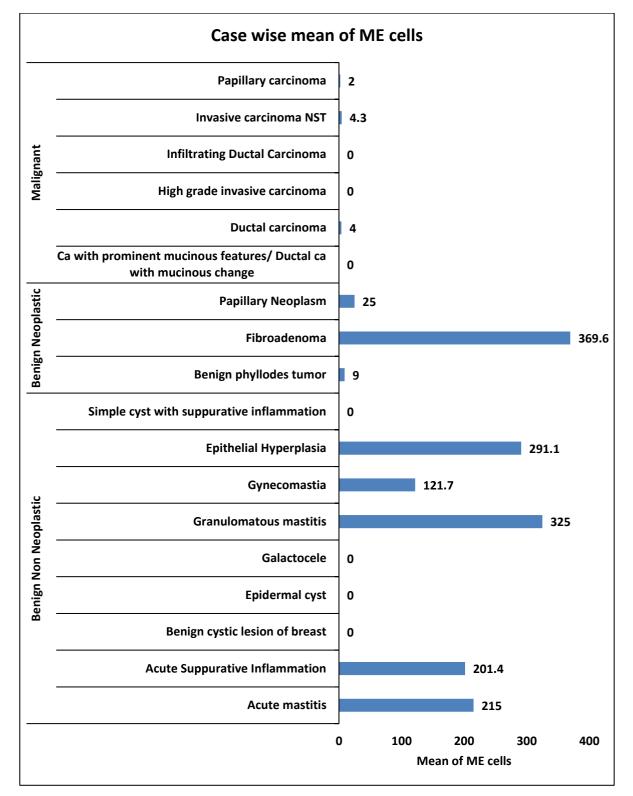

Chart 10: Case wise distribution of No. of ME Cells/1000 ductal cells

Out of 124 cases, maximum cases (100) were benign, among these benign cases, 47 cases benign non-neoplastic and 53 were of benign neoplastic lesions. There were 25 cases of epithelial hyperplasia(20.5%), 50 cases (40.3%) of fibroadenoma and out of 24 malignant cases, 12 cases (9.6%) were of Invasive carcinoma NST. The details of which are mentioned in the Table 10 & Chart 9.

Myoepithelial cells were counted as cells with same or smaller size than that of epithelial cells with bipolar shape, dense, homogeneous chromatin, and smooth nuclear outline without any nucleoli, with definable cytoplasm, distributed within the epithelial clusters or scattered singly in the background.

Among benign non-neoplastic lesions, granulomatous mastitis had the maximum number of ME cells i.e. 325 ± 25 , followed by epithelial hyperplasia (291.1 ± 142.7), followed by acute mastitis (215 ± 21.2). Among benign cases, fibroadenoma had highest no. of Me cells (369.6 ± 76.1). The papillary carcinoma had very less number of myoepithelial cells with a mean of 2.0 ± 2.8. Invasive ductal carcinoma and high grade invasive carcinoma had 0 ME cells.

Details of which are mentioned in Table 10 and Chart 10.

10. Presence/ Absence of No. of ME cells in Benign/Malignant cases

| Table 11: Presence/ Absence of No. of ME cells in Benign/Malignant cases | | | | | | |
|--|-----|--------|----|-----------|---------|--|
| No. of ME | B | Benign | | Malignant | | |
| | Ν | % | Ν | % | p value | |
| Present | 86 | 86% | 7 | 29% | | |
| Absent | 14 | 14% | 17 | 71% | <0.001* | |
| Total | 100 | 100% | 24 | 100% | | |

Note: * significant at 5% level of significance (p<0.05)

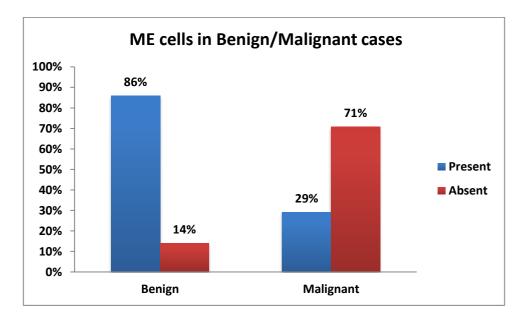

Chart 11: Presence/ Absence of No. of ME cells in Benign/Malignant cases

Among 100 benign cases, ME cells were present in 86 cases (86%) and absent only in 14 cases (14%). Among 24 malignant cases ME cells were absent in 17 cases (71%) and present only in 7 cases (29%). The presence/absence of ME cells was significant in benign and malignant lesion. (Table 11, Chart 11).

11. Mean of ME Cells in Benign/Malignant

| Table 12 : Mean of ME Cells in Benign/Malignant | | | | | | |
|---|-------|-------|---------|---------|---------|--|
| | Ben | ign | Maligna | p value | | |
| Mean of ME Cells | Mean | SD | Mean | SD | p value | |
| | 287.3 | 163.6 | 3.1 | 5.7 | <0.001* | |

Note: * significant at 5% level of significance (p<0.05)

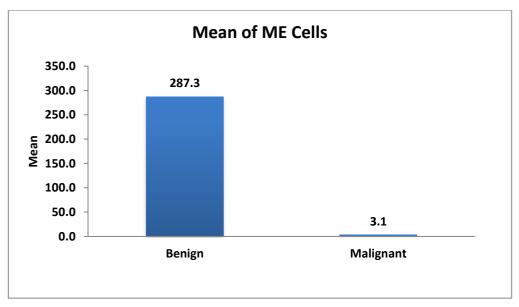

Chart 12: Mean of ME Cells in Benign/Malignant

| Table 13: Mean of ME Cells in Benign non-neoplastic, Benign neoplastic & Malignant lesions | | | | |
|--|-------|-------|---------|--|
| Diagnosia | No. | ME | | |
| Diagnosis | Mean | SD | p value | |
| Benign Non-Neoplastic | 156.8 | 141.9 | | |
| Benign Neoplastic | 352.1 | 45.2 | <0.001* | |
| Malignant | 3.1 | 5.7 | | |

Note: * significant at 5% level of significance (p<0.05)

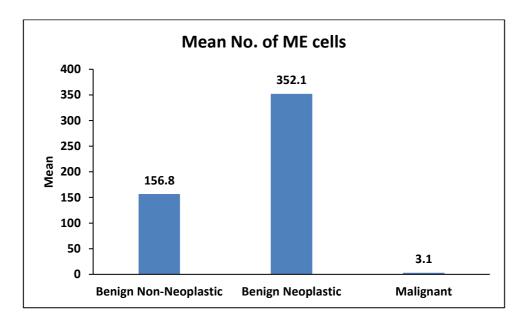

Chart 13: Mean of ME Cells in Benign non-neoplastic, Benign neoplastic & Malignant lesions

The difference of mean of ME cells in inflammatory lesions and others, benign and malignant lesions were significant (<0.001). Table 12 & Chart 12. Also the mean ME cells in benign non-neoplastic lesion was 156.8 ± 141.9 , benign neoplastic lesions was 352.3 ± 45.2 whereas mean ME cells in malignant lesions was 3.1 ± 5.7 . Details of which are mentioned in Table 13 and chart 13.

12. Test Characteristics

| Table 14: Test Characteristics | | | |
|--------------------------------|-----------------|--|--|
| | No. of ME Cells | | |
| Sensitivity | 86.0% | | |
| Specificity | 70.8% | | |
| PPV | 92.5% | | |
| NPV | 54.8% | | |
| Accuracy | 83.1% | | |

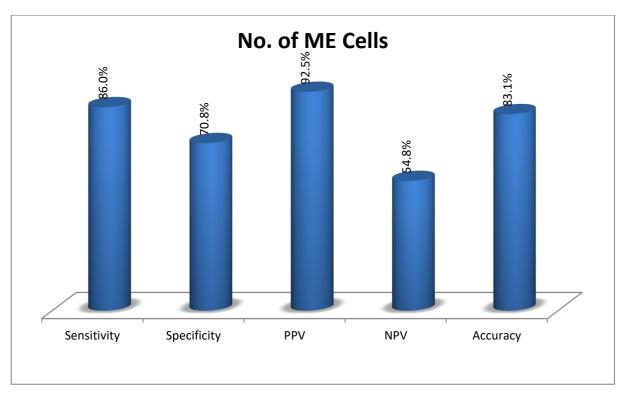

Chart 14: Test Characteristics

The sensitivity, specificity, positive predictive value, negative predictive value and accuracy of ME cells, benign pairs and bipolar nuclei are 86%,70.8%, 92.5%, 54.8% and 83.1% respectively. Details are mentioned in Table 14 and Chart 14.

13. TP,TN,FP,FN OF ME CELLS

| Table- 15 : TP,TN,FP,FN OF ME CELLS | | | |
|-------------------------------------|-----------------|--|--|
| | No. of ME Cells | | |
| TP (true positive) | 86 | | |
| FN (false negative) | 14 | | |
| FP (false positive) | 7 | | |
| TN (true negative) | 17 | | |

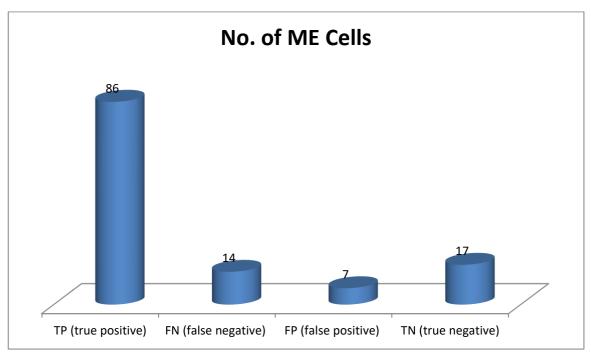

Chart 15: TP, FN, FP, TN

True positivity of ME cells is 86, whereas false positivity is 7. Details of which are mentioned in Table 15 and Chart 15.

14. Cytohistological correlation showing Concordance and Discordance

| Table 16: Cytohistological correlation showing Concordance and Discordance | | | |
|--|----|-------|--|
| Concordance | Ν | % | |
| Concordant | 25 | 83.3 | |
| Discordant | 5 | 16.7 | |
| Total | 30 | 100.0 | |

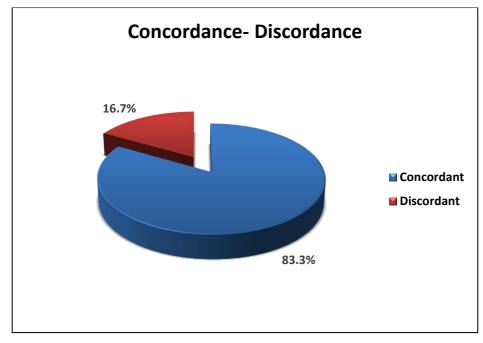

Chart 16: Cytohistological correlation showing Concordance and Discordance

Out of 124 total cases, histopathology correlation was available for 30 cases, out of which 25 cases (83.3%) were concordant and 5 cases (16.7%) were discordant. Details are mentioned in Table 16 and Chart 16.

15. Cytohistological correlation in Benign & Malignant cases

| Table 17: Cytohistological correlation in Benign & Malignant cases | | | | | | |
|--|----------------|-----------------|--------------|--|--|--|
| | Benign (n=100) | Malignant(n=24) | Total(n=124) | | | |
| Histopathology | | | | | | |
| Available | 19 (19%) | 11(45%) | 30 | | | |
| Concordant | 15 | 10 | 25 | | | |
| Discordant | 4 | 1 | 5 | | | |

Out of 100 benign cases, histopathology correlation was available for 19 cases (19%) out of which 15 were concordant. Out of 24 malignant cases, histopathology was available for 11 cases (45%), out of which 10 were concordant. (Table 17)

16. Cytohistological correlation: Case Wise

| Table 18 : Cytohistological correlation: Case Wise | | | | | |
|--|--------------------------------|-------|----------------------------------|------------|------------|
| | | Cases | Cases Histopathology Correlation | | |
| Diagnosis cytology | | Total | Available | Concordant | Discordant |
| | Acute mastitis | 2 | 0 | 0 | 0 |
| | Acute Suppurative | | | | |
| | Inflammation | 5 | 0 | 0 | 0 |
| | Benign cystic lesion of breast | 2 | 0 | 0 | 0 |
| | Epidermal cyst | 1 | 0 | 0 | 0 |
| Benign Non-Neoplastic | Galactocele | 2 | 0 | 0 | 0 |
| | Granulomatous mastitis | 3 | 1 | 1 | 0 |
| | Epithelial Hyperplasia | 25 | 3 | 1 | 2 |
| | Gynecomastia | 6 | 1 | 1 | 0 |
| | Simple cyst with suppurative | | | | |
| | inflammation | 1 | 0 | 0 | 0 |
| | Papillary Neoplasm favoring | | | | |
| Benign | benign lesion | 2 | 0 | 0 | 0 |
| | Benign phyllodes tumor | 1 | 0 | 0 | 0 |
| | Fibroadenoma | 50 | 14 | 12 | 2 |
| Malignant | Papillary carcinoma | 2 | 2 | 1 | 1 |
| | Ca with prominent mucinous | | | | |
| | features/ Ductal ca with | | | | |
| | mucinous change | 1 | 0 | 0 | 0 |
| | Ductal carcinoma | 5 | 2 | 2 | 0 |
| | High grade invasive carcinoma | 1 | 1 | 1 | 0 |
| | Infiltrating Ductal Carcinoma | 3 | 1 | 1 | 0 |
| | Invasive carcinoma NST | 12 | 5 | 5 | 0 |
| Total | <u> </u> | 124 | 30 | 25 | 5 |

Out of 50 cases of fibroadenoma, 14 cases had histopathology correlation and out of which 12 were concordant with and 2 was discordant. Also out of 12 cases of invasive carcinoma NST, 5 cases had histopathology correlation and all 5 were concordant. Details of which are mentioned in Table 18.

Illustrations

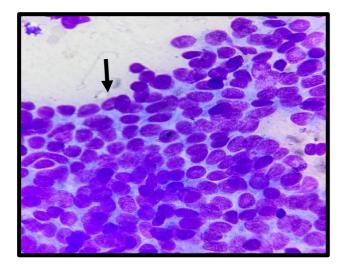

Fig 1: Ductal epithelial cells in sheets 1000x Geimsa

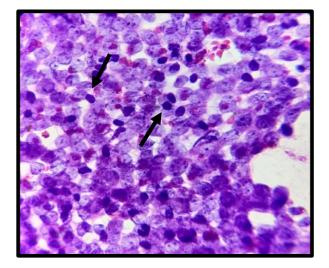

Fig 2: ME cells Fibroadenoma 1000x PAP

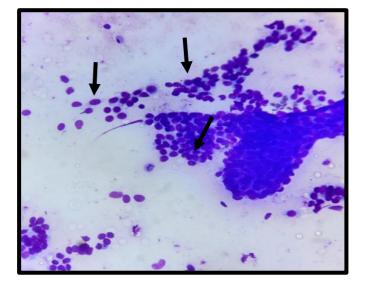

Fig 3: Fibroadenoma showing ductal cells and ME cells 400x Geimsa

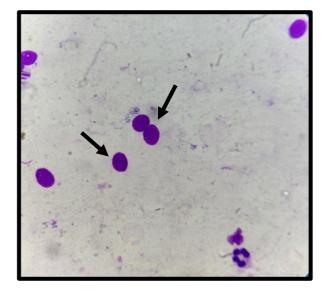

Fig 4: Benign pairs and Bipolar nuclei 1000x Geimsa

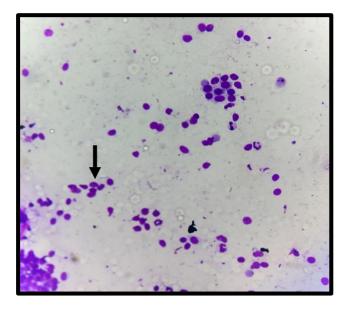

Fig 5: Gynaecomastia showing ME cells 400x Geimsa

Fig 6: Aypical Ductal hyperplasia 400x PAP

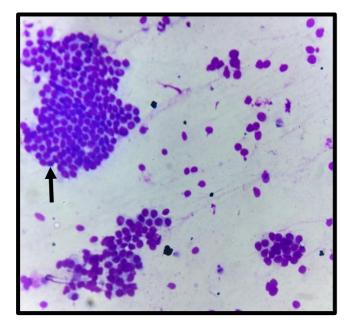

Fig 7: Benign ductal proliferation without atypia showing ME cells 400x Geimsa

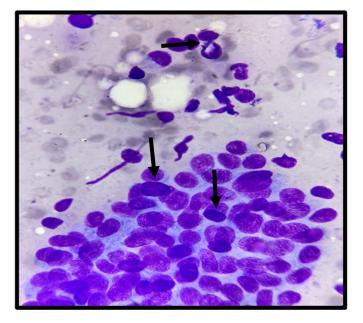

Fig 8: Benign ductal proliferation without atypia showing ME cells 1000x Geimsa

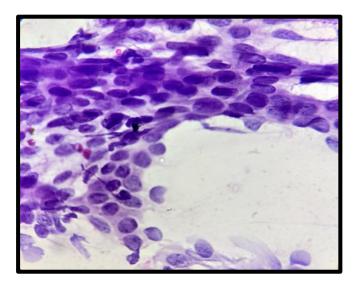

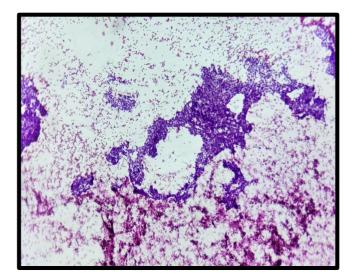

Fig 9: Benign Pyllodes tumor 1000x PAP

Fig 10: Papillary Neoplasm favouring benign lesion 100x PAP

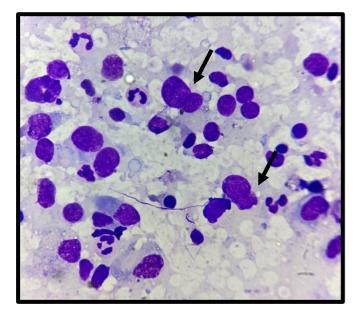

Fig 11: Infiltrating Ductal Carcinoma. Note the nuclear atypia, pleomorphism, Irregular nuclear membrane and absence of ME cells 1000X Geimsa

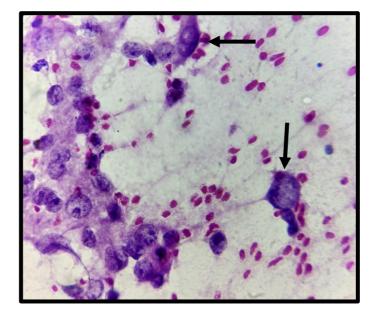

Fig 12: Infiltrating Ductal Carcinoma showing pleomorphism & absence of ME cells 1000x PAP

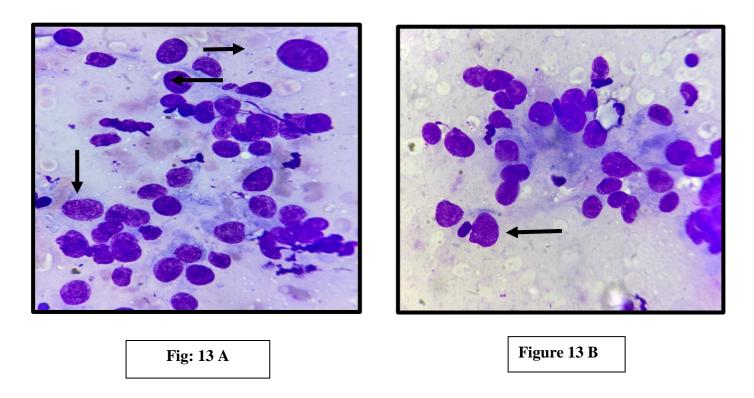

Fig 13 A & 13 B: High Grade Invasive Carcinoma. Note the severe nuclear atypia, pleomorphism, Irregular nuclear membrane & absence of ME cells 1000X Geimsa

Discussion

FNA is used to assess palpable breast masses and cysts as well as non-palpable mammographic deviations.⁵⁰ FNA does not necessitate anesthesia or hospitalization, and it takes a few minutes to perform. So it is the most rapid and most versatile for diagnosis of a malignant tumor and it also permit the patient to participate in the choice of therapies that lead to preservation of the breast [i.e., local or segmental resection (lumpectomy)], followed by radiotherapy and chemotherapy. So FNA saves anxiety, time, and money. FNA is principally valuable when the level of clinical suspicion is low, which can either be because of the type of aberration involved or the young age of the patient. Under these circumstances, the probabilities that the lesion will be benign are very high, and thus the health care provider may be hesitant to vouch for a traumatic and costly tissue biopsy

Myoepithelial cells are identifiable as small, spindly, occasionally curved, dark homogeneous bipolar nuclei with very scanty cytoplasm that may either appear singly or adhere to epithelial fragments. In very well processed, air-dried aspiration smears, slender wisps of extended cytoplasm at both ends of the oval nucleus may be observed occasionally. The presence and acknowledgment of myoepithelial cells are of major diagnostic significance⁵³

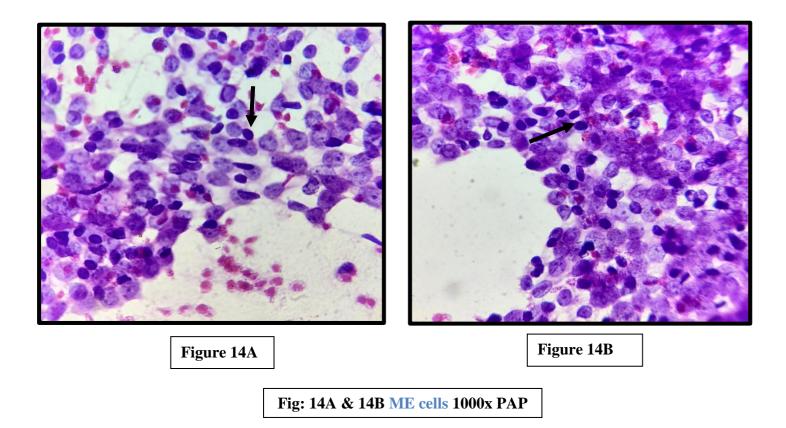

The presence of myoepithelial cells has been documented as a prominent feature of benign breast disease which distinguishes it from malignant lesions. However, its existence has rarely been studied.²

Among benign cases, fibroadenoma had the maximum number of ME cells i.e. 369.6 ± 76.1 . Among benign non-neoplastic lesion, granulomatous mastitis had maximum no. of ME cells (325 ± 25). The papillary carcinoma had very less number of myoepithelial cells with a mean of 2.0 ± 2.8 . Invasive ductal carcinoma and High grade invasive carcinoma had 0 myoepithelial cells. (Table 10)

Thus the difference in the number of myoepithelial cells was not much between some benign lesions but the myoepithelial cells were markedly decreased or seldom found in malignant lesions. Also there was significant difference of mean of ME cells between benign non-neoplastic and benign neoplastic lesions. P value between the benign and malignant cases & benign neoplastic and Benign non-neoplastic cases for the average number of myoepithelial cells was found to be significant (p<0.001). The present study also showed insignificant differences for the number of myoepithelial cells between various benign conditions except for: Epithelial hyperplasia (291.1 \pm 142.7) and papillary neoplasm favoring benign lesion (ME cells=25.0 \pm 7.1), fibroadenoma (ME cells=391 \pm 86.2) and gynecomastia (ME cells=121.7 \pm 160.1), benign phyllodes tumor (ME cells9 \pm 0) and

acute mastitis (ME cells=215.0±21.2.

In a study done by Pattari SK et al² in 2008, he found the mean number of ME cells per 1000 ductal cells on cytology smears in malignant lesions was 5.1 ± 5.5 , in carcinoma in-situ was 30.8 ± 25 , Proliferative breast disease was 28.3 ± 20.2 , and in benign breast lesions was 38.4 ± 38.8 . His study favors our study.

Agarwal P et al⁴¹ in 2017 studied 50 cases in her study and found out that ME cells were maximum in cases of benign breast disease with non-specific descriptive (359.1) followed by fibroadenoma (161.1) and granulomatous mastitis (92). No. of ME cells were very less in ductal carcinoma with a mean of 5.8, and there was statistically significant difference between the mean of myoepithelial cells/1000 ductal cells in benign and malignant lesions. Our findings also matches the findings of her study.

The sensitivity, specificity and accuracy of ME cells to detect benign lesion is 86%, 70.8% and 83.1% respectively. (Table 14)

In our study of 124 cases, ME cells were maximally present in benign cases (86 cases, 86%) only 7 malignant cases (29%). The presence/absence of ME cells was significant in benign and malignant lesion. (Table 11).

Andra R et al⁶² in 2000, also found the presence of ME cells more in Benign cases (94%) than in malignant cases(17%)

Bofin et al⁶¹ in 2004, found myoepithelial cells in 87% of benign cases and 26% of malignant cases. He only labelled the presence or absence of ME cells in breast lesions and found that myoepithelial cells were absent or markedly reduced in invasive carcinomas. Their results are similar to the results of our study.

Choi YD et al⁵⁹ in 2006, also found similar results in his studies. Hence their findings are in favor of our study.

Also it was found that the cases under our study were between 04-84 years of age. Maximum number of cases were in age group of 21-30 years (37.1%). (Table 2).

Hussain et al⁵⁴ in 2005, studied 50 patients and found the age distribution was between 15-65 years and the maximum patients were seen in age group of 31-40 yrs.

Homesh et al⁵⁵ in 2005, also revealed similar findings having maximum number of cases between the age group of 22-44 years.

Khemka et al⁵⁶ in 2009, found in his study that The maximum number of women was in the age group of 40-44

years, followed by 30-34 years.

The age of all benign cases ranged from 12 to 80 years with majority of cases in between 21-30 years (46%), Table 3.

Khemka et al⁵⁶ in 2009, observed that benign lesions of breast were more commonly seen in younger age groups with maximum patients in 30-34 years of age. Our findings are in concordance with his study.

The age of all malignant cases ranged from 04 to 84 years with majority of cases in between >50 years (50%) (Table 4).

Khemka et al⁵⁶ reported the maximum number of patients with malignant cases in between 40-44 yrs.

Ganiat et al⁵⁷ reported maximum number of patients with malignant lesions in 4th to 7th decade which is in concordance with our study.

In our present study Out of 124 cases, females patients were 91.1% of cases and male patients with breast lump were only 8.9% of cases.

GPS Yeoh et al⁵⁸ in 1998 studied a total of 1533 FNAC cases from 1447 patients were submitted during the study period. Six of the patients were male. Our study is similar to his study.

In our study right breast was involved more than the left breast having 62 cases (50%) and 59 cases (47.6%) respectively. Bilateral involvement of breast was noted in 3 cases (2.4%). Table 6.

Tavassoli et al³⁴ in 1991, studied 31 cases, out of which 16 cases were present in right breast and 14 cases were present in left breast which favors our study.

Hussain et al⁵⁴ in 2005, showed left breast involvement in 27 patients (54%) and right breast involvement in 23 cases (46%) and concluded that left breast was involved more commonly than right.

Khemka et al⁵⁶ in 2009, observed in their patient that left breast was more commonly involved than the right breast. They found that right breast was involved in 22 patients while left breast was involved in 28 cases.

Pooja Agarwal et al⁴¹ in 2017 studied 50 cases, out of which cases, 32 were left-sided (68%).

Among all four quadrants, superolateral quadrant was most common quadrant involved for breast lesion in present study (51 cases, 41.1%). (Table 7).

Hussain et al⁵⁴ in 2005 in their study, had 29 patients (58%) with lump in upper- outer and thus concluded that

upper-outer quadrant was most commonly involved quadrant in breast lesions.

Khemka et al⁵⁶ in 2009, also observed upper-outer quadrant as the commonest quadrant to be involved in breast lesions. The presently study is in concordance with above studies.

Out of 124 cases, maximum cases had single lump in the breast (118 cases, 95.2%) and few cases (6 cases, 4.8%) had multiple (2) lumps in the affected breast.

Choi YD et al⁵⁹ in 2006, studied 55 cases out of which 18 cases were multiple breast lumps. Hence majority of cases had single breast lump which is similar to our study.

In this study of 124 cases, 100 cases (80.6%) were benign and 24 cases (19.4%) were malignant. Among these benign cases, 47 cases were of benign non-neoplastic lesions and 53 were of benign neoplastic lesions. (Table 10).

GPS Yeoh et al⁵⁸ in 1998 studied 1533 breast masses on FNAC and found that 70.4 percent cases were benign, followed by malignant cases (4.4 %), followed by atypical cases (3.3 %) followed by suspicious cases (1.2 %), his results were similar to our study.

Ganiat et al⁵⁷ in 2009, studied 757 cases on FNAC and found out that maximum number of cases were benign (50.2 %) followed by malignant cases (31.4 %) followed by suspicious malignant case (9.5 %) and inflammatory cases (7.4 %).

In present study, out of 124 cases, maximum cases (100) were benign, among which 50 cases (40.3%) were of fibroadenoma followed by epithelial hyperplasia (25 cases, 20.5%) followed by Gynecomastia (6 cases, 4.8%). 24 cases were malignant in the present study., among which Invasive Carcinoma was most common (12 cases, 9.6%) (Table 15).

Jayaram et al⁴² in 1996 studied 543 cases on FNAC with fibrocystic disease (39.8%) as the most common lesions followed by fibroadenoma (32.8%).

Alexandre et al⁶⁰ in 2008, documented fibroadenoma as most common benign lesion (19 cases out of 42 benign cases, 45.2%) in their study.

Pattari SK et al² in 2008, studied 71 cases and documented infiltrating ductal carcinoma as the most common lesion (24/71) in their study amongst the histologically confirmed breast aspirates. Our observation was close to

the studies performed by Alexandre et al.⁶⁰

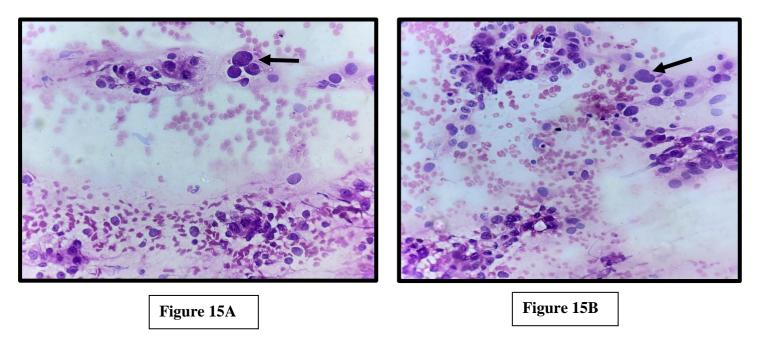

Fig: 15A & 15B Invasive Carcinoma NST showing plemorphism & absence of ME cells 400x H&E

Out of 100 benign cases, histopathology correlation was available for 19 cases (19%) out of which 15 were concordant. Out of 24 malignant cases, histopathology was available for 11 cases (45%), out of which 10 were concordant. (Table 25). Out of 50 lesions reported as fibroadenoma, histology was available for 14 cases. Out of these 12 were confirmed histologically (Table 26) 1 case was diagnosed as lactating adenoma and 1 case was diagnosed as fibrocystic change on histology. Also 2 cases of Epithelial hyperplasia were diagnosed as fibroadenoma and fibrocystic disease. Out of 2 cases of papillary carcinoma 1 was diagnosed as Invasive carcinoma NST on HPR.

Jayaram et al⁴² in 1996, performed FNAC on breast lumps and reported that out of 93 cytologically benign cases, 3 cases (3.22 %) were malignant and out of 61 malignant cases, 1 case (1.66 %) was benign on histology. The present study is in concordance with his study.

GPS Yeoh et al⁵⁸ in 1998, reported that out of 103 benign and atypical cases on cytology, 97 cases (94.17 %) were benign and 6 cases (5.8 %)were malignant on histology whereas out of 25 suspicious or malignant cases on FNAC, 2 cases (8%) were benign and 23 (92%) were malignant on histology.

53

Kollur SM⁴³ in 2006, did a retrospective analysis of 110 cases of FNA smears, diagnosed as fibroadenoma of which surgical pathology follow-up was done in 33. The cytohistological correlation was obtained in 26 of 33 (79%) cases.

Conclusion

In the present study, it was found that on quantification, the mean of ME cells in benign breast lesions was much more than that found in malignant breast lesions where they were either very much reduced or absent, making the occurrence of ME cells and its frequency a characteristic feature of benignancy. Quantification of ME cells was helpful to not only differentiate between benign and malignant lesions but also to differentiate between benign non-neoplastic and benign neoplastic lesions where the difference of their mean of ME cells was statistically significant.

We hereby conclude that quantification of myoepithelial cells is a key to distinguish benign from malignant lesions in fine-needle aspiration cytology of the breast.

<u>Summary</u>

FNAC has become popular as a valuable tool in preoperative assessment of breast masses, and because of its high accuracy, sensitivity, and specificity. It has grown popular as it provides a fast and easy approach. Being inexpensive, it makes it affordable and can be performed with little complications.

ME cells, benign pairs and bipolar nuclei assessment by FNAC of patients with breast lumps not only reduce the cost of management but also save the patient from unnecessary operative procedures and overtreatment.

In our study, a total of 124 cases have been studied, the majority being females. The age of the patients ranged between 4-84 years having the right breast more commonly involved. Superolateral quadrant was the most commonly involved.

Among 124 cases, 47 cases were benign non-neoplastic, 53 cases were benign neoplastic and 24 cases were malignant. On quantification, it was found that the number of ME cells was very much higher in benign lesions when compared to malignant ones and the difference was statistically significant. Also, quantification was helpful to distinguish between non-neoplastic benign lesions and neoplastic benign lesions. Besides having a very less no. of ME cells in carcinoma cases, ME cells were also found to be absent in many such cases.

Hence, this study not only helps to reduce mortality and morbidity of the patient by preventing over treatment, but also promotes timely management. This justifies the time and energy spent in understanding the importance of these entities in breast lesions whose significance was not much explored till yet.

Bibliography

- 1. Dey P. Diagnostic cytology. 2nd ed. New Delhi: Jaypee Brothers; 2018. p. 347-376.
- 2. Pattari SK, Dey P, Gupta SK, Joshi K. Myoepithelial Cells: Any role in aspiration cytology smears of breast tumors?. Cytojournal. 2008;5:9.
- 3. Orell S, Sterrett G, Orell S. Orell & Sterrett's fine needle aspiration cytology. 5th ed. Edinburgh: Churchill Livingstone/Elsevier; 2012. p. 156-209
- 4. Dudgeon LS, Patrick CV. A new method for the rapid microscopical diagnosis of tumors: with an account of 200 cases so examined. British Journal of Surgery. 1927 Oct;15(58):250-61
- 5. Martin HE. Ellis. EB Aspiration biopsy. Surg. Gynaecol. Obstet. 1934;59:578-89.
- Cowin P, Wysolmerski J. Molecular mechanisms guiding embryonic mammary gland development. Cold Spring Harbor perspectives in biology. 2010 Jun 1;2(6):a003251.
- Van Keymeulen A, Rocha AS, Ousset M, Beck B, Bouvencourt G, Rock J, Sharma N, Dekoninck S, Blanpain C. Distinct stem cells contribute to mammary gland development and maintenance. Nature. 2011 Nov;479(7372):189-93.
- Olin PP, Anbazhagan R. Bartko Ya J, et al Breast development gives insights into breast disease. Histopathology 1998;33:275-2&3.
- Hoda SA, Brogi E, Koerner F, Rosen PP. Rosen's breast pathology. Lippincott Williams & Wilkins; 2014. P. 1-217
- Masood S, Lu L, Assaf-Munasifi M, McCaulley K. Application of immunostaining for muscle specific actin in detection of myoepithelial cells in breast fine-needle aspirates. Diagnostic cytopathology. 1995 Jul;13(1):71-4.
- 11. Orell S, Sterrett G, Orell S. Orell & Sterrett's fine needle aspiration cytology. 5th ed. Edinburgh: Churchill Livingstone/Elsevier; 2012. p. 1-7
- Bibbo M, Wilbur D. Comprehensive Cytopathology. 3rd ed. London: Elsevier Health Sciences; 2014. p. 713-762.
- 13. Lee KC, Chan JK, Ho LC. Histologic changes in the breast after fine-needle aspiration. The American journal of surgical pathology. 1994 Oct;18(10):1039-47.
- 14. Fornage BD, Sneige N, Singletary SE. Masses in breasts with implants: diagnosis with US-guided fineneedle aspiration biopsy. Radiology. 1994 May;191(2):339-42.
- 15. Lieske B, Ravichandran D, Wright D. Role of fine-needle aspiration cytology and core biopsy in the preoperative diagnosis of screen-detected breast carcinoma. British journal of cancer. 2006 Jul;95(1):62-6.

- 16. Silverman JF. Diagnostic accuracy, cost-effectiveness, and triage role of fine-needle aspiration biopsy in the diagnosis of palpable breast lesions. The Breast Journal. 1995 Jan;1(1):3-8.
- 17. Collaço LM, de Lima RS, Werner B, Torres LF. Value of fine needle aspiration in the diagnosis of breast lesions. Acta cytologica. 1999;43(4):587-92.
- Wang HH, Ducatman BS, Eick D. Comparative features of ductal carcinoma in situ and infiltrating ductal carcinoma of the breast on fine-needle aspiration biopsy. American journal of clinical pathology. 1989 Dec 1;92(6):736-40.
- 19. Al-Kaisi N. The spectrum of the" gray zone" in breast cytology. A review of 186 cases of atypical and suspicious cytology. Acta cytologica. 1994;38(6):898.
- 20. Layfield LJ, Mooney EE, Glasgow B, Hirschowitz S, Coogan A. What constitutes an adequate smear in fine-needle aspiration cytology of the breast?. Cancer Cytopathology: Interdisciplinary International Journal of the American Cancer Society. 1997 Feb 25;81(1):16-21.
- 21. Uniform approach to breast fine-needle aspiration biopsy. National Cancer Institute Fine-Needle Aspiration of Breast Workshop Subcommittees. Diagn Cytopathol. 1997;16(4):295-311.
- 22. Zajdela A, Zillhardt P, Voillemot N. Cytological diagnosis by fine needle sampling without aspiration. Cancer. 1987 Mar 15;59(6):1201-5.
- Eckert R, Howell LP. Number, size, and composition of cell clusters as related to breast FNA adequacy. Diagnostic cytopathology. 1999 Aug;21(2):105-11.
- 24. Tot T. The theory of the sick breast lobe and the possible consequences. International Journal of Surgical Pathology. 2007 Oct;15(4):369-75.
- 25. Rosai J. Rosai and Ackerman's surgical pathology. 11th ed. Edinburgh: Mosby; 2018. p. 1434-1512.
- 26. Gray W, Kocjan G. Diagnostic cytopathology. 3rd ed. Edinburgh: W.B. Saunders; 2010. p. 179-230.
- Field A, Raymond W, Schmitt F. The International Academy of Cytology Yokohama System for reporting breast fine needle aspiration biopsy cytopathology. 1st ed. Switzerland: Springer; 2020. p. 1-130.
- 28. Isa NA, Subramaniam E, Mashor MY, Othman NH. Fine needle aspiration cytology evaluation for classifying breast cancer using artificial neural network. In American Journal of applied sciences 2007.Altaf FJ. Pattern of breast diseases: King Khalid National Guard Hospital experience. Annals of Saudi medicine. 2001 May;21(3-4):239-41.
- 29. Ohtani H, Sasano N. Myofibroblasts and myoepithelial cells in human breast carcinoma. Virchows Archiv A. 1980 Feb 1;385(3):247-61.
- 30. Gusterson BA, Warburton MJ, Mitchell D, Ellison M, Neville AM, Rudland PS. Distribution of myoepithelial cells and basement membrane proteins in the normal breast and in benign and malignant breast diseases. Cancer research. 1982 Nov 1;42(11):4763-70.

- 31. Nagle RB, Böcker W, Davis JR, Heid HW, Kaufmann M, Lucas DO, Jarasch ED. Characterization of breast carcinomas by two monoclonal antibodies distinguishing myoepithelial from luminal epithelial cells. Journal of Histochemistry & Cytochemistry. 1986 Jul;34(7):869-81.
- 32. Tsuchiya S, Maruyama Y, Koike Y, Yamada K, Kobayashi Y, Kagaya A. Cytologic characteristics and origin of naked nuclei in breast aspirate smears. Acta cytologica. 1987 May 1;31(3):285-90.
- 33. Gottlieb C, Raju U, Greenwald KA. Myoepithelial cells in the differential diagnosis of complex benign and malignant breast lesions: an immunohistochemical study. Modern pathology: an official journal of the United States and Canadian Academy of Pathology, Inc. 1990 Mar 1;3(2):135-40.
- 34. Tavassoli FA. Myoepithelial lesions of the breast: myoepitheliosis, adenomyoepithelioma, and myoepithelial carcinoma. The American journal of surgical pathology. 1991 Jun 1;15(6):554-68.
- 35. McCluggage WG, McManus DI, Caughley LM. Fine needle aspiration (FNA) cytology of adenoid cystic carcinoma and adenomyoepithelioma of breast: two lesions rich in myoepithelial cells. Cytopathology. 1997 Jan;8(1):31-9.
- 36. Moriki T, Takahashi T, Ueda S, Wada M, Ichien M, Hashimoto M. Cytopathology of the breast--benign and malignant neoplastic conditions. Rinsho byori. The Japanese Journal of Clinical Pathology. 1999 Jul 1;47(7):585-92.
- 37. Barbareschi M, Pecciarini L, Cangi MG, Macrì E, Rizzo A, Viale G, Doglioni C. p63, a p53 homologue, is a selective nuclear marker of myoepithelial cells of the human breast. The American journal of surgical pathology. 2001 Aug 1;25(8):1054-60.
- 38. Reis-Filho JS, Albergaria A, Milanezi F, Amendoeira I, Schmitt FC. Naked nuclei revisited: p63 immunoexpression. Diagnostic cytopathology. 2002 Sep;27(3):135-8.
- 39. Böcker W, Moll R, Poremba C, Holland R, Van Diest PJ, Dervan P, Bürger H, Wai D, Diallo RI, Brandt B, Herbst H. Common adult stem cells in the human breast give rise to glandular and myoepithelial cell lineages: a new cell biological concept. Laboratory investigation. 2002 Jun;82(6):737-46.
- 40. Bofin AM, Lydersen S, Hagmar BM. Cytological criteria for the diagnosis of intraductal hyperplasia, ductal carcinoma in situ, and invasive carcinoma of the breast. Diagnostic Cytopathology. 2004 Oct;31(4):207-15.
- 41. Agarwal P, Prakash P, Bhadhkaria T, Prakash S, Bhagat R. A Study of Myoepithelial Cells in Fine Needle Aspirates from Breast Lump Using Antibody to p63. Annals of Pathology and Laboratory Medicine. 2017 Feb 19;4(1):p. 63-68.
- 42. Jayaram G, Alhady SF, Yip CH. Cytological analysis of breast lesions: A review of 780 cases. Malaysian Journal of Pathology. 1996 Dec 1;18:81-8.
- 43. Kollur SM, El Hag IA. FNA of breast fibroadenoma: observer variability and review of cytomorphology with cytohistological correlation. Cytopathology. 2006 Oct;17(5):239-44.

- 44. O Obaseki DE, Olu-Eddo AN, Ogunbiyi JO. Diagnostic accuracy of fine needle aspiration cytology of palpable breast masses in Benin City, Nigeria. West African Journal of Medicine. 2010 Jul 1;29(4).
- 45. Sneige N. Fine-needle aspiration of the breast: a review of 1,995 cases with emphasis on diagnostic pitfalls. Diagnostic cytopathology. 1993 Jan;9(1):106-12.
- 46. Greenberg M. Diagnostic pitfalls in the cytological interpretation of breast cancer. Pathology. 1996 Jan 1;28(2):113-21.
- 47. Arshid FR. False-positive reports in fine needle biopsy of breast lesions. Pathology. 2001 Jan 1;33(4):428-36.
- 48. Farshid G, Moinfar F, Meredith D, Peiterse S, Tavassoli F. Spindle cell ductal carcinoma in situ. Virchows Archiv. 2001 Jul 1;439(1):70-7.
- 49. Foxcroft LM, Evans EB, Porter AJ. Difficulties in the pre-operative diagnosis of phyllodes tumours of the breast: a study of 84 cases. The Breast. 2007 Feb 1;16(1):27-37.
- 50. Cibas E, Ducatman B. Cytology. 4th ed. China: Elsevier Saunders; 2014. p. 233-266.
- 51. Rogers LA, Lee KR. Breast carcinoma simulating fibroadenoma or fibrocystic change by fine-needle aspiration: a study of 16 cases. American journal of clinical pathology. 1992 Aug 1;98(2):155-60.
- 52. Shabb NS. Phyllodes tumor. Fine needle aspiration cytology of eight cases. Acta cytologica. 1997;41(2):321-6.
- 53. Koss L. Koss' diagnostic cytology and its histopathologic bases. 5th ed. Philadelphia: Lippincott Williams & Wilkins; 2006. p. 1081-1147.
- 54. Hussain MT. Comparison of fine needle aspiration cytology with excision biopsy of breast lump. Journal of the College of Physicians and Surgeons--Pakistan: JCPSP. 2005 Apr;15(4):211-4.
- 55. Homesh NA, Issa MA, El-Sofiani HA. The diagnostic accuracy of fine needle aspiration cytology versus core needle biopsy for palpable breast lump (s). Saudi medical journal. 2005 Jan;26(1):42-6.
- 56. Khemka A, Chakrabarti N, Shah S, Patel V. Palpable breast lumps: fine-needle aspiration cytology versus histopathology: a correlation of diagnostic accuracy. Internet J Surg. 2009;18(1).
- 57. Omoniyi G. Cytopathological Review of Breast Lesions In Ile-Ife Nigeria. The Internet Journal of Third World Medicine. 2009;8(1):10-25.
- 58. Yeoh GP, Chan KW. Fine needle aspiration of breast masses: an analysis of 1533 cases in private practice. Hong Kong Medical Journal. 1998 Sep;4:283-8.
- 59. Choi YD, Gong GY, Kim MJ, Lee JS, Nam JH, Juhng SW, Choi C. Clinical and cytologic features of papillary neoplasms of the breast. Acta cytologica. 2006;50(1):35.
- 60. Barra AD, Gobbi H, de L. Rezende CA, Gouvêa AP, de Lucena CÊ, Reis JH, Costa e Silva SZ. A comparision of aspiration cytology and core needle biopsy according to tumor size of suspicious breast lesions. Diagnostic cytopathology. 2008 Jan;36(1):26-31.

- 61. Bofin AM, Lydersen S, Hagmar BM. Cytological criteria for the diagnosis of intraductal hyperplasia, ductal carcinoma in situ, and invasive carcinoma of the breast. Diagnostic Cytopathology. 2004 Oct;31(4):207-15.
- 62. Frost AR, Tabbara SO, Poprocky LA, Weiss H, Sidawy MK. Cytologic features of proliferative breast disease: a study designed to minimize sampling error. Cancer Cytopathology. 2000 Feb 25;90(1):33-40.

ANNEXURE-I

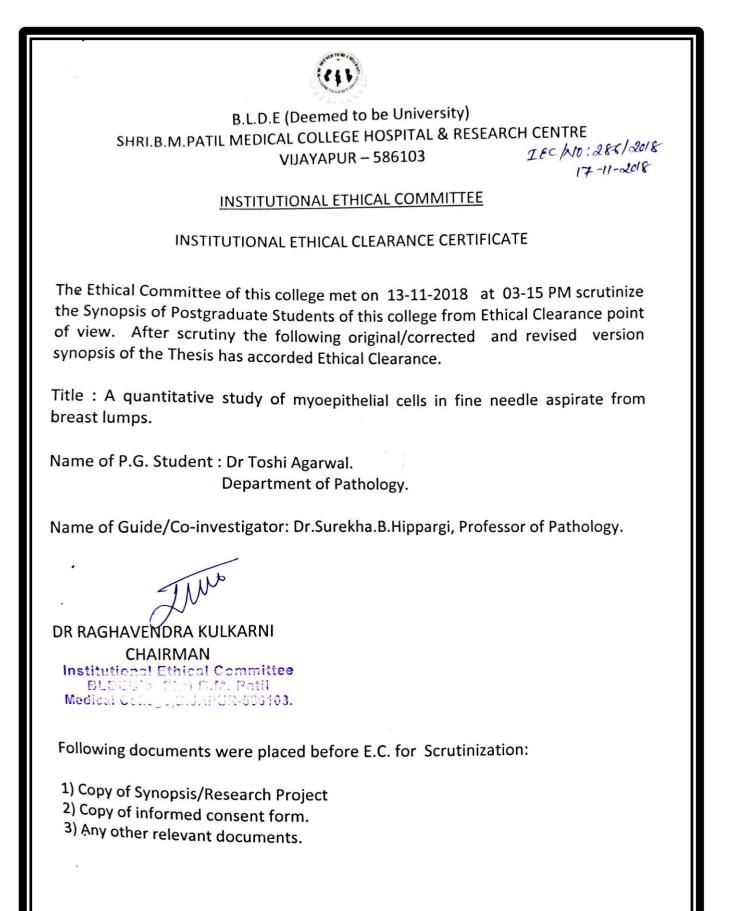

ANNEXURE-II

B.L.D.E (Deemed to be University), SHRI B. M. PATIL MEDICAL COLLEGE HOSPITAL AND RESEARCH CENTER, VIJAYAPURA-586103

INFORMED CONSENT FOR PARTICIPATION IN DISSERTATION/RESEARCH

I, the undersigned,______,S/O D/O W/O_____,aged___years, ordinarily resident of______do hereby state/declare that Dr. ______ of Hospital has examined me thoroughly on______at____(place) and it has been explained to me in my own language that I am suffering from ______ disease (condition) and this disease/condition mimic following diseases . Further Doctor informed me that he/she is conducting dissertation/research titled______under the guidance of Dr._____requesting my participation in the study. Apart from routine treatment procedure, the pre-operative, operative, post-operative and follow-up observations will be utilized for the study as reference data.

Further Doctor has informed me that my participation in this study help in evaluation of the results of the study which is useful reference to treatment of other similar cases in near future, and also I may be benefited in getting relieved of suffering or cure of the disease I am suffering.

The Doctor has also informed me that information given by me, observations made/ photographs/ video graphs taken upon me by the investigator will be kept secret and not assessed by the person other than me or my legal hirer except for academic purposes.

The Doctor did inform me that though my participation is purely voluntary, based on information given by me, I can ask any clarification during treatment / study related to diagnosis, procedure of treatment, result of treatment or prognosis. At the same time I have

been informed that I can withdraw from my participation in this study at any time if I want or the investigator can terminate me from the study at any time from the study but not the procedure of treatment and follow-up unless I request to be discharged.

After understanding the nature of dissertation or research, diagnosis made, mode of treatment, I the undersigned Shri/Smt_____under my full conscious state of mind agree to participate in the said research/dissertation.

Signature of patient:

Signature of doctor:

Witness: 1.

2.

Date:

Place

ANNEXURE-III

PROFORMA

CASE-

| | Demographic Details: | | |
|----|-------------------------------|--------------------|---------|
| N | ame: | Age : | Sex: |
| OI | PD / IPD No. : | Laboratory number: | FNAC No |
| | Chief complaints: | | |
| | History of present illne | <u>ss:</u> | |
| | Past History | | |
| | Local examination | | |
| | • <u>Size</u> | | |
| | • <u>Quadrant</u> | | |
| | • <u>Single/multiple</u> | | |
| | • <u>Unilateral/Bilateral</u> | | |
| | • <u>Consistency</u> | | |
| | Proivisional Diagnosis | | |
| | Cyotological diagnosis: | - | |
| | Number of ME cells on | cytology FNAC: | |

- Histopathological follow up- Yes/No:
 - <u>Concordant/Discordant with cytological diagnosis:</u>

KEY TO MASTER CHART

| S.NO. | Serial Number | | | | | |
|---------|------------------------------------|--|--|--|--|--|
| U/L | Unilateral | | | | | |
| | Ciniaciai | | | | | |
| B/L | Bilateral | | | | | |
| NO. ME. | Number of Myoepithelial cells/1000 | | | | | |
| | ductal cells | | | | | |
| Р | Present | | | | | |
| AB | Absent | | | | | |
| C/D | Concordant/ Discordant | | | | | |
| HPR | Histopathological Report | | | | | |

MASTER CHART

| S.No | Name | Age | Sex | IP/OP | UL/BL/ | Quadrant | Single/ Multi ple | Consiste ncy | Size (cm) | No. ME | Diagnosis cytology | C/D | HPR Diagnosis |
|------|----------------------------|-----|--------|--------|--------|---------------|-------------------------|-----------------|-----------|----------|---|------------|--|
| 1 | B M Hiremath | 63 | М | 429225 | Right | Central | Single | soft to firm | 2.5x3.5 | 4 | Papillary carcinoma | Concordant | Encapsulated low grade papillary ca |
| | Chandragoud a | | | | | | | | | | | | |
| 2 | Shankargoud a Sasanur | 50 | М | 42671 | Right | Central | Single | Firm | 6x6 | 110 | Acute Suppurative Inflammation | | |
| 3 | Shahira Banu Yalagar | 27 | F | 437545 | Right | Superolateral | Single | Firm | 3x2 | 400 | Fibroadenoma | | |
| 4 | Savita Pujari | 35 | F | 449838 | Left | Superolateral | Single | soft | 2x2 | 430 | Fibroadenoma | | |
| 5 | Jyoti Jain | 28 | F | 445359 | Left | Superolateral | Single | Firm | 2x2 | 237 | Acute Suppurative Inflammation | | |
| 6 | Hema Kondaguli | 25 | F | 2762 | Left | Superolateral | Single | Firm | 2.5x2 | 308 | Fibroadenoma | | |
| | Jayashree vishwanath | | | | | | | | | | | | |
| 7 | Anagond | 23 | F | 737 | Left | Superolateral | Single | Firm | 2x2 | 489 | Fibroadenoma | | |
| 8 | Chaya Mali | 30 | F | 11829 | Right | Superolateral | Single | Firm Soft to | 3x3 | 379 | Fibroadenoma | Concordant | Fibroadenoma |
| 9 | Arati Kadakol Laxmi S | 27 | F | 15451 | Right | Superolateral | Single | firm Soft to | 4x3 | 135 | Epithelial hyperplasia | | |
| 10 | Madar Shivleela P | 24 | F | 37185 | Left | Superolateral | Single | firm | 2x2 | 479 | Fibroadenoma | | |
| 11 | Kolamali Suvarna | 24 | F | 43726 | Right | superomedial | Single Multip | Firm | 3x2 | 0 | Galactocele | | |
| 12 | Sarawad | 40 | F | 44507 | Right | superomedial | le-2 | Firm | 2x2 | 203 | Epithelial hyperplasia | | |
| 13 | Laxmi B H Savita M | 18 | F | 47909 | Left | Superolateral | Single | Firm | 3x2 | 507 | Fibroadenoma | | |
| 14 | Magadi | 16 | F | 47908 | Left | superomedial | Single | Firm | 4x4 | 280 | Fibroadenoma | | |
| 15 | Vidyashree Vijaylaxmi | 21 | F | 49267 | Left | Inferolateral | Single | Firm | 3x2 | 442 | Fibroadenoma | Concordant | Fibroadenoma |
| 16 | Rajkumar Hattarsang | 35 | F | 3741 | Left | Superolateral | Single | Soft | 3x3 | 0 | Galactocele | | |
| 17 | Soumya | 47 | F | 465786 | Left | Central | Single | Soft | 1x1 | 368 | Fibroadenoma | | |
| 18 | Renuka | 19 | F | 5549 | Left | superomedial | Single | Firm | 3x2 | 298 | Fibroadenoma | Concordant | Fibroadenoma |
| 19 | Shivaningaw wa Kannal | 60 | F | 67988 | Right | Superolateral | Single | Firm | 2x2 | 8 | Ductal carcinoma | Concordant | Throudenomia |
| 20 | Supriya Hattalli | 22 | F | 79090 | Right | Central | Single | Firm to hard | 5x3 | 365 | Fibroadenoma | | |
| 20 | Laxmibai Basappa | 22 | r | 79090 | Kigiit | Central | Sligie | naru | 383 | 303 | Pibloadenoma | | |
| 21 | Biradar Basappa | 40 | F | 84396 | Right | Superolateral | Single | Firm | 3.5x2 | 479 | Fibroadenoma | | |
| 22 | Dodamani Sangamma B | 75 | М | 84778 | Right | superolateral | single | Firm | 3x2 | 12 | Ductal carcinoma | | Invasive |
| 23 | Goragundagi | 55 | F | 8039 | Left | Inferomedial | Single | Firm | 4x5 | 0 | Papillary carcinoma Simple cyst with | Discordant | Carcinoma NST |
| 24 | Geeta Yalameli | 40 | F | 85147 | Left | superolateral | Single | Firm | 1.5x1 | 0 | suppurative | | |
| 25 | Anjana Gornal | 50 | F | 90599 | Left | Inferolateral | Single | soft to firm | 3x2 | 0 | Benign cystic lesion of breast | | |
| 26 | Channamma | 55 | F | 7685 | Left | inferomedial | single | firm | 3x5 | 300 | Granulomatous mastitis | | |
| 27 | Basamma Waddar | 30 | F | 92099 | Left | Inferolateral | single | Firm | 4x3 | 148 | Epithelial hyperplasia | | |
| 28 | Ishwaramma Math | 28 | F | 98287 | Left | | | firm | 3x2 | 285 | Fibroadenoma | Concordant | Fibroadenoma |
| 28 | Parshuram | | | | | superolateral | single | | | | | Concordant | FIDIOAdelioIlla |
| | chavan Asha kiran | 75 | M F | 99966 | Right | Central | single | soft soft to | 2x1 | 130 0 | Gynecomastia | Gunnalari | Piles and a de |
| 30 | rathod Mahadevi | 23 | | 106843 | Right | superolateral | single | firm | 3x2 | | Epithelial hyperplasia | Concordant | Fibrocystic ds Invasive ductal Ca |
| 31 | sharanappa | 55 | F | 9222 | Right | superomedial | single | Hard | 6x4 | 0 | Ductal carcinoma | Concordant | NST |
| 32 | Ganga Patil | 52 | F | 107162 | Right | central | single | firm | 1x1 | 200 | Acute mastitis | | |
| 33 | Vanita Matali Raghuveer | 35 | F | 110959 | Right | Superomedial | single | firm | 1x1 | 0 | Epidermal cyst | | |
| 34 | Desai Manjula | 13 | М | 112312 | Left | Central | Single | firm | 2x2 | 400 | Gynecomastia | | |
| 35 | sunagad Shanta | 24 | F | 118219 | Left | Superomedial | single | firm | 2x1 | 460 | Fibroadenoma Acute Suppurative | | |
| 36 | Rathod Shivamma | 50 | F | 123487 | Left | Central | single | firm | 2x2 | 200 | Inflammation | | |
| 37 | Jalawadi Mangala | 65 | F | 127685 | Right | Inferolateral | single | firm | 2.5x2 | 465 | Epithelial hyperplasia | | |
| 38 | somu Shridevi | 30 | F | 12654 | Left | Superolateral | single | firm | 2x2 | 300 | Epithelial hyperplasia | | |
| 39 | basavraj seetawwa | 35 | F | 13053 | Right | Central | single | firm | 5x4 | 250 | Fibroadenoma | Discordant | Fibrocystic change |
| 40 | maruti | 30 | F | 13133 | Right | superolateral | single | firm | 8x8 | 461 | Fibroadenoma Ca with prominent | Concordant | Fibroadenoma |
| 41 | Narasawwa Talawar | 45 | F | 149347 | Left | Superior | single | Firm to hard | 10x9 | 0 | mucinous features/ Ductal ca with mucinous change | | |

| | | 1 | 1 | | | | 1 | | | 1 | | | |
|----------------|---|----------------|-------------|------------------|---------------|----------------------------|-------------------|-----------------|--------------------|----------|---|------------|----------------------------|
| 42 | Mahadevi | 29 | F | 150457 | Right | Superior | single | hard | 4x3 | 0 | Epithelial hyperplasia | | D |
| 43 | Lalitabai patil | 37 | F | 150716 | Left | Superior | single | firm | 2x2 | 457 | Fibroadenoma | Concordant | Benign breast ds C/W FA |
| 44 | Gayatri sutar | 32 | F | 151251 | Left | superolateral | single | firm | 3x2 | 556 | Fibroadenoma | | |
| 45 | Bismilla | 50 | F | 14454 | Left | All quadrants | single | hard | 20x10 | 0 | Ductal carcinoma | | |
| 46 | Rakesh marate | 16 | М | 163065 | B/L | Central | Single | soft | 2x2 | 0 | Gynecomastia | | |
| 47 | Lalabi nadaf | 30 | F | 169038 | left | superolateral | single | firm | 3x2 | 230 | Acute mastitis | | |
| 48 | Malakavva | 57 | F | 15664 | Right | All quadrants | | hard | 10x10 | 0 | Invasive carcinoma of NST | Concordant | Invasive Carcinoma NST |
| | Yallamma | | | | | | single | | | | | Concordant | Carcinonia NST |
| 49 | Sasnur Nainsaba B | 29 | F | 176361 | Right | superolateral | single | firm | 3x2 | 400 | Epithelial hyperplasia | | |
| 50 | Gheewale Neelamma S | 28 | F | 176542 | Right | Inferolateral | single | firm | 2x2 | 300 | Fibroadenoma | | |
| 51 | Patangi Shivalila | 20 | F | 177410 | Right | Inferolateral | single multipl | firm | 3x3 2x2, | 415 | Fibroadenoma | Concordant | Fibroadenoma |
| 52 | biradar chandabee | 18 | F | 177868 | Right | Inferolateral | e (2) | firm | 0.5x0.5 | 341 | Fibroadenoma Benign cystic lesion of | | |
| 53 | nadaf | 40 | F | 182910 | Left | Inferolateral | single | firm | 1x1 | 0 | breast | | |
| 54 | Padmavati | 43 | F | 440505 | Left | Inferolateral | single | firm | 1x1 | 370 | Fibroadenoma | | |
| 55 | Bhagyashree Laxman Kalli | 21 | F | 18375 | Left | superolateral | Single | firm | 3x2 | 299 | Fibroadenoma | Concordant | Fibroadenoma |
| | Chandarkala Mallanna | | | | | | | | | | | | |
| 56 | Hugar | 25 | F | 17962 | Left | Inferolateral | single | firm | 2x1 | 200 | Epithelial hyperplasia | | |
| 57 | Ishwari | 35 | F | 459902 | Right | superolateral | Single | Firm | 3x3 | 369 | Fibroadenoma | | Invasive Ductal |
| 58 | Malanbee Prabhavati | 50 | F | 19654 | Right | All quadrants | Single | Hard | 10x10 | 0 | Ductal carcinoma | Concordant | Ca |
| 59 | Bidan | 26 | F | 215902 | Right | Superomedial | Single | firm | 2x2 | 340 | Epithelial hyperplasia | | |
| 60 | Anusuya Madar | 30 | F | 218479 | Left | Superomedial | Single | firm | 2x2 | 452 | Fibroadenoma | | |
| 61 | Shakuntala | 35 | F | 20192 | Right | superolateral | single | firm | 2x2 | 321 | Epithelial hyperplasia | Concordant | Fibroadenoma |
| 62 | Shantabai Chavan | 37 | F | 222952 | Right | Inferolateral | Multip le | Firm | L-3x4, S- 2x2 | 245 | Epithelial hyperplasia | | |
| 63 | Kamalabai Biradar | 24 | F | 227247 | Left | Superomedial | single | Firm | 2x2 | 300 | Epithelial hyperplasia | | |
| 64 | Sudha Natikar | 28 | F | 231354 | Left | superolateral | Single | firm | 5x4 | 350 | Granulomatous mastitis | | |
| | Sharada | | | | | | | | | | | | |
| 65 | Betageri Lakshambai | 33 | F | 237335 | Left | superolateral | single | Firm | 3x4 | 424 | Fibroadenoma | | |
| 66 | Madar Bhagyashree | 45 | F | 238876 | Left | superolmedial | Single | Hard | 4x3 | 07 cells | Invasive carcinoma | | |
| 67 | Halleppanava r | 12 | F | 241392 | Right | All quadrants | single | Firm | 10x6 | 417 | Fibroadenoma | | |
| 68 | Kavita S Rathod | 23 | F | 242535 | Right | Superomedial | Single | firm | 2x2 | 501 | Fibroadenoma | | |
| 69 | Preeti Bange | 18 | F | 244776 | Right | superolateral | single | firm | 4x3 | 433 | Fibroadenoma | | |
| | | | | | | | | | | | | | |
| 70 | Tasmaniya Nadaf | 22 | F | 246086 | рд | Right- SM, Left- | Single | Ginna | Rt-2x1, Lt- 2x2 | 267 | Epithelial hyperplasia | | |
| 70 | Roopa | | | 246086 | B/L | IL | in each | firm Soft to | | 267 | Acute Suppurative | | |
| 71 | Ibrahimpur Mahananda | 21 | F | 251590 | Right | Central | single | firm | 3x3 | 220 | Inflammation | | |
| 72 | Vani | 38 | F | 256113 | Right | superolateral | single | firm | 3x2 | 389 | Fibroadenoma | | |
| 73 | Renuka | 35 | F | 256724 | Right | superolateral | single | firm | 2x2 | 230 | Epithelial hyperplasia | | |
| 74 | Shreyaseddy | 13 | М | 259037 | Right | Central | single | firm | 1.5x1 | 0 | Gynaecomastia | | Invasive Ca NST |
| 75 | Anasubai Hiremath | 55 | F | 259690 | Left | Superomedial | single | Hard | 3x2 | 10 | Invasive carcinoma of NST | Concordant | & invasive papillary Ca |
| | Ganesh | 20 | | 260942 | | Central | | firm | | | Gynaecomastia | Concordant | |
| 76 | | | М | | Left | | single | | 1x1 | 200 | | Concordant | Gynaecomastia |
| 77 | Pooja talawar Pallavi | 17 | F | 262268 | Right | Superolateral | single | firm | 1x1 | 321 | Fibroadenoma | | Granulomatous |
| 78 | Bijargi Sunanda | 20 | F | 262387 | Right | superolateral | single | Hard | 4x3 | 325 | Granulomatous mastitis | Concordant | mastitis |
| 79 | Irappa badiger | 40 | F | 24518 | Left | Inferolateral | single | firm | 2x3 | 482 | Epithelial hyperplasia | Discordant | Fibroadenoma |
| | | | F | 25020 | Right | Inferolateral | single | firm | 2x2 | 379 | Epithelial hyperplasia | | |
| 80 | Bhogavati chandrakanth | 19 | F | | | | | | | 0 | Invasive carcinoma | | |
| | Bhogavati chandrakanth Mahadevi | | | 270120 | Right | Central | single | Hard | | | | | |
| 81 | Bhogavati chandrakanth Mahadevi Kabade | 35 | F | 270120 | Right | Central | single | Hard | 3x3 | | Invasive carcinoma of | | |
| 81 82 | Bhogavati chandrakanth Mahadevi Kabade Neelabai Patil Suvaran | 35 84 | F F | 270975 | Right | Superomedial | single | Hard | 2x2 | 0 | Invasive carcinoma of NST | | |
| 81 82 83 | Bhogavati chandrakanth Mahadevi Kabade Neelabai Patil Suvaran mathapti Savita | 35 84 26 | F F F | 270975 272512 | Right Left | Superomedial superolateral | single | Hard firm | 2x2 2x2 | 0 511 | Invasive carcinoma of NST Fibroadenoma Suppurative | | |
| 81 82 | Bhogavati chandrakanth Mahadevi Kabade Neelabai Patil Suvaran mathapti Savita golasangi Savita | 35 84 | F F | 270975 | Right | Superomedial | single | Hard | 2x2 | 0 | Invasive carcinoma of NST Fibroadenoma | | |
| 81 82 83 | Bhogavati chandrakanth Mahadevi Kabade Neelabai Patil Suvaran mathapti Savita golasangi | 35 84 26 | F F F | 270975 272512 | Right Left | Superomedial superolateral | single | Hard firm | 2x2 2x2 | 0 511 | Invasive carcinoma of NST Fibroadenoma Suppurative | Concordant | Fibroadenoma |

| | | 1 | | r | | 1 | 1 | | | | 1 | 1 | 1 |
|-----|------------------------------|----|---|--------|-------|--------------------------------|-------------------|-------|----------------------|-----|---|------------|----------------------------|
| 87 | Soundrya Patil | 16 | F | 283784 | Left | Inferomedial | single | firm | 4x3 | 463 | Fibroadenoma | Concordant | Fibroadenoma |
| 88 | Vanishree Karade | 23 | F | 285548 | Right | superolateral | Single | firm | 3x2 | 368 | Epithelial hyperplasia | | |
| 89 | Basamma Biradar | 28 | F | 289396 | Left | Superomedial | Two | firm | L-2x2, S- 1x1 | 280 | fibroadenoma with lactational change | | |
| 90 | Mandakini Gayakwad | 38 | F | 302933 | Left | Inferomedial | Single | Hard | 2x1 | 8 | Invasive Carcinoma | | |
| 91 | Laxmi Thabad | 19 | F | 304387 | Right | Inferolateral | Single | Firm | 2x2 | 309 | Fibroadenoma | | |
| 92 | Vaishanavi Patil | 21 | F | 303561 | Left | superolateral | Single | firm | 1x1 | 411 | Fibroadenoma | | |
| 93 | Bhagyashree Indi | 28 | F | 309297 | Right | Inferolateral | single | firm | 1x1 | 502 | Epithelial hyperplasia | | |
| 94 | Laxmibai | 80 | F | 313553 | Right | 1st- Inferolat, 2nd- Supmed | Multip le (2) | Hard | 1st- 5x4, 2nd-4x3 | 30 | Papillary Neoplasm | | |
| 95 | Laxmibai Pudlik Koudi | 4 | F | 29657 | Left | 1st-supmed, 2nd- infmed | Multip le(2) | firm | 1st-4x3, 2nd- 8x3 | 0 | High grade invasive carcinoma | Concordant | Infiltrating Ductal Ca |
| 96 | Boramma | 17 | F | 31457 | Left | Superomedial | single | firm | 3x2 | 545 | Fibroadenoma | | |
| 97 | Shobha Nidoni | 26 | F | 344753 | Left | superolateral | single | firm | 1x1 | 252 | Fibroadenoma | | |
| 98 | Kamalabai Arjunagi | 45 | F | 347671 | Left | Inferolateral | Single | Firm | 2x1 | 165 | Epithelial hyperplasia | | |
| ,,, | Surekha Shivbasappa | 10 | | 511011 | Lon | Interonation | biligie | 1 | DAT. | 100 | Epinienai nyperpiasa | | Multiple cellular |
| 99 | hosamani | 21 | F | 34370 | Right | Inferolateral | single | firm | 2x2 | 410 | Fibroadenoma | Concordant | Fibroadenoma |
| 100 | Anita Pradani | 46 | F | 372140 | Left | Superomedial | single | firm | 3x2 | 339 | Fibroadenoma | Concordant | with Fibrocystic change |
| 101 | Manjawwa Badiger | 35 | F | 372324 | Right | superolateral | single | firm | 4x3 | 275 | Epithelial hyperplasia | | |
| 102 | Sangeeta Rathod | 28 | F | 373376 | Right | superolateral | single | firm | 3x2 | 221 | Epithelial hyperplasia | | |
| 103 | Arati Gouli | 23 | F | 379425 | Left | superolateral | single | firm | 1x1 | 326 | Epithelial hyperplasia | | |
| 103 | Rekha Natikar | 30 | F | 394612 | Left | superolateral | Single | soft | 3x3 | 493 | Epithelial hyperplasia | | |
| 105 | Sudharani Rajakumar | 30 | F | 396223 | Left | superolateral | single | firm | 4x3 | 391 | Fibroadenoma | | |
| 105 | Dundappa Naik | 42 | M | 396365 | B/L | Central | single in each | soft | 4x3 | 0 | Gynaecomastia | | |
| 107 | Jannathbee Jamadar | 38 | F | 397808 | Right | superolateral | Single | firm | 4x4 | 401 | Fibroadenoma | | |
| 107 | Seema | 31 | F | 400443 | Right | , î | | | 4x4 | 305 | Fibroadenoma | | |
| 108 | Chopra | 42 | F | 400443 | Right | Inferolateral Inferolateral | single | firm | 4x3 | 20 | Papillary neoplasm | | |
| 109 | Boramma Siddaram | 42 | г | 403132 | Kigin | Interolateral | single | firm | 434 | 20 | Papinary neoplasm | | |
| 110 | Wangi | 28 | F | 405133 | Right | Inferolateral | single | firm | 3x3 | 512 | Epithelial hyperplasia | | |
| 111 | Sudhabai Pramila | 34 | F | 413259 | Left | superolateral | Single | Firm | 2x2 | 560 | Fibroadenoma | | |
| 112 | Betageri | 21 | F | 422428 | Left | superolateral | single | Firm | 2x2 | 243 | Fibroadenoma | Discordant | Lactating adenoma |
| 113 | Yankawwa Jabannavar | 35 | F | 427152 | Right | superolateral | Single | Firm | 2x2 | 289 | Fibroadenoma | | |
| 114 | Reshma Lamani | 25 | F | 431106 | Left | Superomedial | Single | Firm | 3x2 | 357 | Fibroadenoma | | |
| 115 | Shankaremm a B Sajjan | 60 | F | 432136 | Left | All quadrants | Single | Firm | 8x8 | 0 | Infiltrating Ductal Carcinoma | | Terre d'en |
| 116 | Renuka Y Chalawadi | 40 | F | 433372 | Left | superolateral | single | Firm | 4x4 | 0 | Infiltrating Ductal Carcinoma | Concordant | Invasive Carcinoma NST |
| 117 | Sumitra Dalawai | 29 | F | 433733 | Right | superolateral | single | Firm | 2x2 | 309 | Fibroadenoma | | |
| 118 | Savitri Ramu Gadiwaddar | 55 | М | 41126 | Right | superolateral | single | Hard | 5x5 | 0 | Invasive carcinoma NST | Concordant | Invasive carcinoma NST |
| 110 | Padmavati shreeshail | 50 | F | 2101 | Diche | or more later and | air - 1 | Hera | 22 | 11 | Taxaaliya aanaliya | Constant | Invasive |
| 119 | meti Nagamma S | 50 | F | 2181 | Right | superolateral | single | Hard | 3x3 | 11 | Invasive carcinoma | Concordant | carcinoma NST |
| 120 | Patil Sangeeta | 50 | F | 45158 | Right | central | single | hard | 3x3 | 0 | invasive carcinoma NST | | |
| 121 | Jagadev Deshmukh | 54 | F | 4271 | Right | superolateral | Single | Hard | 6x5 | 0 | Invasive carcinoma | | . . |
| 122 | Mahadevi Anil Navi | 42 | F | 5287 | Right | superolateral | Single | Hard | 3x3 | 22 | Invasive Carcinoma | Concordant | Invasive carcinoma NST |
| 123 | Soroaja | 64 | F | 100955 | Right | superolateral | single | Hard | 4x3 | 0 | Invasive Carcinoma | | |
| 124 | Mamataz Hanif hadimani | 38 | F | 12517 | Right | all quadrants | Single | Hard | 7x5 | 0 | Infiltrating Ductal Carcinoma | | |
| 124 | nauman | 50 | 1 | 14311 | Kight | an quan ans | Single | Tiatu | 143 | 0 | Caremonia | | |
| | | | | | | | | | | | | | |