

**“PROSPECTIVE CASE-CONTROL STUDY ON
MATERNAL OPHTHALMIC ARTERY DOPPLER
VELOCIMETRY IN EVALUATION OF PRE-
ECLAMPSIA”**

By

Dr SHARANABASAVA S KULKARNI

Dissertation submitted to

BLDE (DEEMED TO BE UNIVERSITY) VIJAYAPURA

In partial fulfilment of the requirements for



MASTER OF SURGERY

OBSTETRICS AND GYNECOLOGY

Under the guidance of

Dr SHREEDEVI KORI

MBBS, MS (OBG)

ASSOCIATE PROFESSOR

DEPARTMENT OF OBSTETRICS AND GYNECOLOGY

BLDE (DEEMED TO BE UNIVERSITY)

**SHRI B M PATIL MEDICAL COLLEGE, HOSPITAL
AND RESEARCH CENTRE, VIJAYAPURA,
KARNATAKA.**

B.L.D.E. (Deemed to be University)

**SHRI B.M. PATIL MEDICAL COLLEGE HOSPITAL
AND RESEARCH CENTRE, VIJAYAPURA**

DECLARATION BY THE CANDIDATE

I hereby declare that this dissertation/thesis entitled
**“PROSPECTIVE CASE-CONTROL STUDY ON
MATERNAL OPHTHALMIC ARTERY DOPPLER
VELOCIMETRY IN EVALUATION OF PRE-
ECLAMPSIA”** is a Bonafide and genuine research work
carried out by me under the guidance of Dr.Shreedevi Kori
Associate Professor, Department of Obstetrics and
Gynaecology, B L D E (DU), Shri B M Patil Medical College
and Research Centre, Vijayapura.

I

Date:27/03/25



Place:Vijayapura

Dr SHARANABASAVA S KULKARNI

Postgraduate Resident

Department of obstetrics and gynecology

B L D E (Deemed to be University)

**Shri B M Patil medical college, Hospital and
Research centre, Vijayapura.**

B.L.D.E. (Deemed to be University)

**SHRI B.M. PATIL MEDICAL COLLEGE HOSPITAL
AND RESEARCH CENTRE, VIJAYAPURA**

CERTIFICATE BY THE GUIDE

This is to certify that the dissertation entitled “**PROSPECTIVE CASE-CONTROL STUDY ON MATERNAL OPTHALMIC ARTERY DOPPLER VELOCIMETRY IN EVALUATION OF PRE-ECLAMPSIA**” is a bonafide and genuine research work done by Dr SHARANABASAVA S KULKARNI in partial fulfilment of the requirement for the degree of Master of Surgery in Obstetrics and Gynaecology.



Date: 27/03/25

Dr. SHREEDEVI KORI

Place:

Associate Professor
Department of Obstetrics and Gynaecology
BLDE (Deemed to be University)
Shri B.M. Patil Medical College,
Hospital & Research Centre, Vijayapura

B.L.D.E. (Deemed to be University)

**SHRI B.M. PATIL MEDICAL COLLEGE HOSPITAL
AND RESEARCH CENTRE, VIJAYAPURA**

CERTIFICATE BY THE CO-GUIDE

This is to certify that the dissertation entitled “**PROSPECTIVE CASE-CONTROL STUDY ON MATERNAL OPHTHALMIC ARTERY DOPPLER VELOCIMETRY IN EVALUATION OF PRE-ECLAMPSIA**” is a bonafide and genuine research work done by Dr SHARANABASAVA S KULKARNI in partial fulfilment of the requirement for the degree of Master of Surgery in Obstetrics and Gynaecology.



Date: **27/03/25**

Dr Satish D Patil

Place:

Associate Professor

Department of Radio-Diagnosis
BLDE (Deemed to be University)
Shri B.M. Patil Medical College,
Hospital & Research Centre, Vijayapura

B.L.D.E. (Deemed to be University)

**SHRI B.M. PATIL MEDICAL COLLEGE HOSPITAL AND
RESEARCH CENTRE, VIJAYAPURA**

ENDORSEMENT BY THE HEAD OF THE DEPARTMENT

This is to certify that this dissertation titled “**PROSPECTIVE CASE-CONTROL STUDY ON MATERNAL OPHTHALMIC ARTERY DOPPLER VELOCIMETRY IN EVALUATION OF PRE-ECLAMPSIA**” is a bonafied work done by Dr SHARANABASAVA S KULKARNI, under overall guidance and supervision of Dr Shreedevi Kori, Associate Professor, Department of Obstetrics and Gynaecology, Shri B M Patil medical college and research centre, in partial fulfilment of the requirement for the degree of M.S in Obstetrics and gynaecology, examination to be held in 2025.

Date: **27/03/25**

Place: Vijayapura



Dr.(Prof.)SHAILAJARBIDRI

Professor and Head of the Department
Department of Obstetrics and Gynaecology
BLDE (Deemed to be University)
Shri B.M.Patil Medical College,Hospital
& Research Centre Vijayapura

B.L.D.E. (Deemed to be University)

**SHRI B.M. PATIL MEDICAL COLLEGE HOSPITAL
AND RESEARCH CENTRE, VIJAYAPURA**

ENDORSEMENT BY THE PRINCIPAL

This is to certify that this dissertation titled
“**PROSPECTIVE CASE-CONTROL STUDY ON MATERNAL
OPHTHALMIC ARTERY DOPPLER VELOCIMETRY IN
EVALUATION OF PRE-ECLAMPSIA**” is a bonafide work
done by **Dr SHARANABASAVA S KULKARNI**, under overall
guidance and supervision of **Prof. DR. SHREEDEVI KORI
M.D associate professor**, Department of Obstetrics and
Gynaecology, SHRI B M Patil Medical College
Hospital and Research Centre, in partial fulfilment of the
requirement for the degree of M. S. in Obstetrics and
Gynaecology, examination to be held in 2025.



Date : 27/03/25

Dr. ARAVIND V PATIL

Place: Vijayapura

BLDE(Deemed to be University)

**Shri B.M. Patil Medical College,
Hospital & Research Centre,
Vijayapura.**

B.L.D.E. (Deemed to be University)

**SHRI B.M. PATIL MEDICAL COLLEGE
HOSPITAL AND RESEARCH CENTRE,
VIJAYAPURA**

COPYRIGHT

I hereby declare that the SHRI B M Patil Medical College Hospital and Research Centre, B.L.D.E (DEEMED TO BE UNIVERSITY), Vijayapura, Karnataka, India shall have the rights to preserve, use and disseminate this dissertation/thesis in print or electronic format for academic / research purpose.

Date: 27/03/25

Place: Vijayapura



Dr SHARANABASAVA S KULKARNI

ACKNOWLEDGEMENT

It is with immense gratitude that I acknowledge the invaluable guidance and support of my distinguished mentors throughout my postgraduate studies and the preparation of this dissertation.

First and foremost, I am deeply honoured to express my profound gratitude to my guide and esteemed teacher, **Dr Shreedevi Kori, Associate Professor, Department of Obstetrics & Gynecology**, Shri. B.M. Patil Medical College, Vijayapura, whose invaluable guidance, insightful feedback, and unwavering support have been instrumental in the successful completion of this work. Her expertise and encouragement have been crucial at every stage of this research.

I extend my sincere thanks to my co-guide, **Dr. Satish D Patil Associate Professor**, Department of Radio-Diagnosis, Shri. B.M. Patil Medical College, Vijayapura, for his continuous assistance and constructive suggestions.

My heartfelt gratitude goes to **Dr. Shailaja R Bidri**, Professor and Head of the Department of Obstetrics and Gynecology, Shri. B.M. Patil Medical College, Vijayapura, for imparting her wealth of knowledge and giving her valuable guidance during my postgraduate training and in the preparation of this dissertation.

I sincerely thank my esteemed teachers, **Dr S.R Mudanur, Dr Rajasri Yaliwal, Dr Neelamma Patil, Dr Aruna M. Biradar, Dr Shobha Shiragur, Dr Preethi Malapure, Dr Basavaraj Patil, Dr Laxmi Sangolli, Dr Shilpa, Dr Ekta, Dr Amreen, and Dr Sarvada** for imparting their wisdom in every aspect and providing a stimulating academic environment. Your knowledge and dedication have inspired me greatly.

I express my gratitude to **Dr Aravind V. Patil**, Principal and Medical Superintendents, **Dr Rajesh Honnutagi and Dr Vijaykumar Kalyanappagol**, **Shri. B.M. Patil Medical College Hospital and Research Centre**, Vijayapura, for permitting me to conduct and utilize resources in completing my work. My sincere thanks to all my patients who willingly consented themselves to be a part of this study. My heartfelt thanks to all my co-post graduates and juniors for their support.

I also thank all the non-teaching staff of my department, the nursing staff, and the hospital staff for their cooperation in my study. A special word of gratitude goes to **Statistician** Shri. B.M. Patil Medical College, Vijayapura, for his patient guidance.

I thank my dearest friends **Dr. Anudeep, Dr Swati Talwade, Dr Brundha, Dr Namita, Dr Vinitra, Dr Santoshi, Dr Shalini, Dr Rakshitha** whose camaraderie and encouragement have been a source of strength and motivation. Your support and understanding during the challenging times have meant a lot to me.

I extend my hearty thanks to my family for their unrelenting support, affection, and insights. I will always be indebted to my parents **Mr.Shivareddy S Kulkarni and Mrs. Sharada S Kulkarni** for their unconditional love, patience, life lessons, and countless sacrifices. I am who I am because of you both. Thank you for giving me the confidence and strength to endure life's challenges and remain strong.

I finally bow my head in respect before The Almighty and my Alma Mater, who have protected me and shown me the right path through this gratifying task.

Date : **27/03/25**

Place:Vijayapura

Dr SHARANABASAVA S KULKARNI

SL No.	ABBREVIATION	EXPANSION
1.	PIH	PREGNANCY-INDUCED HYPERTENSION
2.	CT	COMPUTED TOMOGRAPHY
3.	MRI	MAGNETIC RESONANCE IMAGING
4.	TCD	TRANSCRANIAL DOPPLER
5.	RI	RESISTIVITY INDEX
6.	PI	PULSATILITY INDEX
7.	HELLP	(HEMOLYSIS, ELEVATED LIVER ENZYMES, AND LOW PLATELETS) SYNDROME.
8.	IUGR	INTRAUTERINE GROWTH RESTRICTION
9.	PE	PRE-ECLAMPSIA
10.	BP	BLOOD PRESSURE
11.	LMIC	LOW- AND MIDDLE-INCOME COUNTRIES

12.	LBW	LOW BIRTH WEIGHT.
13.	sFlt-1	SOLUBLE FMS-LIKE TYROSINE KINASE-1.
14.	sEng	SOLUBLE ENDOGLIN
15.	VEGF	VASCULAR ENDOTHELIAL GROWTH FACTOR
16.	PIGF	PLACENTAL GROWTH FACTOR
17.	ROS	REACTIVE OXYGEN SPECIES
18.	NO	NITRIC OXIDE
19.	TNF- α	TUMOUR NECROSIS FACTOR- ALPHA
20.	PRES	POSTERIOR REVERSIBLE ENCEPHALOPATHY SYNDROME
21.	CBF	CEREBRAL BLOOD FLOW
22.	BBB	BLOOD-BRAIN BARRIER
23.	MRA	MAGNETIC RESONANCE ANGIOGRAPHY
24.	MCA	MIDDLE CEREBRAL ARTERY
25.	PCA	POSTERIOR CEREBRAL ARTERY

26.	ICA	INTERNAL CAROTID ARTERY
27.	PSV	PEAK SYSTOLIC VELOCITY
28.	EDV	END-DIASTOLIC VELOCITY
29.	SDR	SYSTOLIC-DIASTOLIC RATIO
30.	GA	GESTATIONAL AGE
31.	MAP	MEAN ARTERIAL PRESSURE
32.	OAD	OPHTHALMIC ARTERY DOPPLER
33.	TAMAX	TIME-AVERAGED MAXIMUM VELOCITY,

ABSTRACT

BACKGROUND AND OBJECTIVE

Preeclampsia (PE) is a lethal hypertensive disorder that significantly contributes to maternal as well as fetal morbidity besides mortality, especially in low-resource settings like in India. Early diagnosis and management are crucial in preventing adverse maternal and fetal outcomes. Preeclampsia causes cerebrovascular endothelial dysfunction and impairs cerebral autoregulation due to systemic hypertension. So, monitoring cerebrovascular alterations is crucial for preventing severe neurological complications. In this study, we have used maternal ophthalmic artery Doppler (OAD) as a key tool for monitoring hemodynamic parameters and severity of the disease in preeclampsia and normotensive pregnant women

METHODOLOGY

A prospective observational case-control study took place in a medical facility that provided tertiary care from April 2023 to March 2025, including 170 pregnant women (85 preeclampsia cases and 85 normotensive controls). OAD metrics, such as pulsatility index (PI), resistivity index (RI), peak systolic velocity (PSV), and end-diastolic velocity (EDV), were measured using high-resolution ultrasound with a 7-10MHz transducer. Data were analysed using SPSS version 20, and cutoff values for determining preeclampsia severity were determined using ROC curve analysis.

RESULTS

Preeclampsia patients demonstrated significantly higher RI and PI values compared to controls ($p=0.001$). ROC analysis identified $RI > 0.72$ and a strong predictor of preeclampsia severity (sensitivity 82.3%, Specificity 79.4%). Increased ophthalmic artery Doppler indices correlated with adverse maternal and fetal consequences, including intrauterine growth restriction (IUGR) as well as preterm birth.

CONCLUSION

This prospective observational case-control study demonstrates the maternal ophthalmic artery doppler velocimetry as a valuable tool in evaluating and predicting preeclampsia in pregnancy. Increased resistance in the right ophthalmic artery and lower pulsatility suggest cerebrovascular dysfunction and impaired autoregulation in pre-eclampsia. As it serves as a promising surrogate marker for cerebrovascular dysfunction, its integration into routine obstetric evaluation may aid in early detection and risk stratification.

TABLE OF CONTENTS

<u>S.No</u>	CONTENT	Page No
1.	Introduction	17
2.	Aims and objectives	21
3.	Review of literature	61
4.	Methodology	65
5.	Results	74
6.	Discussion	97
7.	Summary	102
8.	Conclusion	106
9.	Bibliography	108
10.	Annexure	
	Consent	116
	Performa	120
	Master chart	123
	Ethical committee certificate	125

INTRODUCTION

Pre-eclampsia (P.E.) is a complex and life-threatening hypertensive disorder that affects pregnant women, typically manifesting after 20 weeks of gestation.¹ It is characterized by hypertension and multi-system involvement, which, if left untreated, can progress to eclampsia, a severe manifestation that marks the endpoint of the disease spectrum. This progression significantly contributes to maternal mortality and morbidity, especially in low-resource settings such as India, where pre-eclampsia remains a leading cause of adverse maternal and fetal outcomes. Pregnancy-induced hypertension (PIH), a hallmark of pre-eclampsia, is a critical determinant of maternal mortality, further emphasizing the urgent need for improved diagnostic and management strategies for this condition.^{1,2}

The pathophysiology of pre-eclampsia is complex and multifactorial, involving abnormal placentation, systemic inflammation, endothelial dysfunction, and immune maladaptation. One of the central theories is the incomplete remodeling of the spiral arteries in the placenta, leading to placental ischemia and the release of anti-angiogenic factors such as soluble fms-like tyrosine kinase-1 (sFlt-1) and soluble endoglin (sEng). These factors disrupt maternal endothelial homeostasis, contributing to widespread vasoconstriction, hypertension, and end-organ dysfunction.²

One of the most concerning aspects of pre-eclampsia is its neurological sequelae, which include stroke, eclampsia, and symptoms such as headache and visual disturbances. These complications are largely attributed to cerebrovascular endothelial dysfunction and impaired cerebral autoregulation caused by systemic hypertension. The ability to monitor and

assess cerebrovascular alterations in pre-eclampsia is crucial for preventing severe neurological outcomes.³ However, real-time assessment of cerebrovascular hemodynamics using advanced imaging techniques such as computed tomography (CT) and magnetic resonance imaging (MRI) is limited by logistical, financial, and safety concerns. CT imaging involves exposure to ionizing radiation, which is undesirable during pregnancy, while MRI is not only expensive but also logistically challenging to perform in acute and longitudinal scenarios in obstetric care.

Transcranial Doppler (TCD) ultrasonography offers a real-time, non-invasive alternative for assessing cerebral hemodynamics, but its utility is constrained to the evaluation of large-caliber intracranial vessels, such as the middle cerebral artery. These vessels may not adequately reflect the microvascular changes and pathological alterations occurring in pre-eclampsia.⁴ Consequently, there is a growing interest in exploring alternative vascular territories that can serve as surrogates for cerebrovascular evaluation in pre-eclampsia.

The ophthalmic artery, due to its embryological, anatomical, and functional similarities with the cerebral vasculature, presents itself as a promising candidate.⁵ Doppler ultrasonography of the ophthalmic artery has been extensively employed in non-obstetric conditions such as glaucoma, systemic atherosclerosis, multiple sclerosis, and heart failure to study vascular changes. Its non-invasive nature, affordability, and ability to provide real-time hemodynamic data make it a potentially invaluable tool for obstetric use.⁴

In pre-eclampsia, maternal ophthalmic artery Doppler velocimetry has demonstrated alterations in key hemodynamic parameters such as the resistivity index (RI) and pulsatility index (PI). These changes reflect underlying cerebrovascular dysfunction and provide insights into disease severity.⁵ Several studies have reported increased RI and PI in pre-

eclamptic women compared to normotensive pregnant women, suggesting compromised downstream perfusion and increased vascular resistance.^{4,5}

A critical advantage of ophthalmic artery Doppler over traditional cerebrovascular imaging is its ease of accessibility and potential for early diagnosis. By detecting hemodynamic alterations before clinical symptoms of severe pre-eclampsia appear, ophthalmic artery Doppler may facilitate timely interventions, reducing the risk of complications such as eclampsia, intracranial hemorrhage, and stroke.^{2,3}

Another important aspect of maternal ophthalmic artery Doppler evaluation is its ability to differentiate between mild and severe pre-eclampsia. Severe pre-eclampsia is often associated with more pronounced cerebrovascular changes, reflected in further elevated RI and PI values.⁵ By stratifying pre-eclamptic patients based on Doppler parameters, clinicians can tailor management strategies and optimize maternal and fetal outcomes.

Furthermore, ophthalmic artery Doppler has shown promise in predicting adverse maternal and neonatal outcomes. Studies have suggested that abnormal ophthalmic artery Doppler indices correlate with higher rates of maternal complications such as eclampsia, cerebrovascular accidents, and HELLP (hemolysis, elevated liver enzymes, and low platelets) syndrome.^{4,5} Similarly, fetal complications, including intrauterine growth restriction (IUGR), preterm birth, and perinatal mortality, have been linked to altered maternal ophthalmic artery Doppler findings.²

Despite its potential, the clinical application of ophthalmic artery Doppler in pre-eclampsia remains underutilized. Standardized cut-off values for Doppler parameters have not been universally established, limiting its widespread adoption in obstetric practice. Further research is needed to validate its role as a predictive tool and to integrate it into existing pre-eclampsia screening protocols.

This prospective case-control study aims to bridge this gap by evaluating maternal ophthalmic artery Doppler velocimetry as a surrogate marker for cerebrovascular hemodynamics in women with pre-eclampsia. By leveraging this point-of-care imaging modality, we seek to establish a non-invasive, cost-effective, and accessible method for assessing cerebrovascular changes, which could have far-reaching implications for the management and prognosis of pre-eclampsia.

The study will compare ophthalmic artery Doppler parameters between pre-eclamptic and normotensive pregnant women, assessing their correlation with disease severity and maternal-fetal outcomes. By identifying characteristic Doppler patterns in mild and severe pre-eclampsia, this research aims to enhance early detection and risk stratification of the condition.

Additionally, the study will explore the role of ophthalmic artery Doppler in monitoring disease progression and response to treatment. Serial Doppler measurements throughout pregnancy may provide valuable insights into the dynamic changes in cerebral hemodynamics associated with pre-eclampsia, guiding clinical decision-making and improving patient care.

Incorporating ophthalmic artery Doppler into routine obstetric evaluation could revolutionize the approach to pre-eclampsia management. Its integration alongside other established predictive markers such as uterine artery Doppler and biochemical assays may enhance the accuracy of early diagnosis and intervention.

Ultimately, this investigation not only underscores the potential of ophthalmic artery Doppler velocimetry in obstetric care but also sets the stage for its integration into routine clinical practice for the early detection and management of pre-eclampsia. By providing a non-invasive, real-time assessment of cerebrovascular changes, this modality could

significantly improve maternal and fetal outcomes, reducing the burden of pre-eclampsia-related complications worldwide.

AIMS AND OBJECTIVES

Aim:

To determine the association of maternal ophthalmic artery Doppler and hemodynamics of cerebrovasculature in pregnant women with pre-eclampsia.

Objectives:

Primary objective:

To investigate changes in the hemodynamics of cerebral vasculature by the study of maternal ophthalmic artery doppler.

Secondary objective:

- To compare ophthalmic artery doppler parameters between pre-eclamptic and normotensive patients.
- To compare blood pressure and ophthalmic artery doppler metrics in mild and severe Pre-eclampsia
- Maternal and fetal outcome.

REVIEW OF LITERATURE

Definition of pre-eclampsia

Pre-eclampsia is a pregnancy-specific multisystem disorder characterised by new-onset hypertension and proteinuria or other systemic complications occurring after 20 weeks of gestation in a previously normotensive woman.^{1,6} It is associated with significant maternal and fetal morbidity and mortality, particularly in low- and middle-income countries. Pre-eclampsia is primarily attributed to abnormal placentation, leading to widespread endothelial dysfunction, systemic inflammation, and impaired vascular autoregulation.

Classification

Pre-eclampsia is broadly classified based on severity and timing of onset:

By Severity:⁷

1. Mild Pre-Eclampsia:

- Blood pressure (BP) $\geq 140/90$ mmHg but $< 160/110$ mmHg.
- Proteinuria ≥ 300 mg in a 24-hour urine collection or protein/creatinine ratio ≥ 0.3 .
- Minimal or no systemic symptoms.

2. Severe Pre-Eclampsia:

- BP $\geq 160/110$ mmHg.
- Proteinuria ≥ 5 g in a 24-hour urine collection or significant systemic symptoms, such as persistent headache, visual disturbances, epigastric pain, or evidence of

organ dysfunction (e.g., elevated liver enzymes, thrombocytopenia, pulmonary oedema).

By Onset:⁸

1. Early-Onset Pre-Eclampsia: Occurs before 34 weeks of gestation and is associated with more severe complications and higher risks of maternal and fetal morbidity.
2. Late-Onset Pre-Eclampsia: Develops at or after 34 weeks and is often milder, with better maternal and neonatal outcomes.

Diagnostic Criteria⁹

The diagnosis of pre-eclampsia requires the presence of hypertension and one or more of the following:

1. Hypertension: Systolic BP ≥ 140 mmHg or diastolic BP ≥ 90 mmHg on at least two occasions, four hours apart, after 20 weeks of gestation.
2. Severe hypertension: Systolic BP ≥ 160 mmHg or diastolic BP ≥ 110 mmHg.
3. Proteinuria: Protein excretion ≥ 300 mg in a 24-hour urine sample, Protein/creatinine ratio ≥ 0.3 , Urine dipstick reading of $\geq +1$ (if quantitative methods are unavailable).
4. Absence of Proteinuria with End-Organ Dysfunction: In the absence of significant proteinuria, pre-eclampsia can be diagnosed if hypertension is accompanied by any of the following:
 - Hematological Abnormalities: Thrombocytopenia (platelet count $< 100,000/\mu\text{L}$).
 - Renal Dysfunction: Serum creatinine > 1.1 mg/dL or a doubling of baseline values.

- **Hepatic Dysfunction:** Elevated liver enzymes (transaminases) to twice the upper limit of normal.
- **Neurological Symptoms:** Persistent headache, visual disturbances, or seizures.
- **Pulmonary Oedema:** Evidence of respiratory compromise.

Global Epidemiology

Pre-eclampsia affects approximately 2–8% of pregnancies worldwide, representing a significant cause of maternal and perinatal morbidity and mortality.¹⁰ It accounts for nearly 10–15% of maternal deaths in low- and middle-income countries (LMICs), where limited access to healthcare and antenatal services exacerbates its impact. The prevalence is higher in LMICs due to factors such as delayed diagnosis, poor nutritional status, and inadequate medical interventions, highlighting its role as a pressing global health concern.¹¹

Maternal Impact

Pre-eclampsia is a leading cause of maternal mortality globally, particularly in resource-poor settings. Complications such as eclampsia, HELLP syndrome, renal failure, and cerebrovascular accidents contribute to significant morbidity and mortality. Women who survive severe pre-eclampsia face long-term health risks, including chronic hypertension and cardiovascular diseases, making it a condition with both acute and chronic health implications.¹²

Fetal and Neonatal Impact

Pre-eclampsia is a major cause of adverse fetal outcomes, including fetal growth restriction (FGR), preterm birth, and perinatal death. Neonates born to pre-eclamptic mothers are more likely to suffer from low birth weight (LBW) and complications such as respiratory

distress syndrome and neonatal sepsis. Placental insufficiency due to pre-eclampsia also has long-term developmental consequences for children, further emphasizing the need for effective prevention and management strategies.¹³⁻¹⁵

Pre-Eclampsia in India

India bears a disproportionately high burden of pre-eclampsia, with an estimated prevalence of 8–10% of pregnancies.¹⁶ The condition is a leading cause of maternal deaths in India, contributing to nearly 20% of maternal mortality in some regions.¹⁷ Adverse fetal outcomes, including stillbirths and neonatal deaths, are common, primarily due to placental insufficiency and preterm deliveries.¹⁵ Socioeconomic disparities, inadequate antenatal care, and high rates of nutritional deficiencies contribute significantly to the burden of pre-eclampsia in the country.¹⁸

A study conducted by Shandilya & Rani (2023) found a prevalence of 6.2% among 500 pregnant women, reflecting a moderate occurrence within the population under investigation.¹⁹ In contrast, Tandur et al. (2024) reported a significantly higher prevalence of 15.67% in a sample of 583 women, suggesting that certain groups may be at a greater risk.²⁰ Furthermore, the National Family Health Survey, as noted by Das et al. (2024), indicated a prevalence of 3.6% for pre-eclampsia or eclampsia among a much larger cohort of 190,797 women, providing a broader national perspective on the condition's occurrence.²¹

Contributing Risk Factors in India

Several risk factors amplify the burden of pre-eclampsia in India. Early marriage and adolescent pregnancies increase the risk of hypertensive disorders during pregnancy. Poor

maternal nutrition, including widespread anemia and deficiencies in calcium and folate, further predispose women to pre-eclampsia. Additionally, inadequate healthcare access and delayed recognition of symptoms in rural and underserved areas exacerbate adverse maternal and fetal outcomes.¹⁸

Relevance in existing literature:

Several risk factors contribute to the development of pre-eclampsia in India, including obesity, inadequate dietary intake, and lack of iron and folic acid supplementation (Shandilya & Rani, 2023; Das et al., 2024).^{19,21} Obesity, in particular, has been identified as a significant risk factor due to its association with metabolic disturbances and increased systemic blood pressure, both of which can exacerbate the condition. Additionally, primigravida status (first-time pregnancies) and lower socioeconomic status also increase the likelihood of developing pre-eclampsia, as these women often face barriers to accessing proper antenatal care and healthcare services (Chauhan & Patel, 2023).²²

The impact of pre-eclampsia on maternal and fetal health is considerable. Common fetal complications include low birth weight and preterm birth. For example, Shandilya & Rani (2023) found that nearly 48.4% of infants born to mothers with pre-eclampsia had low birth weight.¹⁹ These complications often result in long-term health risks for the newborn, including developmental delays and chronic health conditions. Moreover, maternal complications, such as eclampsia and HELLP syndrome, can have severe consequences, including maternal mortality in extreme cases (Chauhan & Patel, 2023).²² This emphasizes the critical importance of early detection and timely management to mitigate the risks associated with pre-eclampsia.

Pathophysiology of Pre-Eclampsia

Pre-eclampsia is a complex, multisystem disorder characterised by hypertension and end-organ damage during pregnancy. Its pathophysiology is rooted in abnormal placental development and widespread endothelial dysfunction, which result in systemic inflammation, oxidative stress, and impaired vascular regulation.

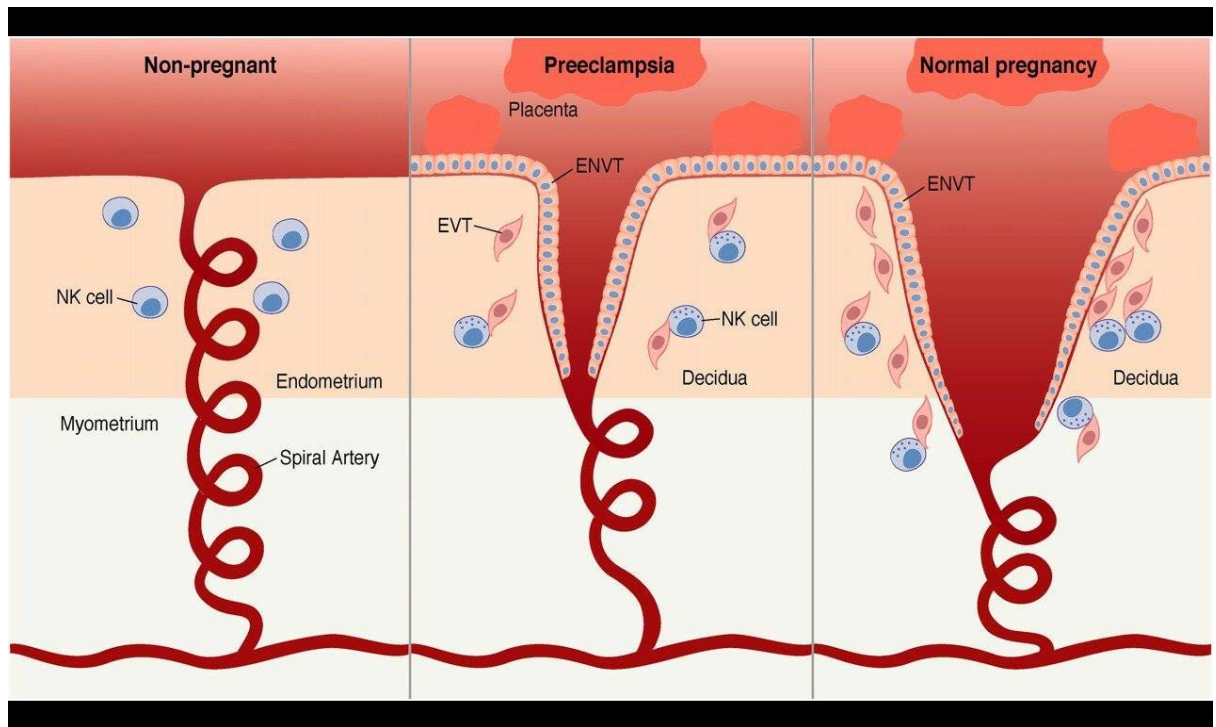

Figure 1: Pathophysiology of pre-eclampsia

Impaired Placental Development

The initial trigger for pre-eclampsia lies in abnormal placentation during early pregnancy. Normal placental development involves the invasion of trophoblasts into the maternal spiral arteries, transforming them into low-resistance, high-capacity vessels capable of supporting the growing fetus. In pre-eclampsia, this transformation is incomplete, leading to shallow trophoblast invasion and the persistence of high-resistance spiral arteries.

As a result, placental perfusion is compromised, causing ischemia and hypoxia. The ischemic placenta releases anti-angiogenic factors such as soluble fms-like tyrosine kinase-1 (sFlt-1) and soluble endoglin (sEng) into the maternal circulation. These factors disrupt the balance of angiogenic and anti-angiogenic signals, particularly vascular endothelial growth factor (VEGF) and placental growth factor (PlGF), which are essential for maintaining vascular health.^{23,24}

Endothelial Dysfunction

Endothelial dysfunction is central to the pathophysiology of pre-eclampsia and is driven by placental-derived factors and systemic inflammation. The imbalance of angiogenic signals causes widespread damage to the maternal vascular endothelium, leading to increased vascular permeability, reduced vasodilation, and pro-thrombotic tendencies.²³⁻²⁵ Key mechanisms of endothelial dysfunction include:

- **Oxidative Stress:** Hypoxia and reperfusion injury in the placenta generate reactive oxygen species (ROS), which damage endothelial cells and exacerbate inflammation.
- **Reduced Nitric Oxide (NO) Bioavailability:** NO, a critical vasodilator, is diminished due to oxidative stress and the antagonistic effects of sFlt-1. This contributes to systemic vasoconstriction and hypertension.
- **Inflammatory Activation:** Systemic inflammation triggered by abnormal placentation increases circulating cytokines, such as tumour necrosis factor-alpha (TNF- α) and interleukins, further impairing endothelial function.

Systemic Effects

- **Hypertension:** Due to vasoconstriction and increased vascular resistance.

- Proteinuria: Resulting from endothelial damage in the renal glomeruli and increased vascular permeability.
- Organ Damage: Endothelial dysfunction and microvascular injury affect multiple organs, including the brain (cerebral oedema, seizures), liver (elevated enzymes, haemorrhage), and lungs (pulmonary oedema).

Role of Angiogenic Imbalance

The disrupted balance of pro-angiogenic (VEGF, PlGF) and anti-angiogenic factors (sFlt-1, sEng) not only causes endothelial damage but also contributes to placental insufficiency. This imbalance is a hallmark of pre-eclampsia and serves as a potential biomarker for early detection and monitoring of the disease.²⁵

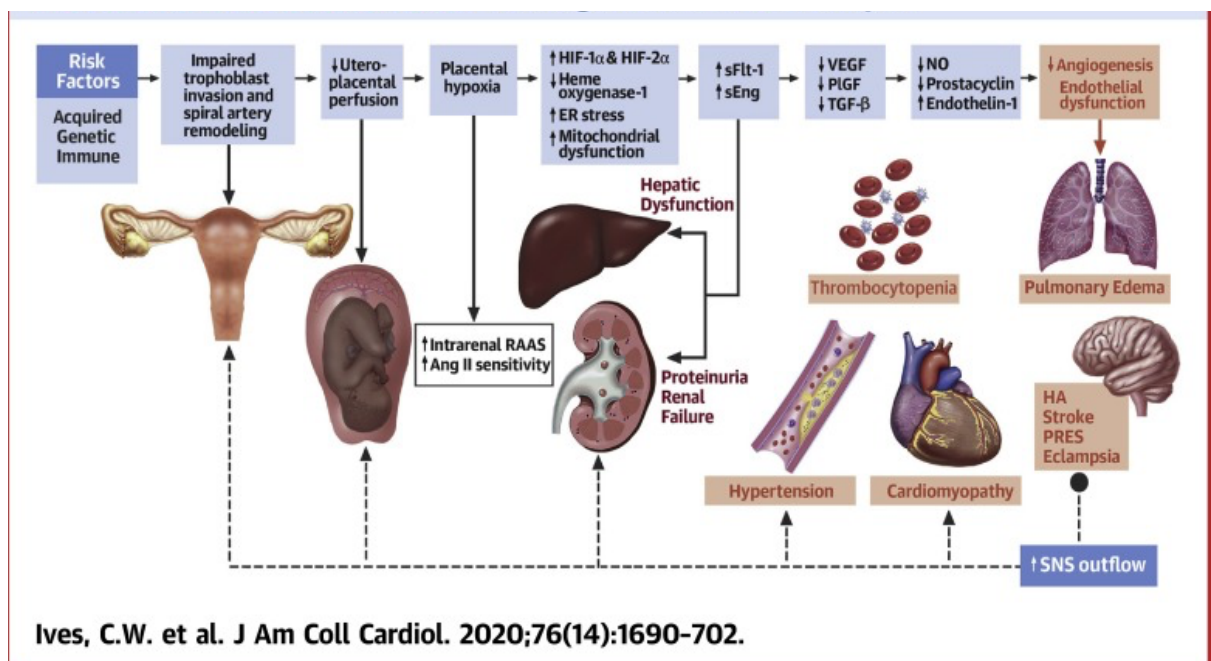

Figure 2: Pathogenesis of pre-eclampsia

Maternal Neurological Complications in Pre-Eclampsia:

Pre-eclampsia is associated with a range of neurological complications that significantly contribute to maternal morbidity and mortality. These complications arise from severe hypertension, endothelial dysfunction, and impaired cerebrovascular autoregulation. The most common neurological sequelae include stroke, eclampsia, and visual disturbances, each with distinct mechanisms and clinical implications.²⁶

Stroke

Stroke is a severe and life-threatening complication of pre-eclampsia, resulting from the interplay of hypertension, endothelial dysfunction, and coagulopathy. It can manifest as ischemic or haemorrhagic stroke, with haemorrhagic strokes being more common in the context of severe hypertension. Impaired cerebral autoregulation leads to excessive perfusion pressure, causing vascular rupture and intracranial haemorrhage. Additionally, hypercoagulability associated with pre-eclampsia predisposes women to thrombotic events, increasing the risk of ischemic stroke.²⁷

Neurological symptoms such as severe headache, altered mental status, focal neurological deficits, or seizures often precede stroke. Rapid diagnosis and management are essential to prevent irreversible damage and reduce maternal mortality.

Eclampsia

Eclampsia is a defining neurological complication of pre-eclampsia, characterised by the onset of generalised tonic-clonic seizures in a woman with pre-eclampsia. The pathophysiology involves cerebral oedema, hyperperfusion, and endothelial dysfunction

leading to disruption of the blood-brain barrier. These changes result in cortical irritation and seizure activity.

Eclampsia remains a leading cause of maternal death globally, particularly in low-resource settings where delayed diagnosis and inadequate management are common. Seizures can lead to additional complications, including aspiration pneumonia, hypoxia, and brain injury, necessitating prompt treatment with magnesium sulphate and blood pressure control.

Visual Disturbances

Visual disturbances are frequent but often underreported neurological sequelae of pre-eclampsia. They result from hypertensive changes affecting the retinal and occipital vasculature.²⁸ Common visual symptoms include:

- Blurred Vision: Due to retinal oedema or ischemia.
- Scotomas (Blind Spots): Resulting from retinal involvement or posterior cortical dysfunction.
- Photopsia (Flashes of Light): Caused by retinal irritation or vascular abnormalities.
- Cortical Blindness: A rare but reversible complication due to posterior reversible encephalopathy syndrome (PRES). PRES is characterised by vasogenic oedema affecting the posterior cerebral hemispheres and is closely linked to hypertensive crises.

Pathophysiological Basis

The neurological sequelae in pre-eclampsia share a common pathological basis rooted in cerebrovascular endothelial dysfunction. Severe hypertension leads to dysregulation of

cerebral blood flow, increased permeability of the blood-brain barrier, and subsequent vasogenic oedema or haemorrhage. Additionally, systemic inflammation and oxidative stress further exacerbate vascular and neuronal damage.^{26,29}

Pre-eclampsia's neurological complications stem from the pathological interplay between systemic hypertension, impaired cerebral autoregulation, and cerebrovascular dysfunction. These interlinked processes disrupt normal cerebrovascular physiology, leading to significant maternal morbidity.²⁹

Systemic Hypertension

Systemic hypertension is a hallmark of pre-eclampsia and a primary contributor to cerebrovascular dysfunction. In normal physiology, cerebral autoregulation maintains consistent cerebral blood flow (CBF) across a range of blood pressures by modulating cerebrovascular resistance. However, in pre-eclampsia, chronic hypertension disrupts this mechanism, pushing the limits of autoregulatory capacity and predisposing the brain to both hyperperfusion and hypoperfusion.

Cerebral Autoregulation in Pre-Eclampsia³⁰

Cerebral autoregulation is the process by which small resistance arteries adjust vascular tone to sustain adequate CBF, despite fluctuations in systemic blood pressure. In pre-eclampsia, severe or rapidly escalating hypertension overwhelms this system, leading to:

- **Hyperperfusion:** When blood pressure exceeds the upper limit of autoregulation, excessive cerebral blood flow causes endothelial damage, increased vascular permeability, and vasogenic oedema.
- **Hypoperfusion:** Conversely, if vascular tone fails to maintain adequate perfusion, focal ischemia and infarction may occur.

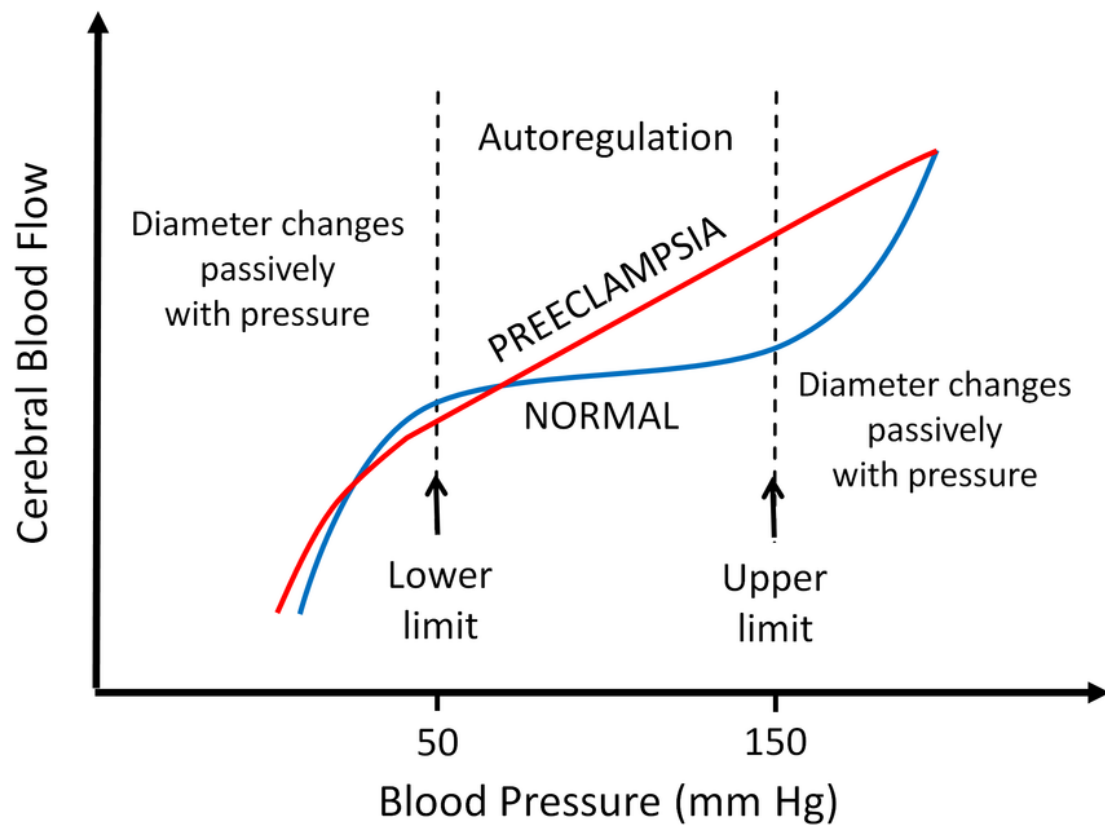

Figure 3: Cerebral Blood Flow curve in Normal and Pre-eclampsia conditions

Cerebrovascular Dysfunction

The disruption of cerebral autoregulation in pre-eclampsia results in significant cerebrovascular dysfunction, which manifests as endothelial damage, blood-brain barrier (BBB) disruption, and vasogenic oedema.^{31,32}

- **Endothelial Dysfunction:** Endothelial cells in the cerebral vasculature are particularly sensitive to oxidative stress, inflammation, and the imbalance of angiogenic factors seen in pre-eclampsia. This dysfunction reduces the production of nitric oxide (NO), a critical vasodilator, further impairing cerebrovascular tone.

- **Blood-Brain Barrier Disruption:** The breakdown of the BBB allows plasma proteins and fluid to leak into the interstitial space, exacerbating cerebral oedema. This contributes to symptoms such as headache, visual disturbances, and seizures.
- **Vasogenic Oedema and Posterior Reversible Encephalopathy Syndrome (PRES):** Impaired autoregulation and hyperperfusion are key drivers of PRES, a condition characterised by reversible vasogenic oedema, particularly in the posterior cerebral regions. PRES is closely associated with hypertensive crises in pre-eclampsia and can present with seizures, altered mental status, and cortical blindness.
- **Ischemia and Infarction:** Chronic cerebrovascular dysfunction, compounded by hypercoagulability, increases the risk of ischemic strokes in pre-eclampsia. Small vessel occlusions and large-vessel thrombotic events are common in severe cases.

History of imaging techniques for pre-eclampsia

The history of imaging techniques in pre-eclampsia traces a path from the early use of basic clinical observation to the more sophisticated and specialized imaging technologies employed today. Pre-eclampsia, as a pregnancy-related hypertensive disorder, has long been a subject of concern due to its potentially severe complications for both the mother and fetus.

Early Clinical Observations and Monitoring

Historically, the diagnosis of pre-eclampsia was primarily based on clinical symptoms, including hypertension and proteinuria, with limited use of imaging. Physicians relied heavily on physical exams and laboratory tests to identify pre-eclampsia and its complications. The first clinical descriptions of pre-eclampsia date back to the 19th century, and while the disease was recognized, diagnostic techniques were rudimentary. Early

management focused largely on symptom control and general observation, without any advanced imaging technologies.

The Emergence of Ultrasonography

The introduction of ultrasonography in the 1950s revolutionized the ability to visualize internal structures during pregnancy, including the assessment of the fetus and maternal organs. Initially, ultrasonography was primarily used for fetal monitoring, with a focus on assessing fetal growth, position, and gestational age. However, as research progressed, the use of Doppler ultrasonography began to gain attention for its potential in evaluating maternal hemodynamics. Doppler studies, which measure the velocity of blood flow in various vessels, were later adapted to assess uterine and placental blood flow, offering valuable information about the vascular changes that occur in pre-eclampsia.^{33,34}

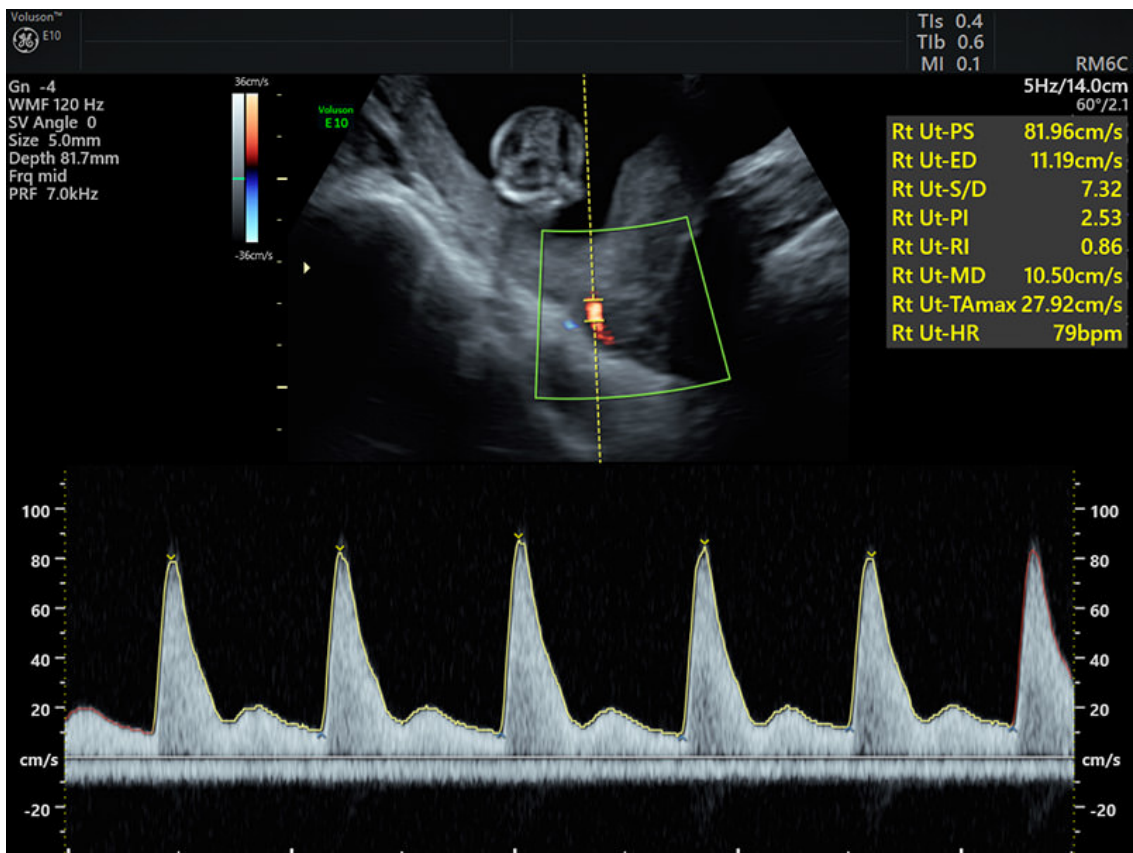

Figure 4: Pre-eclampsia screening by Ultrasound

Doppler Ultrasonography and Early Vascular Assessments

By the 1980s and 1990s, Doppler ultrasonography became a more integral part of managing high-risk pregnancies. The technique was increasingly used to assess maternal vascular changes in pre-eclampsia, particularly the resistance to blood flow in uterine and placental arteries. Studies demonstrated that Doppler indices such as the resistance index (RI) and pulsatility index (PI) could help identify abnormal placental blood flow, a key characteristic of pre-eclampsia. As Doppler ultrasonography proved effective in predicting adverse pregnancy outcomes, its use expanded to monitoring maternal blood flow and early identification of pre-eclampsia in at-risk populations.³³

Advances in Cerebrovascular Imaging

As the understanding of the neurological complications of pre-eclampsia grew, there was increasing interest in using imaging techniques to assess the cerebrovascular system. Pre-eclampsia is known to impact cerebral circulation, often leading to conditions such as stroke, visual disturbances, and eclampsia. Traditional imaging methods like computed tomography (CT) and magnetic resonance imaging (MRI) were initially employed to evaluate cerebral changes in pre-eclampsia; however, the limitations of these techniques in pregnant women became apparent. CT scans involve ionizing radiation, which is contraindicated during pregnancy, and MRI, while safer, requires specialized equipment and is not easily accessible for real-time monitoring.³⁵⁻³⁷

The Advent of Transcranial Doppler (TCD)

In the 1990s and early 2000s, the development of transcranial Doppler (TCD) ultrasonography provided a new approach to monitoring cerebral hemodynamics in pre-eclampsia. TCD allows for the real-time assessment of blood flow in the large intracranial arteries, offering insights into the cerebrovascular changes associated with pre-eclampsia.

However, TCD is limited in its ability to assess smaller vessels and detect subtle cerebrovascular alterations that might occur in the early stages of pre-eclampsia. Despite these limitations, TCD continues to be a valuable tool in the assessment of cerebrovascular complications in pre-eclampsia.³⁸

Ophthalmic Artery Doppler: A New Frontier

In recent years, ophthalmic artery Doppler studies have emerged as a promising alternative for assessing cerebral hemodynamics in pre-eclampsia. The ophthalmic artery shares embryological, anatomical, and functional similarities with the cerebral vasculature, making it an ideal candidate for evaluating cerebrovascular changes associated with pre-eclampsia. Doppler ultrasonography of the ophthalmic artery allows for a non-invasive, real-time assessment of blood flow, reflecting systemic hemodynamics that may be indicative of pre-eclampsia-related cerebrovascular alterations.³⁹

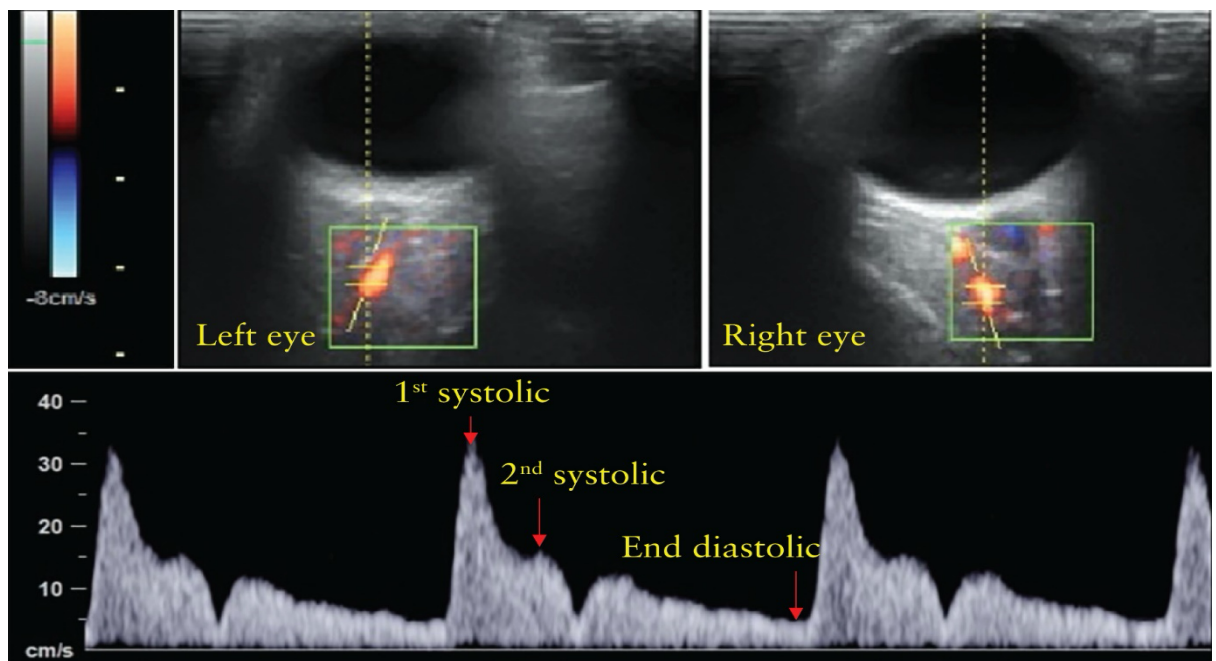

Figure 5: Ultrasound images of left and right orbits with color flow demonstration of left and right ophthalmic arteries. At the bottom is flow velocity waveform from ophthalmic artery obtained by pulsed-wave Doppler, showing first and second peaks of systolic velocity and end-diastolic velocity

Current Trends and Future Directions

Today, imaging techniques such as Doppler ultrasonography, including ophthalmic artery Doppler studies, are considered essential tools in the management of pre-eclampsia. These non-invasive, real-time assessments have enhanced early detection and monitoring capabilities, allowing healthcare providers to identify and manage pre-eclampsia more effectively. As technology continues to evolve, there is growing interest in integrating more advanced imaging techniques, including three-dimensional (3D) Doppler ultrasound and more portable imaging devices, to improve accessibility and accuracy in diagnosing and monitoring pre-eclampsia. The continued refinement of imaging modalities, particularly point-of-care technologies, promises to further enhance the management of pre-eclampsia and improve maternal and fetal outcomes in the future.³³

Utilisation of Computed Tomography (CT) in Cerebrovascular Assessment

CT is a widely accessible imaging technique that provides rapid results, making it particularly useful in emergency situations where time is of the essence. In pre-eclampsia, CT is often employed to quickly assess for acute neurological events such as intracranial haemorrhage, stroke, or brain infarctions. When stroke is suspected, CT can detect early signs of ischemic changes, although it is less sensitive in the detection of smaller, early infarcts compared to MRI. However, its rapid acquisition time makes CT an invaluable tool in the acute assessment of neurological emergencies, where decisions must be made quickly.³⁵

Advantages of CT in Acute Settings

One of the primary advantages of CT is its ability to rapidly evaluate patients in critical or emergency situations. In pre-eclampsia, when patients may present with severe neurological symptoms like headache, visual changes, or seizures, CT can be used as an initial diagnostic tool. The fast nature of the scan—often completed within minutes—enables clinicians to rule out intracranial bleeding and assess the presence of large infarctions. This speed is particularly crucial when immediate interventions, such as the administration of antihypertensive drugs or the initiation of magnesium sulfate therapy, are required to prevent further cerebral damage. Furthermore, CT is effective in identifying conditions like intraventricular or subarachnoid haemorrhage, which can have life-threatening consequences in the context of severe pre-eclampsia.^{35,36}

Limitations of CT in Pregnant Women

While CT is highly effective for rapid assessment, its use in pregnant women is limited due to concerns about ionising radiation. Although modern CT scanners utilise low-dose radiation protocols, exposure to X-rays remains a potential risk to the developing fetus, especially in the early stages of pregnancy when organogenesis is occurring. In non-urgent cases, the potential risks of radiation exposure often outweigh the benefits of CT scanning, particularly when the imaging is not immediately necessary for life-saving interventions. Additionally, while CT is excellent at identifying gross structural abnormalities, such as haemorrhage or large infarctions, it is less sensitive than MRI for detecting more subtle changes, such as vasogenic oedema or small infarcts. This limitation makes CT less effective in detecting certain pre-eclampsia-related complications like posterior reversible encephalopathy syndrome (PRES).^{35,36}



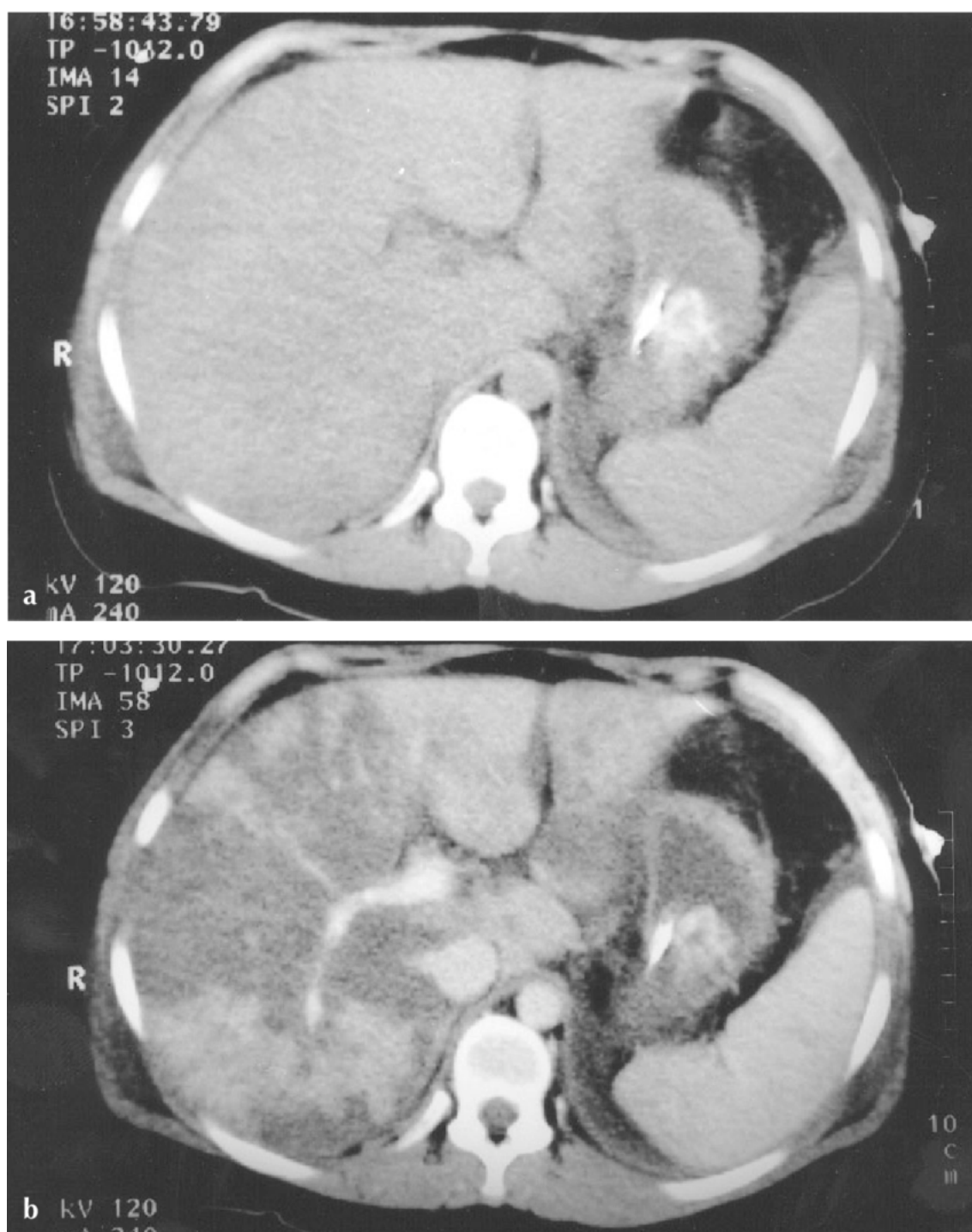

Figure 6: Pre (a) and post (b) contrast CT images of a woman with pre-eclampsia

Magnetic Resonance Imaging (MRI): An Advanced Tool for Cerebrovascular Changes

MRI is a non-invasive imaging modality that uses strong magnetic fields and radiofrequency waves to create detailed images of the brain and vasculature. MRI is particularly valuable in the evaluation of pre-eclampsia-related neurological changes because it offers superior soft tissue resolution compared to CT. It can detect subtle changes in brain tissue, such as microvascular injury, ischemia, and oedema, which may not be visible on CT scans. The high sensitivity of MRI to fluid changes makes it an excellent tool for identifying vasogenic oedema—a hallmark of posterior reversible encephalopathy syndrome (PRES), which is commonly seen in pre-eclampsia. The ability to perform multiple imaging sequences, such as diffusion-weighted imaging (DWI), T2-weighted imaging, and fluid-attenuated inversion recovery (FLAIR), enhances MRI's ability to detect both acute and chronic cerebral changes in pre-eclampsia.^{36,37}

MRI Sequences for Detailed Brain Evaluation

In pre-eclampsia, MRI sequences like DWI are particularly useful in the early detection of ischemic changes. DWI is highly sensitive to the movement of water molecules in the brain and can detect early signs of infarction within minutes to hours of onset, long before any permanent damage occurs. This allows for early therapeutic interventions, such as the use of thrombolytics or surgery, which can significantly improve patient outcomes. T2-weighted imaging and FLAIR are other important sequences that can identify vasogenic oedema, which is often seen in PRES, a condition characterised by swelling in the posterior regions of the brain. FLAIR imaging is especially useful in detecting subtle areas of oedema or small infarcts that may be missed with other imaging modalities. Additionally, magnetic resonance angiography (MRA) can be used to evaluate the cerebral vasculature, helping to

identify abnormalities such as arterial stenosis or malformations, which may increase the risk of stroke in pre-eclampsia.

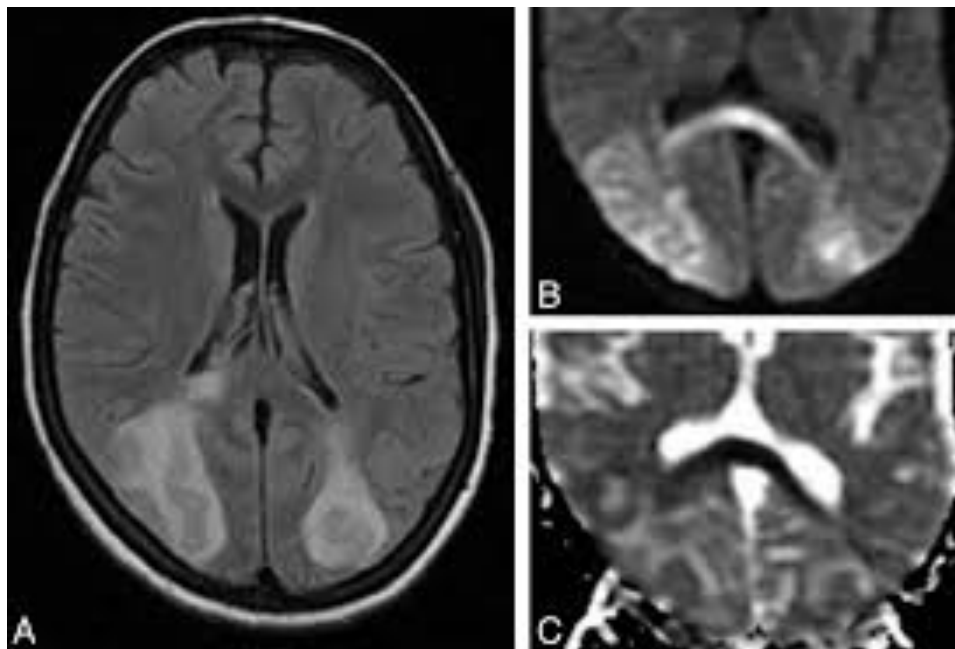

Figure 7: MRI of eclamptic encephalopathy

Limitations of MRI in Pregnant Populations

Despite its advantages, MRI also presents some limitations, particularly when used in pregnant patients. One of the primary concerns is the use of gadolinium-based contrast agents, which are often required for enhanced vascular imaging. Gadolinium agents can cross the placenta and accumulate in fetal tissues, potentially posing risks to fetal development. As a result, their use during pregnancy is generally avoided unless absolutely necessary, and even then, only in cases where the benefits of enhanced imaging outweigh the risks.

Additionally, MRI requires patients to remain still for extended periods, typically 30–60 minutes, which may not be feasible for pregnant women with severe pre-eclampsia who may be in pain or discomfort. Furthermore, MRI machines are not as widely available as CT

scanners, particularly in low-resource settings, making access to MRI limited in certain regions.^{36,37}

MRI's Role in Long-Term Monitoring of Cerebrovascular Health

One of the key advantages of MRI over CT is its ability to assess long-term changes in cerebral health. In women with pre-eclampsia, ongoing monitoring of the brain's vascular and structural changes can be crucial for preventing long-term neurological complications. MRI is highly effective in detecting chronic changes such as cerebral atrophy, white matter lesions, and microvascular damage, which may not be apparent in the acute phase of pre-eclampsia but could have long-lasting effects on cognitive function and neurological health. Additionally, because MRI does not rely on ionising radiation, it can be used repeatedly for longitudinal monitoring, providing clinicians with a more comprehensive understanding of a patient's cerebrovascular health over time.^{36,37}

Ophthalmic Artery Anatomy and Function⁴⁰

The ophthalmic artery is a major branch of the internal carotid artery (ICA) that supplies blood to the eye and its surrounding structures, including the optic nerve, retina, and extraocular muscles. Interestingly, the ophthalmic artery has significant embryological and anatomical parallels with the cerebral vasculature, which has important implications for its use in evaluating cerebral hemodynamics, particularly in the context of disorders like pre-eclampsia.

During fetal development, the ophthalmic artery and cerebral vasculature share a common origin from the internal carotid artery, which is one of the main suppliers of blood to the brain. Early in embryogenesis, the carotid artery gives rise to several branches that develop into the major cerebral arteries, including the ophthalmic artery. This shared origin is

fundamental to the close anatomical and functional relationship between the ophthalmic and cerebral circulations. As both systems evolve, the ophthalmic artery continues to supply blood to the eye, while the cerebral arteries, including the middle cerebral artery (MCA) and posterior cerebral artery (PCA), extend into the brain.

In terms of anatomical location, the ophthalmic artery branches off the internal carotid artery just before it enters the cranial cavity. This positioning places the ophthalmic artery in close proximity to the cerebral vessels, reinforcing their functional interdependence. The ophthalmic artery then passes through the optic canal and enters the orbit, where it gives rise to several branches that supply the retina, optic nerve, and other structures involved in vision. Notably, the ophthalmic artery's blood flow characteristics—such as its resistance and velocity—mirror those of larger cerebral arteries, which is why it has been considered an indicator of cerebral hemodynamics in certain clinical contexts.

Embryologically, the ophthalmic artery's developmental pathway is tightly connected to the brain's vasculature. Both the ophthalmic artery and the cerebral arteries form from a common vascular plexus that develops during the early stages of embryogenesis. This vascular plexus eventually differentiates into the internal carotid artery and its branches, including the ophthalmic artery and the major cerebral arteries that supply the brain. Because of this shared embryological origin, both systems share similar physiological characteristics, including how they respond to changes in systemic blood pressure and blood flow dynamics. This similarity makes the ophthalmic artery an important marker for monitoring cerebral perfusion in various clinical conditions, including pre-eclampsia.

The anatomical parallels between the ophthalmic and cerebral vasculature extend to the regulatory mechanisms that control blood flow. For instance, both systems are influenced by similar neurovascular regulation, including factors such as autoregulation, vascular tone,

and response to sympathetic and parasympathetic nervous system stimuli. These common regulatory mechanisms mean that alterations in the hemodynamics of the ophthalmic artery can reflect changes in the cerebral vasculature, which is particularly useful when assessing cerebral complications associated with conditions like pre-eclampsia.

Functional Relevance of the Ophthalmic Artery in Reflecting Cerebrovascular

Hemodynamics

The functional relevance of the ophthalmic artery in reflecting cerebrovascular hemodynamics is rooted in its anatomical and physiological connections with the cerebral circulatory system. As a branch of the internal carotid artery (ICA), the ophthalmic artery shares a direct vascular pathway with the cerebral arteries, notably the middle cerebral artery (MCA) and other large-caliber vessels that supply the brain. This proximity allows the ophthalmic artery to serve as an indirect yet valuable indicator of cerebral blood flow dynamics, particularly in cases where real-time cerebrovascular monitoring is crucial.⁴¹

One of the key aspects of cerebrovascular hemodynamics is cerebral autoregulation, which ensures stable blood flow to the brain despite fluctuations in systemic blood pressure. When systemic blood pressure increases or decreases, cerebral blood vessels adapt by constricting or dilating, maintaining consistent perfusion pressure. The ophthalmic artery, given its embryological and anatomical similarities to the cerebral vasculature, responds to these changes in blood pressure in much the same way as larger cerebral arteries. This shared autoregulatory behaviour makes the ophthalmic artery a sensitive marker for detecting disruptions in cerebral blood flow, particularly in pathological conditions such as pre-eclampsia, where cerebrovascular autoregulation is often impaired.³⁰

In pre-eclampsia, endothelial dysfunction and abnormal placental development lead to systemic hypertension, which can compromise cerebral autoregulation and affect the hemodynamics of both cerebral and ophthalmic circulations. The ophthalmic artery's blood flow velocity, resistance index (RI), and pulsatility index (PI) have been found to correlate with changes in cerebral blood flow in pre-eclamptic patients. For instance, in cases where systemic hypertension leads to increased resistance in the vasculature, the ophthalmic artery may exhibit higher resistance and lower diastolic flow, which reflects impaired cerebral perfusion. These changes in the ophthalmic artery are indicative of similar alterations in the cerebral vasculature, making it a reliable proxy for evaluating cerebrovascular dysfunction.³³

The use of Doppler ultrasonography to measure blood flow in the ophthalmic artery offers a real-time, non-invasive method for monitoring these hemodynamic changes. Doppler indices such as the RI and PI in the ophthalmic artery can provide insights into the degree of vascular resistance and blood flow patterns. Elevated PI and RI values in the ophthalmic artery have been shown to correlate with poor cerebral perfusion, which is a hallmark of pre-eclampsia.³³

Moreover, the ophthalmic artery's functional relevance extends beyond just the assessment of blood flow velocity. The artery is also sensitive to changes in vascular tone and elasticity, which are often altered in pre-eclampsia and other hypertensive disorders of pregnancy. Impaired endothelial function, commonly seen in pre-eclampsia, leads to increased arterial stiffness and reduced capacity for vasodilation. These changes can affect both the cerebral and ophthalmic circulations, leading to abnormal hemodynamic readings in the ophthalmic artery.³⁵

In addition to its role in evaluating blood flow, the ophthalmic artery provides insights into systemic vascular health due to its shared embryological origin with the cerebral

circulation. Changes in the hemodynamics of the ophthalmic artery are often indicative of broader systemic alterations, such as increased arterial resistance or reduced compliance, which can affect both the brain and other organs. This is particularly important in conditions like pre-eclampsia, where systemic hypertension can lead to widespread vascular changes. Thus, monitoring the ophthalmic artery can offer a broader understanding of maternal cardiovascular function, complementing other diagnostic approaches like blood pressure measurements and fetal monitoring.

The ophthalmic artery also offers advantages over traditional cerebrovascular imaging techniques, such as CT and MRI, in that it is easily accessible and can be evaluated in real-time at the point of care. This makes it a practical tool for monitoring cerebrovascular health in pregnant women, especially in settings where advanced imaging modalities may be unavailable or impractical. Additionally, ophthalmic artery Doppler ultrasonography does not carry the risks associated with ionizing radiation (as seen with CT) or the logistical challenges of MRI, making it a safer and more feasible option for pregnant patients.

Principles of Doppler Ultrasonography and Its Application in Maternal-Fetal Medicine

Doppler ultrasonography is a non-invasive imaging technique that uses the Doppler effect to assess blood flow and vascular resistance within the body. It works by emitting high-frequency sound waves through tissues, which are reflected back to the transducer by moving red blood cells. The frequency shift in the returned sound waves—caused by the motion of these blood cells—is measured and analysed to determine the velocity and direction of blood flow. The principle of Doppler ultrasonography is based on the shift in frequency of the ultrasound waves as they reflect off moving objects, in this case, red blood cells in the bloodstream. This frequency shift provides valuable information about the speed of blood

flow, the presence of obstructions or stenosis, and the overall hemodynamic characteristics of the circulatory system.^{33,42-44}

In obstetrics, Doppler ultrasonography plays a critical role in evaluating both maternal and fetal health. It is particularly useful in monitoring the blood flow within the uteroplacental and fetal circulations. By measuring the velocity and resistance in the blood vessels of the uterus, placenta, and umbilical cord, Doppler ultrasonography helps assess placental perfusion, fetal well-being, and the risk of pregnancy complications such as pre-eclampsia, intrauterine growth restriction (IUGR), and fetal distress. In the context of maternal health, Doppler ultrasonography also provides insight into the maternal vasculature, allowing for the detection of conditions such as gestational hypertension and pre-eclampsia, both of which can have significant impacts on maternal and fetal outcomes.⁴⁴

One of the primary applications of Doppler ultrasonography in maternal-fetal medicine is the assessment of uteroplacental blood flow. The placental circulation is critical for providing oxygen and nutrients to the fetus, and any compromise in blood flow to the placenta can result in adverse outcomes. Doppler studies of the uterine arteries, for example, can help identify abnormal flow patterns indicative of placental insufficiency, a condition that is commonly associated with pre-eclampsia and IUGR. Abnormal Doppler findings in the uterine arteries, such as increased pulsatility index or absent or reversed end-diastolic flow, are markers of impaired placental perfusion and can guide clinical decision-making regarding the management of high-risk pregnancies.^{43,44}

Similarly, Doppler ultrasonography of the umbilical artery is a powerful tool for evaluating fetal well-being. The umbilical artery Doppler waveform is an important indicator of fetal oxygenation, and abnormal waveforms, such as an increased resistance or absent end-diastolic flow, can indicate fetal distress or hypoxia. Such findings prompt early interventions

to prevent further complications and improve neonatal outcomes. Doppler ultrasonography is also used to assess the middle cerebral artery (MCA) in cases where there is concern about fetal anemia or other conditions that may affect the fetal circulation, as the MCA is one of the primary arteries supplying blood to the fetal brain.

In addition to its use in fetal evaluation, Doppler ultrasonography is invaluable for monitoring maternal vascular health, particularly in cases of hypertensive disorders such as pre-eclampsia. The measurement of blood flow velocity and resistance in maternal vessels, including the uterine arteries and ophthalmic artery, allows for the early detection of vascular changes associated with pre-eclampsia, such as increased vascular resistance and impaired blood flow.

The utility of Doppler ultrasonography extends beyond its ability to detect abnormal blood flow. It can also be used to monitor the progression of disease and the effectiveness of treatment. For example, in patients with pre-eclampsia, repeated Doppler studies can track changes in uterine and umbilical artery flow, providing valuable information about the condition's evolution. Similarly, in cases of IUGR, Doppler monitoring can assess the response to interventions such as corticosteroids or changes in maternal blood pressure, helping clinicians determine the best course of action to optimise fetal health.⁴³

A significant advantage of Doppler ultrasonography is its ability to provide real-time, dynamic information about blood flow. This is particularly beneficial in high-risk obstetric situations where timely decisions are crucial. Doppler imaging can be performed at the point of care, without the need for invasive procedures or complex equipment, making it a convenient and accessible tool for routine monitoring and emergency situations alike.⁴⁴ Furthermore, Doppler ultrasonography does not involve ionizing radiation, making it a safer

alternative to techniques like CT or X-ray, especially when monitoring pregnant women and their fetuses.

Parameters Assessed in Doppler Velocimetry⁴²

Doppler velocimetry involves the measurement of various parameters that provide crucial information about blood flow and vascular resistance. These parameters are especially useful in evaluating maternal and fetal circulatory health, particularly in high-risk pregnancies.

- Peak Systolic Velocity (PSV): This refers to the highest blood flow velocity achieved during the systolic phase of the cardiac cycle, when the heart pumps blood into the arteries. PSV is an important indicator of the degree of arterial stenosis or resistance. In obstetrics, assessing the PSV in arteries like the umbilical artery or uterine arteries can provide insight into placental and fetal perfusion. An increased PSV can be indicative of reduced compliance or increased vascular resistance in the blood vessels, which may signal conditions like pre-eclampsia or intrauterine growth restriction (IUGR).
- End-Diastolic Velocity (EDV): EDV measures the blood flow velocity during the diastolic phase of the cardiac cycle, after the heart has relaxed and filled with blood. In healthy pregnancies, there is often a noticeable amount of blood flow during diastole in the umbilical artery, indicating good placental perfusion. In pathological conditions such as pre-eclampsia, the EDV may decrease or even reverse, suggesting impaired placental perfusion and potential fetal distress. The absence or reversal of EDV is a key sign of compromised fetal oxygenation and is associated with poor outcomes in pregnancies affected by hypertension.

- Resistive Index (RI): The RI is a measure of the resistance to blood flow within a vessel and is calculated as the difference between the peak systolic velocity and the end-diastolic velocity, divided by the peak systolic velocity. A higher RI indicates increased vascular resistance, which can be seen in conditions like pre-eclampsia, where there is endothelial dysfunction and altered vascular tone. A normal RI suggests low resistance to blood flow, typical of healthy, well-perfused vessels. An elevated RI in the uterine arteries, for instance, is often associated with placental insufficiency and can signal the risk of pre-eclampsia, IUGR, or fetal hypoxia.
- Pulsatility Index (PI): The PI is similar to the RI but is a more general measure of blood flow pulsatility within a given artery. The PI is calculated by measuring the difference between the peak systolic velocity and the end-diastolic velocity and dividing it by the mean velocity. Higher PI values are indicative of increased vascular resistance and can be associated with reduced perfusion, while lower PI values suggest improved or normal blood flow dynamics. In obstetrics, abnormal PI values in the uterine or umbilical arteries can be early indicators of complications like pre-eclampsia, preterm labor, or fetal growth restriction.
- Systolic-Diastolic Ratio (SDR): The SDR compares the peak systolic velocity to the end-diastolic velocity and is another measure used to assess blood flow resistance. An increased SDR can indicate high resistance in the placental or uterine vasculature, while a lower ratio typically reflects a more favourable blood flow profile. This parameter is often used in conjunction with RI and PI to gain a comprehensive understanding of maternal and fetal circulatory health.

Advantages of Doppler Ultrasonography in Point-of-Care Assessments

Doppler ultrasonography offers several significant advantages as a point-of-care diagnostic tool, particularly in obstetrics. Its ability to provide real-time, dynamic information about blood flow and vascular resistance makes it indispensable in monitoring both maternal and fetal health during pregnancy.

- Non-invasive and Safe: Unlike other imaging techniques such as CT or MRI, Doppler ultrasonography is non-invasive and does not involve the use of ionizing radiation. This makes it particularly safe for use in pregnant women, who are at risk of fetal exposure to harmful radiation. The safety profile of Doppler ultrasonography is one of the reasons it is widely used in obstetrics for routine and emergency monitoring of both maternal and fetal circulations.
- Real-Time Monitoring: One of the most significant advantages of Doppler ultrasonography is its ability to provide real-time data about blood flow dynamics. This is crucial in high-risk pregnancies where timely decisions need to be made to ensure maternal and fetal health. Clinicians can immediately assess changes in blood flow patterns, making it possible to respond rapidly to any abnormalities or concerns, such as reduced placental perfusion or fetal hypoxia.
- Accessibility: Doppler ultrasonography can be performed in a wide range of clinical settings, including outpatient clinics, labor and delivery units, and emergency rooms. Its portability and ease of use make it accessible for point-of-care assessments, enabling healthcare providers to conduct quick evaluations without the need for specialized imaging equipment or complicated procedures. This is particularly beneficial in resource-limited settings or when rapid evaluation is needed.
- No Need for Contrast Agents: Unlike some other imaging techniques, Doppler ultrasonography does not require contrast agents, which can sometimes carry risks of

allergic reactions or complications, especially in pregnant women. This further contributes to its safety and feasibility as a diagnostic tool in obstetrics.

- Cost-Effectiveness: Doppler ultrasonography is generally more cost-effective than other imaging modalities such as MRI or CT. Given its ability to provide accurate, real-time information without the need for expensive equipment or contrast agents, Doppler ultrasonography is a more affordable option for monitoring maternal and fetal health, especially in resource-limited settings.
- Versatility: Doppler ultrasonography can be used to assess a variety of blood vessels in both the mother and fetus. It is commonly used to evaluate the umbilical artery, uterine arteries, middle cerebral artery, and ophthalmic artery, among others. This versatility allows clinicians to obtain a comprehensive view of maternal and fetal circulatory health, aiding in the diagnosis of various pregnancy complications such as pre-eclampsia, intrauterine growth restriction (IUGR), and fetal distress.
- Timely Intervention: The real-time nature of Doppler ultrasonography allows for the early detection of abnormal blood flow patterns, which can be crucial in preventing serious complications such as pre-eclampsia-related stroke, eclampsia, or fetal hypoxia. By providing immediate feedback, Doppler ultrasonography enables healthcare providers to initiate timely interventions, such as blood pressure management, corticosteroid administration, or early delivery, to improve maternal and fetal outcomes.

Use of Ophthalmic Artery Doppler in Non-Obstetric Conditions

Ophthalmic artery Doppler studies have long been utilised in a variety of non-obstetric conditions due to their ability to provide valuable insights into cerebrovascular health and systemic circulatory dynamics. The ophthalmic artery, which supplies blood to the eye and parts of the brain, serves as a critical vessel for assessing hemodynamics that reflect the broader cerebral vasculature. Doppler ultrasonography of the ophthalmic artery provides an effective, non-invasive means of assessing blood flow and resistance, making it a useful diagnostic tool in numerous systemic and ocular disorders.⁴⁵

- ✓ **Glaucoma:** One of the most established uses of ophthalmic artery Doppler is in the management of glaucoma, a condition characterised by elevated intraocular pressure and potential damage to the optic nerve. Abnormal blood flow in the ophthalmic artery can contribute to the pathophysiology of glaucoma, as impaired perfusion may exacerbate optic nerve damage. Doppler studies can assess the resistive index (RI) and pulsatility index (PI) in the ophthalmic artery, providing an indication of vascular insufficiency that may compromise optic nerve health. Research has shown that patients with glaucoma often exhibit higher RI values, suggesting increased vascular resistance in the ophthalmic artery, which is linked to impaired ocular blood flow and greater susceptibility to optic nerve damage. Thus, ophthalmic artery Doppler studies offer a valuable tool for evaluating the vascular health of patients with glaucoma, aiding in both diagnosis and monitoring of disease progression.
- ✓ **Systemic Atherosclerosis:** The ophthalmic artery is also an important vessel for assessing systemic atherosclerosis, a condition in which the arteries become narrowed and hardened due to plaque buildup. Atherosclerosis can lead to diminished blood flow and vascular resistance, which in turn can increase the risk of cardiovascular events such as stroke. Ophthalmic artery Doppler studies can provide early indications of atherosclerotic

changes in the vasculature by measuring alterations in flow velocity, pulsatility, and resistance within the artery. For example, increased RI or PI values in the ophthalmic artery may suggest the presence of systemic atherosclerosis, as these changes reflect increased vascular resistance due to plaque formation or endothelial dysfunction. As a result, ophthalmic artery Doppler studies can serve as an adjunctive tool in the assessment of patients at risk for cardiovascular diseases and cerebrovascular events, helping to identify individuals who may require further diagnostic evaluation or therapeutic intervention.

- ✓ Heart Failure: In patients with heart failure, the heart's ability to pump blood effectively is compromised, leading to reduced perfusion of various organs, including the eyes and brain. The ophthalmic artery, being a major supplier of blood to the eye and related cerebral structures, can be affected by the reduced cardiac output seen in heart failure. Doppler studies of the ophthalmic artery have been used to assess the impact of heart failure on ocular and cerebral circulation. In heart failure, ophthalmic artery Doppler studies typically reveal increased resistance to blood flow, as evidenced by elevated RI and PI values. These changes reflect the systemic reduction in perfusion pressure and altered hemodynamics, which are characteristic of heart failure. By providing early indicators of circulatory impairment, ophthalmic artery Doppler studies can help clinicians assess the extent of cardiovascular dysfunction and monitor treatment response in patients with heart failure.
- ✓ Cerebrovascular Disorders: Ophthalmic artery Doppler ultrasonography has also been used in the evaluation of cerebrovascular disorders, such as transient ischemic attacks (TIAs), stroke, and cerebral aneurysms. Given the embryological and anatomical similarities between the ophthalmic artery and the cerebral vasculature, Doppler measurements in the ophthalmic artery can provide valuable information about

cerebrovascular health. For instance, reduced blood flow or increased vascular resistance in the ophthalmic artery may indicate impaired cerebral perfusion, which is a risk factor for stroke and other cerebrovascular events. Doppler studies of the ophthalmic artery, therefore, serve as an adjunct to other imaging techniques, such as CT or MRI, in the assessment of patients with suspected cerebrovascular diseases. By identifying early signs of vascular dysfunction, ophthalmic artery Doppler studies can aid in the early detection of cerebrovascular diseases, facilitating timely intervention and improving patient outcomes.

Existing studies on ophthalmic artery Doppler in pre-eclampsia and related conditions:

Predictive and Diagnostic Value

Resistivity and Pulsatility Indices: Both the resistivity index (RI) and pulsatility index (PI) have been shown to effectively distinguish between mild and severe forms of PE, offering high sensitivity and specificity. A study conducted in a rural South Indian population highlighted the resistivity index and peak ratio as particularly effective for early detection of PE (Shetty et al., 2024).⁴⁶ These indices have proven to be reliable in identifying abnormal hemodynamics associated with PE, which can assist in early diagnosis and intervention.

Peak Systolic Velocity (PSV) Ratio: The PSV ratio, when combined with other biomarkers, provides an effective prediction of PE, particularly when assessed between 35 and 37 weeks of gestation. This approach has demonstrated a high detection rate for PE, often identifying the condition within three weeks of the assessment (Mansukhani et al., 2024).⁴⁷ By incorporating the PSV ratio alongside other clinical indicators, healthcare providers can enhance the accuracy of PE prediction and improve patient outcomes.

According to a study by Selima et al., Ophthalmic artery PI had a sensitivity of 89.7% and specificity of 75.12% at a cutoff value < 1.76 in predicting pre-eclampsia. Also, ophthalmic artery RI had a sensitivity of 80.2% and specificity of 74.9% at a cutoff value < 0.77 in predicting pre-eclampsia. The peak Ratio (PR) of the ophthalmic artery had a sensitivity of 77.3% and a specificity of 65.8% at a cutoff value > 0.59 in predicting pre-eclampsia. In addition, 2nd systolic peak (P2) ophthalmic artery had a sensitivity of 91.7% and specificity of 61.7% at a cutoff value > 20.1 in prophesying pre-eclampsia.⁴⁸

Correlation with Blood Pressure

- ✓ Mean Arterial Pressure (MAP): Changes in ophthalmic artery Doppler indices, such as a decrease in resistivity and pulsatility indices, have been shown to correlate with rising blood pressure in patients with PE. This suggests that ophthalmic artery Doppler parameters can serve as early indicators of PE before clinical symptoms, such as hypertension and proteinuria, fully develop (Singh, 2024).⁴⁹ The ability to detect these early hemodynamic changes can enable timely intervention and monitoring in high-risk pregnancies.

Meta-Analysis Findings

- ✓ Diagnostic Performance: A systematic review and meta-analysis examining the diagnostic performance of ophthalmic artery Doppler in PE found that the peak ratio (PR) and the second systolic velocity peak (P2) were the most reliable parameters for PE detection. These indices demonstrated high sensitivity and specificity, outperforming other Doppler indices like the resistance index (RI) and pulsatility index (PI) in terms of diagnostic accuracy (Roever et al., 2023). This meta-analysis highlights the growing body of evidence supporting the use of ophthalmic artery Doppler as a valuable tool in the clinical management of PE.⁵⁰

Correlation Between Doppler Parameters and Disease Severity in Pre-Eclampsia

Doppler ultrasonography has become a valuable tool in assessing the severity of pre-eclampsia (PE) and its potential complications. Doppler parameters, which include indices such as the resistivity index (RI), pulsatility index (PI), peak systolic velocity (PSV), and the presence or absence of end-diastolic flow (EDV), provide insight into the systemic and uteroplacental hemodynamics that are altered in PE. These parameters reflect the degree of vascular resistance and impaired perfusion in critical organs such as the placenta, kidneys, and brain, which are directly affected by the pathophysiology of PE. A correlation between these Doppler parameters and the severity of PE has been established, making Doppler ultrasonography an essential tool for predicting maternal and fetal outcomes.

Resistivity Index (RI) and Pulsatility Index (PI)

Both the resistivity index (RI) and pulsatility index (PI) are commonly used to evaluate vascular resistance in various arteries, including the uterine, umbilical, and ophthalmic arteries. In PE, elevated values of RI and PI indicate increased vascular resistance, which reflects the impaired ability of blood vessels to dilate and maintain optimal blood flow. Studies have demonstrated that higher RI and PI values in the uterine and umbilical arteries are associated with more severe forms of PE, particularly in cases with fetal growth restriction (FGR), placental insufficiency, and adverse pregnancy outcomes.⁴³

In the ophthalmic artery, increased RI and PI values have been linked to the severity of maternal hypertension and endothelial dysfunction in PE. These indices reflect changes in the cerebral vasculature, which are crucial for understanding the neurological complications associated with PE, such as visual disturbances and eclampsia. Elevated RI and PI in the ophthalmic artery correlate with more severe hypertension and are predictive of a higher risk of complications such as stroke or seizure.

Peak Systolic Velocity (PSV) and Disease Progression

The peak systolic velocity (PSV) is another important Doppler parameter that reflects the speed at which blood flows through a particular vessel. In PE, changes in PSV can indicate the degree of circulatory impairment and the presence of vascular resistance. A decrease in PSV, particularly in the uterine arteries, is often seen in the early stages of PE and is associated with reduced placental perfusion. On the other hand, an increase in PSV, especially when combined with other abnormal Doppler findings, may suggest more severe vascular changes and a higher risk of maternal and fetal complications.

When used in conjunction with other Doppler indices, the PSV can provide valuable insights into the progression of PE. For example, a low PSV combined with elevated RI or PI in the uterine or umbilical arteries may indicate placental insufficiency, which is often seen in severe PE cases. Similarly, in the ophthalmic artery, elevated PSV can indicate increased blood flow to the brain as a compensatory mechanism in response to impaired cerebral perfusion due to hypertension. However, persistent elevated PSV in the context of rising blood pressure may signal a more severe form of PE, warranting closer monitoring and more aggressive interventions.⁴⁵

End-Diastolic Flow (EDV) and Its Role in Predicting Severity

The presence or absence of end-diastolic flow (EDV) in the Doppler assessment of various arteries is another critical parameter in evaluating disease severity in PE. In normal pregnancies, the umbilical artery typically exhibits continuous EDV throughout the cardiac cycle. However, in PE, particularly in cases with severe hypertension or placental insufficiency, the umbilical artery may show absent or reversed EDV, which is associated with higher vascular resistance and impaired placental perfusion. This absence of EDV has

been correlated with an increased risk of fetal compromise, including intrauterine growth restriction (IUGR), preterm birth, and stillbirth.

Similarly, in the ophthalmic artery, the presence of EDV is an important indicator of cerebrovascular function. The absence of EDV in the ophthalmic artery can indicate severe impairment in cerebral perfusion, which is commonly observed in pre-eclamptic women with significant endothelial dysfunction and elevated blood pressure. The absence or reduction of EDV in the ophthalmic artery may also serve as a marker for more severe forms of PE, such as those with neurological complications like eclampsia or visual disturbances.

Combined Doppler Indices for Severity Prediction

To enhance the diagnostic and prognostic value of Doppler ultrasonography in pre-eclampsia, many studies have combined multiple Doppler parameters to assess disease severity more accurately. A composite index that includes RI, PI, PSV, and EDV has been shown to improve the ability to predict adverse maternal and fetal outcomes. For instance, a combination of high RI and PI values in the uterine arteries, along with absent EDV in the umbilical artery, is strongly associated with the development of severe PE and fetal compromise.³³ Similarly, combining Doppler measurements of the ophthalmic artery with uterine and umbilical artery Doppler can offer a more comprehensive assessment of the severity of PE and the associated risks for maternal and fetal health.

Prognostic Value of Doppler Parameters

Several studies have demonstrated the prognostic value of Doppler parameters in PE. Elevated RI and PI, particularly in the uterine and ophthalmic arteries, have been shown to correlate with poor maternal outcomes, including the risk of eclampsia, stroke, and organ damage. In addition, abnormal Doppler findings in the umbilical artery, such as absent or reversed EDV, are predictive of adverse fetal outcomes, including intrauterine growth

restriction (IUGR), preterm birth, and stillbirth. Monitoring these parameters during pregnancy allows for early identification of high-risk cases and facilitates timely interventions to reduce complications.

Studies from literature evaluating the maternal ophthalmic doppler velocimetry in pre-eclampsia:

1. Barbosa AS et al. (2010)² investigated the association between ophthalmic artery resistive index (OARI) and clinical evidence of posterior reversible encephalopathy syndrome (PRES) in 112 patients with severe pre-eclampsia. PRES, characterized by headache and blurred vision, is linked to cerebral autoregulation impairment. Among the patients, 46 (41%) exhibited clinical evidence of PRES. These patients had significantly lower OARI ($P < 0.0001$), higher mean blood pressure at admission ($P < 0.0001$), greater blood pressure elevation after the first trimester ($P < 0.0001$), and increased lactate dehydrogenase levels ($P < 0.0001$). Receiver operating characteristic (ROC) analysis showed an area under the curve (AUC) of 0.810 ± 0.039 (95% CI: 0.742–0.895; $P < 0.0001$), indicating strong predictive value. An OARI threshold of < 0.56 was associated with a 12.67-fold higher risk of PRES ($P < 0.0001$). The study concluded that OARI is a valuable biomarker for identifying PRES in severe pre-eclamptic patients, highlighting its potential for early detection and risk stratification.
2. Olatunji RB et al. (2015)¹ conducted a study to evaluate hemodynamic changes in the ophthalmic artery using Doppler ultrasound in 42 pre-eclamptic women and 41 healthy pregnant controls at the University College Hospital, Ibadan. They measured key Doppler parameters, including peak systolic velocity, peak diastolic velocity, end diastolic velocity, pulsatility index, and peak ratio using transorbital triplex ultrasound

with a 7–10 MHz multifrequency linear transducer. Their findings showed that the resistivity index, pulsatility index, and peak systolic velocity were significantly lower in pre-eclamptic patients, whereas peak diastolic velocity, end diastolic velocity, and peak ratio were significantly higher. Receiver operating characteristic (ROC) analysis revealed that the resistivity index (sensitivity 75%, specificity 77.8%) could distinguish mild from severe PE, while the peak ratio (sensitivity 90.5%, specificity 81.3%) was highly accurate in detecting PE. The study concluded that ophthalmic artery Doppler (OAD) ultrasound can serve as a valuable tool for monitoring disease progression in pre-eclamptic women and detecting early hemodynamic alterations in high-risk pregnancies, potentially preventing severe cerebral complications.

3. Kane SC et al. (2017)⁴ highlight that pre-eclampsia, affecting 3–4% of pregnancies globally, is a major cause of maternal mortality, accounting for 12% of such deaths. Fatal complications include intracranial hemorrhage, eclampsia, hepatic rupture, and acute pulmonary edema. Neurological complications contribute significantly to both maternal mortality and long-term morbidity. These include visual impairment, stroke-related neurological deficits, and cognitive impairment later in life. The study underscores the severe short- and long-term consequences of pre-eclampsia, particularly its neurological impact.
4. Sarno M et al. (2020)³ conducted a prospective observational study to assess the predictive value of maternal ophthalmic artery Doppler at 35–37 weeks' gestation for pre-eclampsia (PE) development. A total of 2,287 pregnancies were analyzed, with 60 (2.6%) developing PE, including 19 (0.8%) within three weeks of assessment. Ophthalmic artery Doppler parameters, including peak systolic velocity (PSV) ratio, were measured in both eyes. The detection rate (DR) of PE using maternal factors alone was 25%, which improved to 50% ($P=0.005$) when the PSV ratio was included.

For PE within three weeks, DR increased from 31.6% to 57.9%. Other Doppler indices did not significantly enhance prediction. PSV ratio measurements showed strong repeatability within the same eye ($r > 0.8$) but lower correlation between eyes ($r \approx 0.69$). The best predictive accuracy was achieved using the average of one measurement from each eye. The study concluded that ophthalmic artery PSV ratio at 35–37 weeks can effectively predict PE risk, particularly for cases occurring within three weeks.

5. Meneses VFS de C in 2020 established that ophthalmic artery (OA) Doppler velocimetry is an effective tool for diagnosing pre-eclampsia (PE). Key parameters, particularly the second peak systolic velocity (P2) and peak ratio (PR), demonstrated superior diagnostic performance. Cutoff values of $P2 \geq 21.5$ cm/s and $PR \geq 0.70$ yielded high sensitivity and specificity, with the combination of both parameters achieving the best diagnostic accuracy. Thus, OA Doppler sonography serves as a valuable complementary imaging examination in PE evaluation.⁵¹
6. Melo D et al. (2023)⁵ conducted a meta-analysis to assess the accuracy of ophthalmic artery Doppler (OAD) parameters in diagnosing pre-eclampsia (PE). The study included eight studies with 1,425 pregnant women, stratifying results into mild, severe, early, and late PE. Key OAD parameters analyzed were peak systolic velocity (PSV), end-diastolic velocity (EDV), second systolic velocity peak (P2), resistance index (RI), pulsatility index (PI), and peak ratio (PR). PR and P2 demonstrated the best diagnostic performance, with PR showing an area under the summary receiver operating characteristic curve (AUsROC) of 0.885, 84% sensitivity, and 92% specificity, while P2 had an AUsROC of 0.926, 85% sensitivity, and 88% specificity. RI, PI, and EDV also performed well but had lower AUsROC values of 0.833, 0.794, and 0.772, respectively. PR and P2 exhibited the lowest false-positive rates, making

them the most reliable indicators. The study confirmed that OAD is a valuable complementary tool for diagnosing PE, especially in severe cases.

7. Adlakha E et al in 2024⁵² stated that Maternal ophthalmic artery Doppler parameters, particularly the peak systolic velocity (PSV2) and PSV ratio, are significant predictors of pre-eclampsia (PE) development. In the study, PSV2 and PSV ratio were higher in PE cases, with sensitivities of 83.3% and specificities of 58.3% and 61.7%, respectively. Combining these parameters with uterine artery pulsatility index and mean arterial pressure enhanced predictive accuracy, achieving a maximum accuracy of 97.6%. Thus, ophthalmic artery Doppler is a promising tool for PE evaluation.
8. A study by Singh MB et al in 2024 evaluated maternal ophthalmic artery Doppler indices as potential early indicators of preeclampsia. It found that changes in resistivity and pulsatility indices correlated with rising mean arterial blood pressure (MAP) before clinical symptoms appeared. Specifically, a mean PSV ratio of 0.55 or above indicated a MAP of 100 mmHg or higher. These findings suggest that ophthalmic artery Doppler measurements could be useful for early detection of preeclampsia, warranting further research with larger sample sizes.⁴⁸
9. Shetty S et al (2024) evaluated maternal ophthalmic artery Doppler velocimetry as a diagnostic tool for preeclampsia (PE). It found significant differences in Doppler parameters, such as mean peak systolic velocity, pulsatility index, and resistivity index, between preeclamptic cases and controls ($p < 0.001$). Notably, the resistivity index and peak ratio effectively distinguished between mild and severe PE. The findings suggest that ophthalmic artery Doppler is a valuable, non-invasive method for early detection of hemodynamic changes associated with preeclampsia in high-risk pregnancies.⁴⁹

10. Elitsa H et al (2024) found that the ophthalmic ratio was significantly higher in high-risk patients compared to low-risk women ($p = 0.000$). Additionally, there was a notable relationship between PSV2/PSV1 and gestational age at birth in women with PE. Incorporating this Doppler measurement as a screening tool in Bulgaria could enhance early detection, risk stratification, and improve maternal and fetal health outcomes.⁵³

MATERIALS AND METHODS

Study design: Prospective case-control study

Source of Data:

Pre-eclamptic patients were recruited from the antenatal clinic and labour ward, where the diagnosis of pre-eclampsia was confirmed by elevated blood pressure (BP) and proteinuria. The control subjects were normotensive pregnant patients, also seen in the antenatal clinic at the Department of Obstetrics & Gynaecology at B L D E (DEEMED TO BE UNIVERSITY) Shri B M Patil medical college, hospital and research centre, Vijayapura, Karnataka, India.

Study Period:

The study was conducted from April 2023 to March 2025.

Method of Data Collection:

Data collection followed stringent inclusion and exclusion criteria to ensure the reliability of the results.

Inclusion Criteria

- **Cases (Pre-eclampsia patients):** Pregnant women more than 28 weeks period of gestation who met the following criteria:
 - Elevated BP $\geq 140/90$ mmHg on two measurements taken six hours apart.
 - Proteinuria >300 mg in a 24-hour urine sample or at least 1+ on a dipstick random urine test.
- **Controls (Normotensive patients):** Pregnant women more than 28 weeks period of gestation who met the following criteria:
 - Normal BP $<140/90$ mmHg on at least two separate antenatal visits, spaced 2-4 weeks apart.

- No proteinuria (1+) on dipstick random urine testing.

Exclusion Criteria

- History of diabetes or chronic hypertension.
- History of smoking, alcohol abuse, or drug abuse.
- History of ocular disease.
- Patients on medication for hypertension or corticosteroids.
- Vasculitis or other vascular disorders that might have affected Doppler measurements.

Sample Size

- **Pre-eclampsia patients:** 85
- **Normotensive patients:** 85
- **Total sample size:** 170

Sample Size Calculation

The sample size was calculated based on an anticipated mean $\pm$ SD of the Right Ophthalmic Artery Doppler Velocity (PDV) in pre-eclampsia patients of 22.56 ± 7.13 and in normotensive patients of 19.06 ± 6.82 (1). A minimum of 85 participants per group (total sample size of 170) was required to achieve a study power of 90% and a significance level of 5% (two-tailed) to detect a true difference in means between the two groups.

- **Level of significance:** 95%
- **Power of the study:** 90%
- **Clinically significant difference (d):** Difference between two parameters
- **SD (Standard deviation):** Common standard deviation

Statistical Analysis

- The data were entered into Microsoft Excel, and statistical analysis was performed using the Statistical Package for the Social Sciences (SPSS) version 20.
- Results were presented as mean $\pm$ SD, counts, percentages, and diagrams.
- For normally distributed continuous variables between two groups, the Independent t-test was used. For non-normally distributed variables, the Mann-Whitney U test was applied.
- Categorical variables were compared between the two groups using the Chi-square test.
- The Receiver Operating Characteristic (ROC) curve was used to determine the cutoff value of relevant ophthalmic artery Doppler parameters.
- A p-value of <0.05 was considered statistically significant, and all statistical tests were performed in two-tailed mode.

METHODOLOGY

The study was initially submitted for clearance to the institutional review board. Informed consent was obtained from all patients prior to the procedure. Pre-eclamptic patients who met the inclusion criteria and provided consent were recruited as cases, while normotensive pregnant women who gave their consent served as controls. Each participant was assigned a unique study number. The control group and case group were matched for maternal age, gestational age (G.A.), and parity. Gestational age was determined using fetal head circumference measured between 19–24 weeks or crown–rump length at 11–13 weeks. In cases where this was not possible, G.A. was calculated based on the most recent menstrual cycle and confirmed by an obstetric ultrasound performed prior to the study.

Blood pressure (BP) measurements were taken with the patient at rest using a DIAMOND mercury sphygmomanometer. The systolic and diastolic BP were recorded based on the first and fifth Korotkoff sounds, respectively. The mean arterial pressure (M.A.P.) was then calculated using the formula: $M.A.P. = 1/3 (\text{systolic BP}) + 2/3 (\text{diastolic BP})$. All participants provided urine samples, which were tested for proteinuria using MISSION URINALYSIS REAGENT STRIPS.



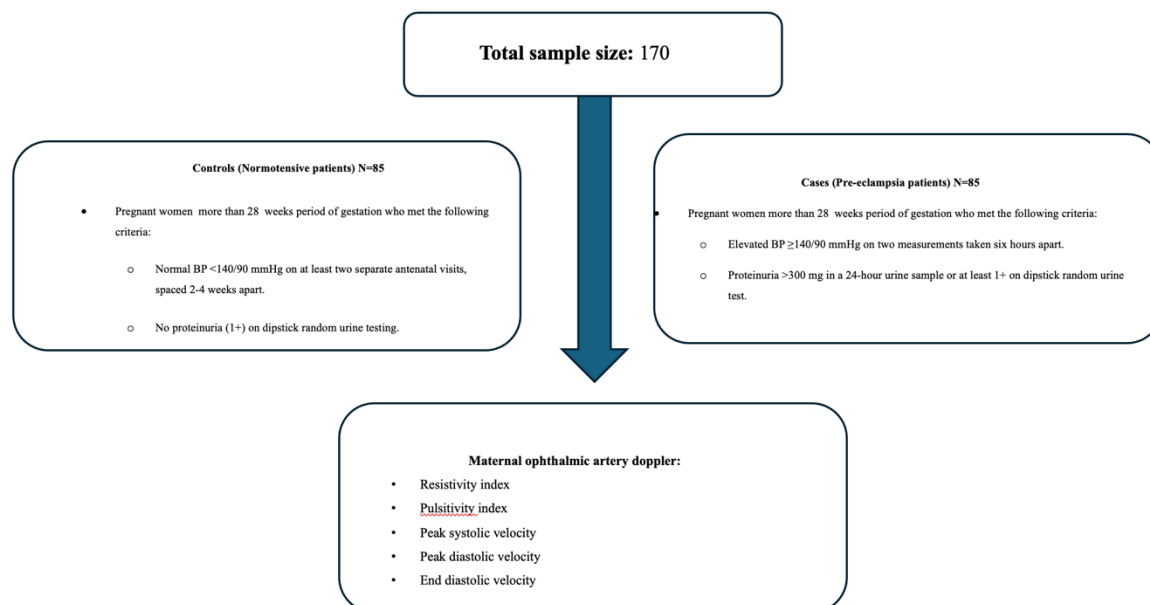

OPHTHALMIC ARTERY DOPPLER :

According to the method outlined by Lieb et al., the patient was positioned supine with a slight lateral left rotation. The ophthalmic artery was then located using colour Doppler flow imaging after the transducer had been carefully positioned horizontally over the upper eyelid and tilted upward and downward. After relaxing for 10 minutes with both eyes closed, a little amount of acoustic gel was placed to the upper eyelid. The orbit was scanned using a GE VOLUSON S8 BT18 ultrasound machine with a 50/60Hz, 900 VA linear transducer, and the O.A.D. parameters were recorded. The right ophthalmic artery was insonated before the left. On the medial side of the optic nerve, flow velocity was assessed around 15 mm from the optic disc. Three waveforms were measured after six consecutive spectral waveforms of identical size and shape had been recorded. On each of the three waveforms, the P.I., RI, E.D.V., P.D.V., P.S.V. and were measured, and an average value derived from the three measurements was used for each parameter. In the systolic phase of

the cardiac cycle, the P.S.V. was the blood flow's quickest recorded velocity, and the E.D.V. was its slowest recorded velocity¹.

The peak ratio was manually obtained by dividing the P.D.V. values (as determined by manually tracing the spectral waveform at the peak following the proto-diastolic notch) by the values for the initial peak (i.e., P.S.V.).

Care was taken not to overly squeeze the eyelid with the transducer during the examination.

The filter was set to 50 Hz, the pulse repetition frequency was set, and the Doppler sample volume was adjusted to 2 mm while the angle of insonation was kept below 20°.

All of the O.A.D. velocimetry indices (P.S.V., E.D.V., P.D.V., RI, P.I., and peak ratio) were sonographically measured and recorded for all patients in the control group throughout the third trimester. For each case and control, six O.A.D. parameters were recorded: P.I., RI, P.S.V., E.D.V., P.D.V., and peak ratio.

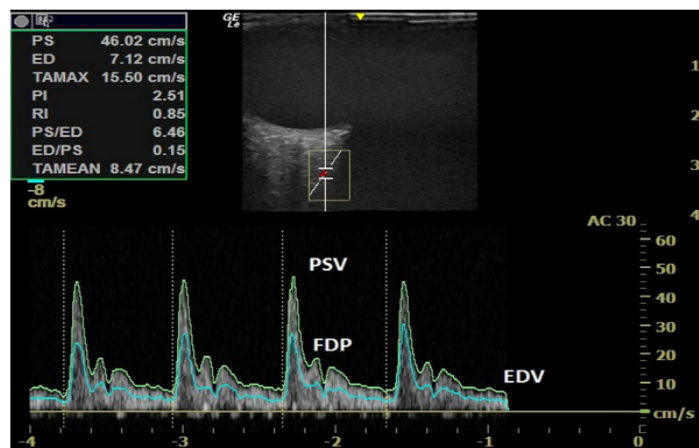

Figure 1 B-mode ultrasound image of orbit and retro-orbital structures, with superimposed color Doppler for identification of ophthalmic artery, and pulsed-wave Doppler to acquire its spectral waveform. EDV, end-diastolic velocity; FDP, first diastolic peak velocity; PSV, peak systolic velocity.

The end-diastolic velocity (E.D.V), Pulsatility index (P.I.), resistivity index (R.I.), peak diastolic velocity (P.D.V.), peak systolic velocity (P.S.V.), and peak ratio are the Doppler parameters that are used to characterize flow in the ophthalmic artery.

The peak ratio, or the ratio of the P.D.V. to the P.S.V., has been discovered to be quite helpful in assessing the blood flow via the ophthalmic arteries in the hypertensive state. The P.I. and R.I. gauge a blood vessel's resistance to blood flow. PSV-EDV divided by TAMAX, where TAMAX stands for time-averaged maximum velocity, yields P.I. The RI can only be collected at a certain period in the cardiac cycle and measures resistance distal to the place of measurement.

A PSV, EDV, PSV, RI and PI Measurement of O.A.D. pressure is crucial in assessing the hemodynamic changes in P.E. since visual symptoms and signs are linked to the disease's progression. In the examination of the ocular artery, the RI and P.I. are preferable to the P.S.V. and E.D.V. because both parameters, unlike the P.S.V. and E.D.V, are independent of the angle of insonation. In contrast to the strong association between the P.I. and R.I. values obtained from both eyes, there is also significant variation between the P.S.V. and E.D.V. for both eyes. The RI is suitable for assessing waveforms with high systolic and diastolic flows, as are frequently observed in ocular arteries. In the examination of the ocular artery, it has been proven to be more helpful than the P.I., which is more suitable in vascular beds with mild-to-moderate resistance.

DOPPLER MATERNAL OPHTHALMIC ARTERY (NORMAL VALUES)

Peak systolic velocity was 32 ± 11.30 , peak diastolic velocity was 19.06 ± 6.82 , Pulsatility index (PI) was 1.6 ± 0.40 and resistivity index (RI) was 0.70 ± 0.10

It is believed that this vessel's (ophthalmic artery) Doppler characteristics directly reflect the hemodynamics of the system.⁴ Ophthalmic artery ultrasonography is a well-known imaging technique. It has been used to research several non-obstetric illnesses, such as multiple sclerosis, glaucoma, heart failure, and systemic atherosclerosis². As a result, the current investigation of maternal ophthalmic artery Doppler suggests prospective applications for this point-of-care imaging technology in the future and serves as a tool to evaluate the cerebrovascular and hemodynamics in women with pre-eclampsia¹.

RESULTS

Demographic characteristics of normal population (controls)

Among the 85 normal patients, the majority (40%) were aged between 30-34 years, while 23.5% were below 30 years, 24.7% were between 35-39 years, and 11.8% were aged 40 years or older. Regarding gestational age (GA), most patients (63.5%) had a GA between 35-39 weeks, followed by 29.4% with GA $\geq$ 40 weeks, while 7% had a GA between 30-34 weeks, and none had a GA below 30 weeks. Parity distribution showed that 41.2% of patients were para 1, 28.2% were nulliparous, 21.2% had parity 2, and 9.4% had parity of three or more. Systolic blood pressure (BP) measurements indicated that 40% of patients had values between 110-119 mmHg, 31.7% had systolic BP $\geq$ 120 mmHg, 17.6% had BP between 100-109 mmHg, and 10.6% had values below 100 mmHg. For diastolic BP, 44.7% of patients had values between 70-79 mmHg, 29.4% had BP between 60-69 mmHg, and 25.9% had BP $\geq$ 80 mmHg, while none had values below 60 mmHg.

Table 1: Demographic characteristics of normal population (controls)

Characteristics	Frequency (n=85)	Percentage
Age in years		
<30	20	23.5
30-34	34	40
35-39	21	24.7
$\geq$ 40	10	11.8
GA (weeks)		
<30	0	0
30-34	6	7
35-39	54	63.5
$\geq$ 40	25	29.4
Parity		
0	24	28.2
1	35	41.2
2	18	21.2
$\geq$ 3	8	9.4

Systolic BP (mmHg)		
<100	9	10.6
100-109	15	17.6
110-119	34	40
≥120	27	31.7
Diastolic BP (mmHg)		
<60	0	0
60-69	25	29.4
70-79	38	44.7
≥80	22	25.9

Graph 1a: Distribution of controls based on age



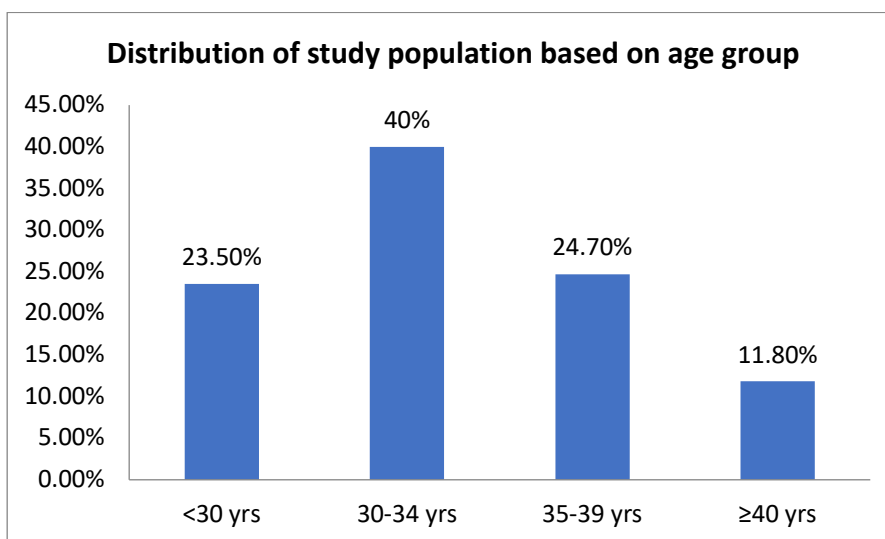

Graph 1b: Distribution of controls based on gestational age



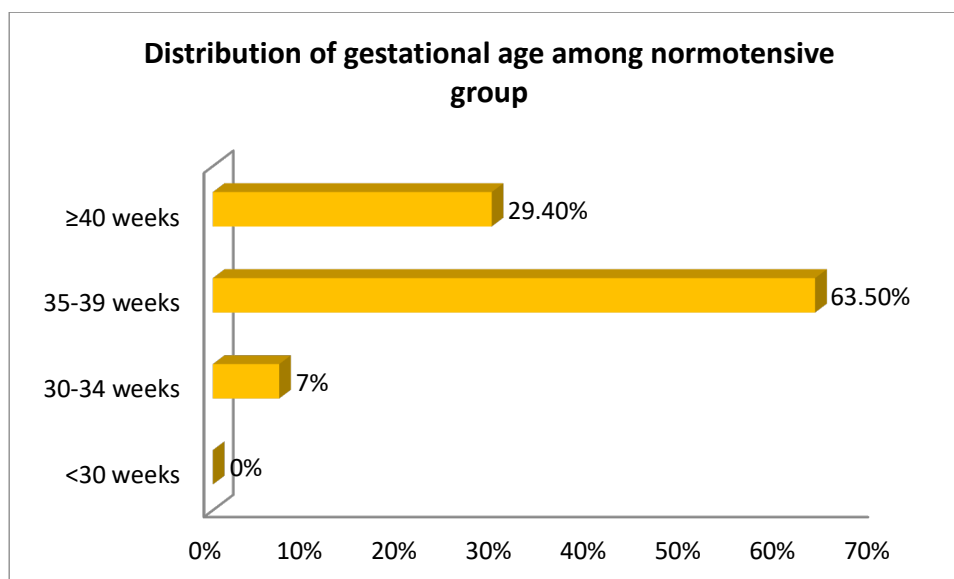

Graph 1c: Distribution of controls based on parity



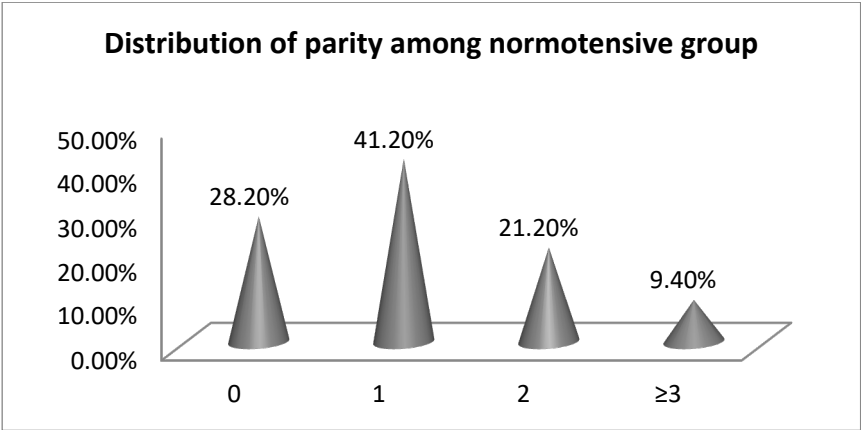

Graph 1d: Distribution of controls based on systolic BP



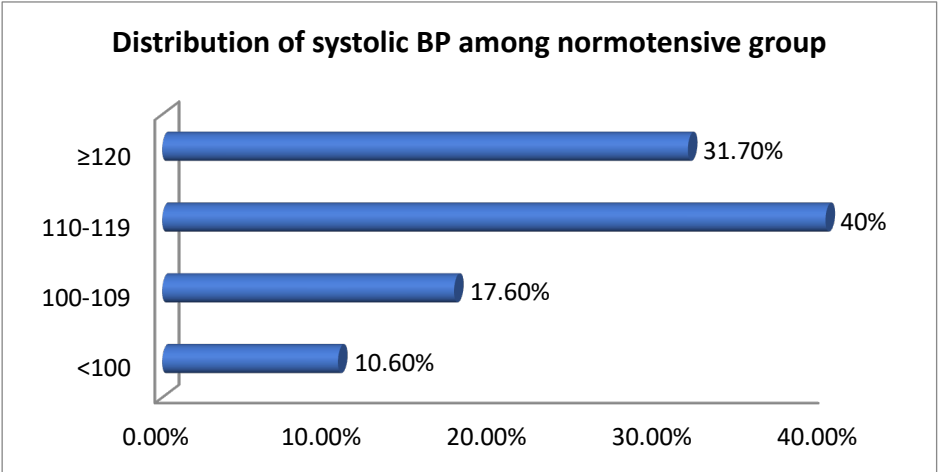

Graph 1e: Distribution of controls based on diastolic BP



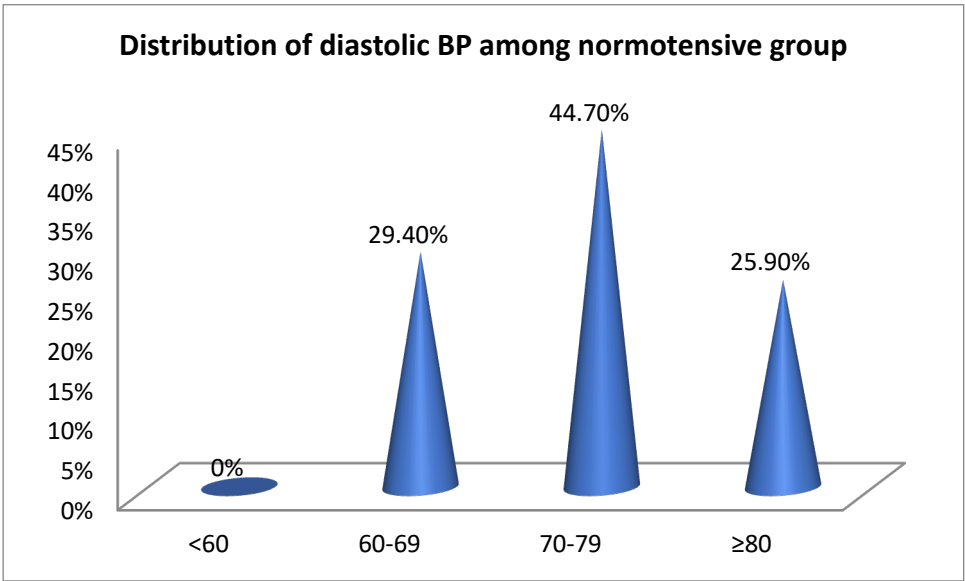

Characteristics of pre-eclampsia patients (cases)

Among the 85 pre-eclampsia patients, the largest proportion (35.3%) were aged below 30 years, followed by 33% in the 30-34 age group. Additionally, 23.5% were aged 35-39 years, while 8.2% were aged 40 years or older. Gestational age (GA) distribution showed that more than half (53%) had a GA between 30-34 weeks, 35.3% had a GA between 35-39 weeks, and 11.7% had a GA of 40 weeks or more. None of the patients had a GA below 30 weeks. Parity distribution indicated that 35.3% were nulliparous, 29.4% had one previous delivery, 11.8% had parity 2, and 23.5% had parity of three or more. Systolic blood pressure (BP) was most commonly in the range of 160-179 mmHg (54.1%), followed by 22.3% with BP between 180-199 mmHg. Additionally, 17.6% had systolic BP in the range of 140-159 mmHg, while 5.9% had values of 200 mmHg or more. For diastolic BP, 58.8% had values between 90-109 mmHg, 17.6% had BP between 110-119 mmHg, and 18.8% had values between 120-139 mmHg. A small proportion (4.7%) had diastolic BP of 140 mmHg or higher.

Table 2: Demographic characteristics of cases

Characteristics	Frequency (n=85)	Percentage
Age in years		
<30	30	35.3
30-34	28	33
35-39	20	23.5
≥40	7	8.2
GA (weeks)		
<30	0	0
30-34	45	53
35-39	30	35.3
≥40	10	11.7
Parity		
0	30	35.3
1	25	29.4
2	10	11.8
≥3	20	23.5

Systolic BP		
140-159	15	17.6
160-179	46	54.1
180-199	19	22.3
≥200	5	5.9
Diastolic BP		
90-109	50	58.8
110-119	15	17.6
120-139	16	18.8
≥140	4	4.7

Graph 1a: Distribution of cases based on age



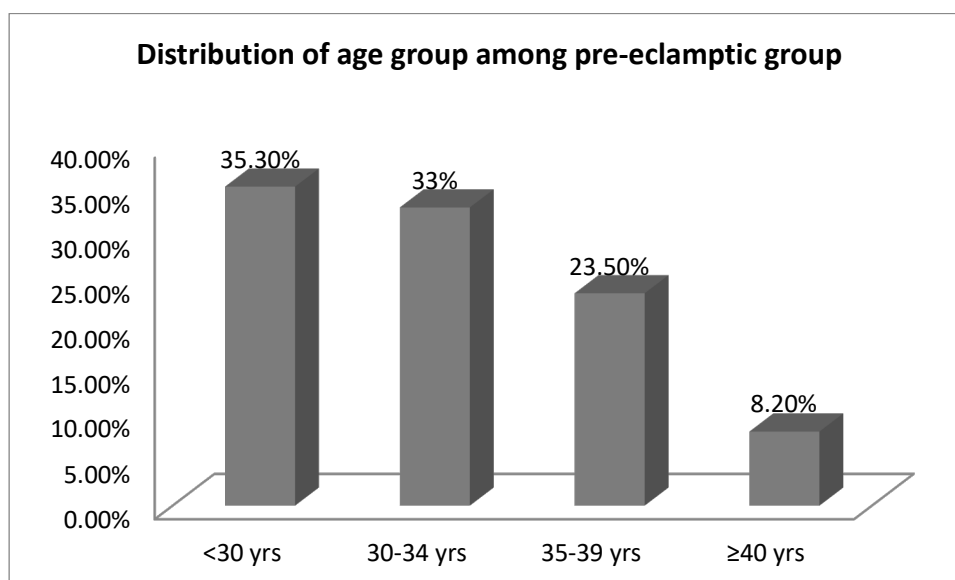

Graph 1b: Distribution of cases based on gestational age



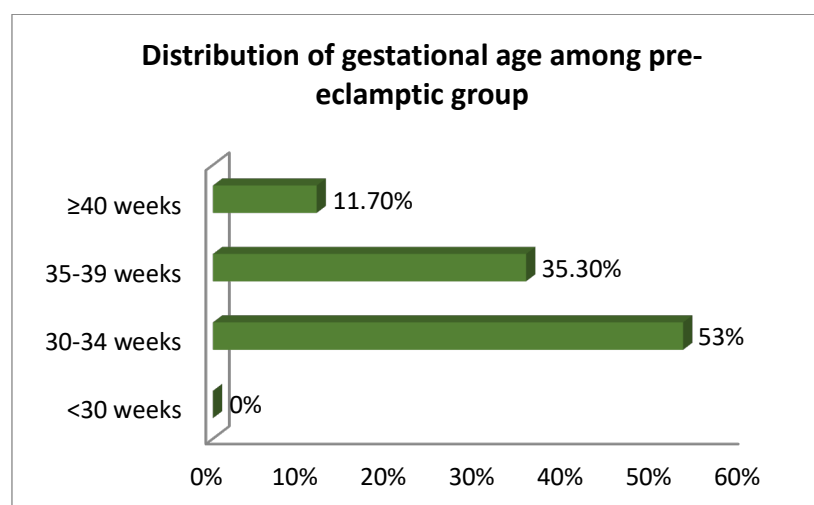

Graph 1c: Distribution of cases based on parity



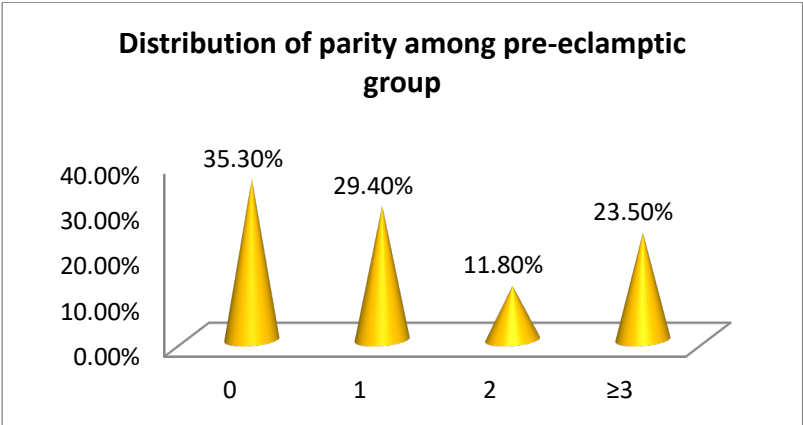

Graph 1d: Distribution of cases based on systolic BP



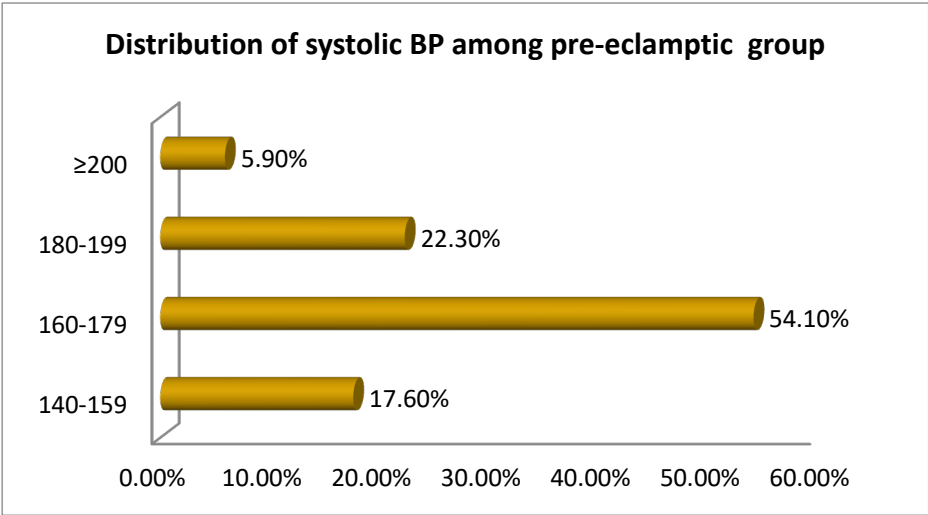

Graph 1e: Distribution of cases based on diastolic BP



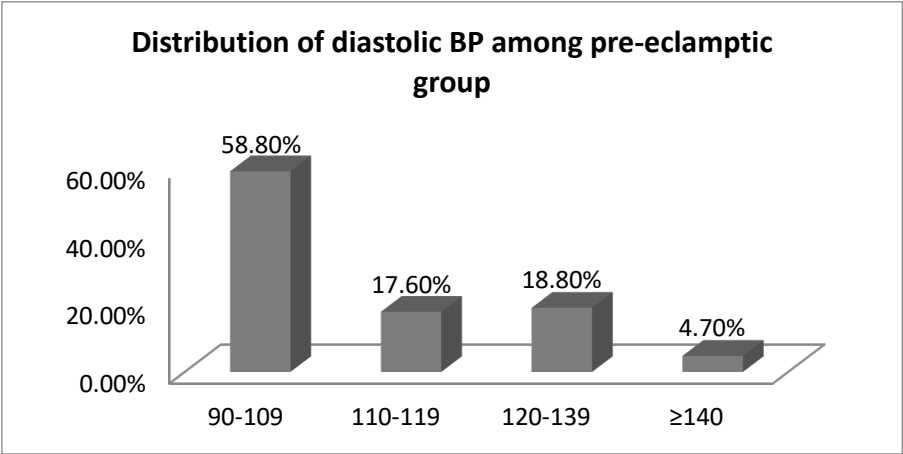

Characteristics of normotensive participants

Among normotensive participants, the mean pulse rate was 88.9 ± 8.42 beats per minute, while the mean hemoglobin level was 12.0 ± 11.9 g/dL. The total count (TC) had a mean value of 121.0 ± 947.9 cells/mm³, and the platelet count (PL) averaged $193.6 \pm 64.8 \times 10^3/\text{mm}^3$. Additionally, the mean serum albumin level was 0.38 ± 0.48 g/dL.

Table 3: Clinical and hematological parameters in normotensive patients

Characteristics	Mean±SD
Pulse rate	88.9±8.42
Haemoglobin	12.0±11.9
TC	121.0±947.9
PL	193.6±64.8
Albumin	0.38±0.48

Distribution of edema among normotensive group

Among the normotensive group, the majority of participants (75.3%) had no edema, while 24.7% exhibited edema.

Table 4: Distribution of edema among normotensive group

Edema	Frequency	Percentage
No edema (0)	64	75.3
Edema present (1)	21	24.7
Total	85	100

Graph 3: Distribution of edema among normotensive group



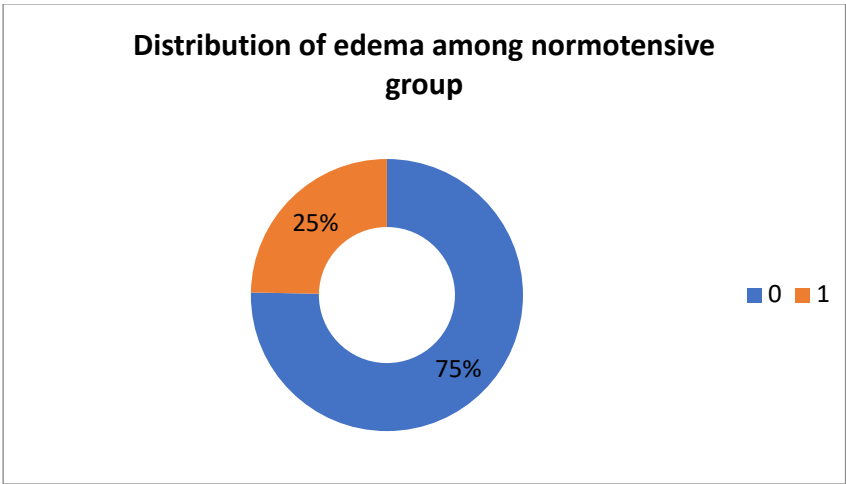

Distribution of term pregnancy among normotensive group

Among the normotensive group, 85.9% had term pregnancy.

Table 5: Distribution of term pregnancy among normotensive group

Term	Frequency	Percentage
Pre Term pregnancy (0)	12	14.1
Term pregnancy (1)	73	85.9
Total	85	100

Graph 4: Distribution of term pregnancy among normotensive group



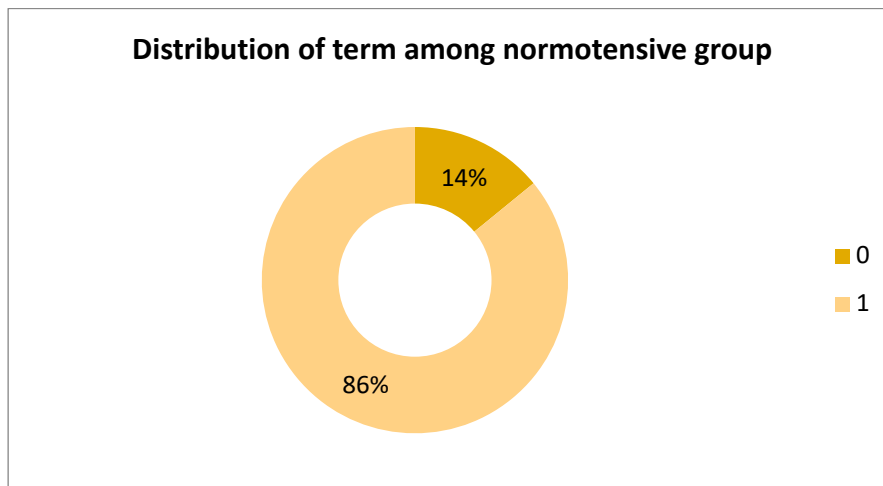

Distribution of LSCS among normotensive group

Among the normotensive group, 55.3% underwent LSCS, while 44.7% did not.

Table 6: Distribution of LSCS among normotensive group

LSCS	Frequency	Percentage
Vaginal delivery (0)	38	44.7
LSCS underwent (1)	47	55.3
Total	85	100

Graph 5: Distribution of LSCS among normotensive group



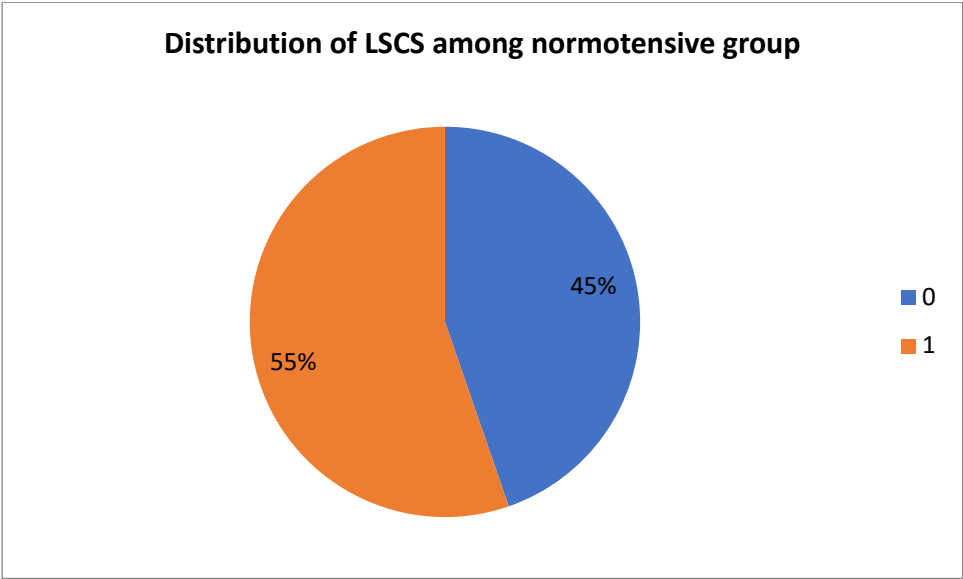

Distribution of neonatal complication among normotensive group

Among the normotensive group, neonatal complications were absent in 78.8% of cases, while 21.2% had neonatal complications.

Table 7: Distribution of neonatal complication among normotensive group

Neonatal complication	Frequency	Percentage
Absent (0)	67	78.8
Present (1)	18	21.2
Total	85	100

Graph 6: Distribution of neonatal complication among normotensive group



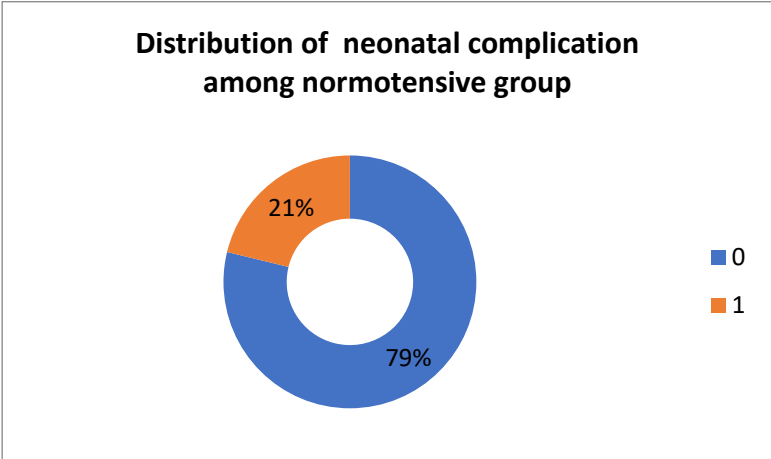

Distribution of NICU admission among normotensive group

Among the normotensive group, 71.8% of neonates did not require NICU admission, while 28.2% were admitted to the NICU.

Table 8: Distribution of NICU admission among normotensive group

NICU admission	Frequency	Percentage
Absent (0)	61	71.8
Present (1)	24	28.2
Total	85	100

Graph 7: Distribution of NICU admission among normotensive group



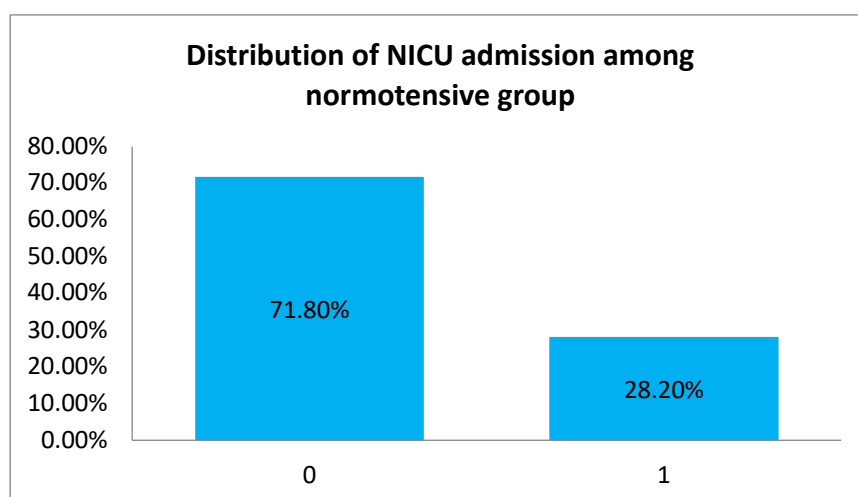

Clinical and haematological characteristics of pre-eclampsia participants

Among pre-eclampsia participants, the mean pulse rate was 89.23 ± 4.56 beats per minute, while the mean haemoglobin level was 10.39 ± 1.99 g/dL. The total count (TC) had a mean value of $13.4 \pm 3.6 \times 10^3/\text{mm}^3$, and the platelet count (PLT) averaged $189.1 \pm 71.3 \times 10^3/\text{mm}^3$. The mean serum albumin level was 0.96 ± 1.9 g/dL. Liver function parameters showed a mean SGOT level of 46.9 ± 20.5 U/L, SGPT of 36.6 ± 18.1 U/L, and alkaline phosphatase (ALP) of 133.7 ± 41.9 U/L. Renal function markers included a mean blood urea level of 26.7 ± 8.6 mg/dL and a mean serum creatinine level of 0.77 ± 0.22 mg/dL.

Table 9: Clinical and hematological characteristics of pre-eclampsia participants

Characteristics	Mean±SD
Pulse rate	89.23±4.56
Haemoglobin	10.39±1.99
TC	13.4±3.6
PLT	189.1±71.3
Albumin	0.96±1.9
SGOT	46.9±20.5
SGPT	36.6±18.1
ALP	133.7±41.9
Urea	26.7±8.6
Creatinine	0.77±0.22

Distribution of edema among pre-eclamptic group

Among the pre-eclamptic group, edema was present in 83.5% of participants, while 16.5% had no edema.

Table 10: Distribution of edema among pre-eclamptic group

Edema	Frequency	Percentage
Absent (0)	14	16.5
Present (1)	71	83.5
Total	85	100

Graph 8: Distribution of edema among pre-eclamptic group



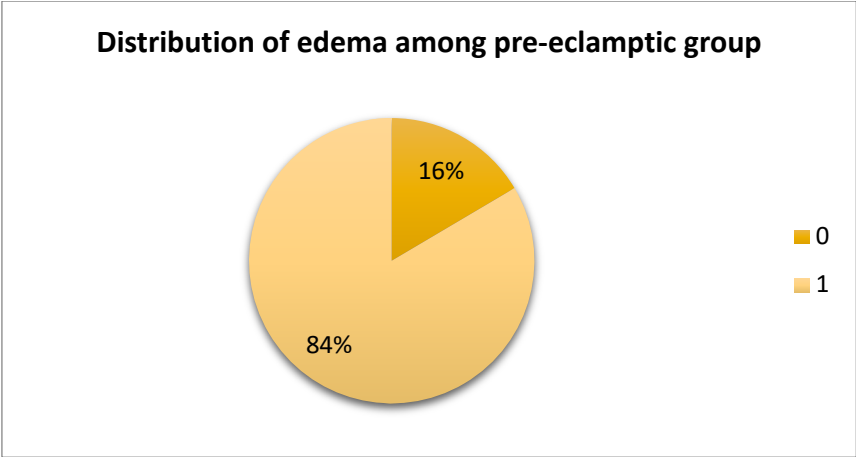

Distribution of term pregnancy among pre-eclamptic group

Among the pre-eclamptic group, 65.9% had a term pregnancy, while 34.1% were pre-term.

Table 11: Distribution of term pregnancy among pre-eclamptic group

Term	Frequency	Percentage
Preterm	29	34.1
Term	56	65.9
Total	85	100

Graph 9: Distribution of term pregnancy among pre-eclamptic group



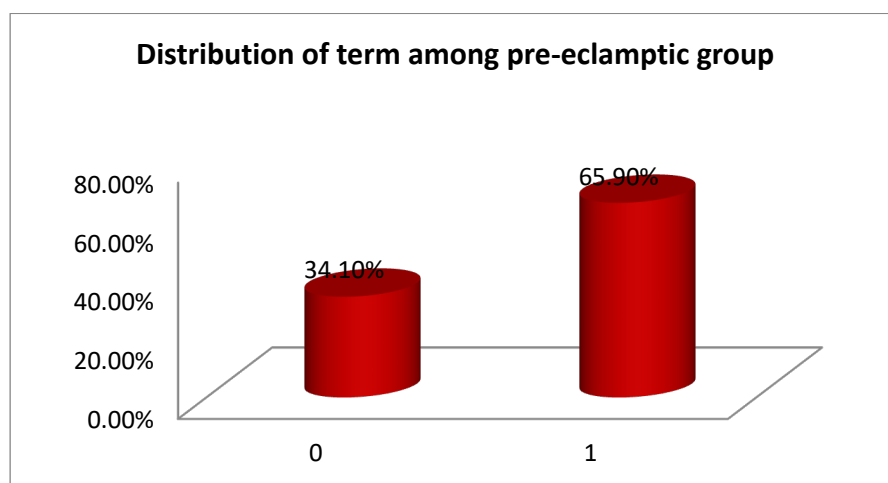

Distribution of type of delivery among study population

Among the pre-eclamptic group, 70.6% underwent LSCS, while 29.4% had vaginal delivery.

Among the normotensives, 55.3% had undergone LSCS, while 44.7% had vaginal delivery.

Table 12: Distribution of type of delivery among study population

Type of delivery	Pre-eclamptic group		Normotensive group	
	n	%	n	%
LSCS	60	70.6	47	55.3
Vaginal delivery	25	29.4	38	44.7
Total	85	100	85	100

Graph 10: Distribution of type of delivery among study population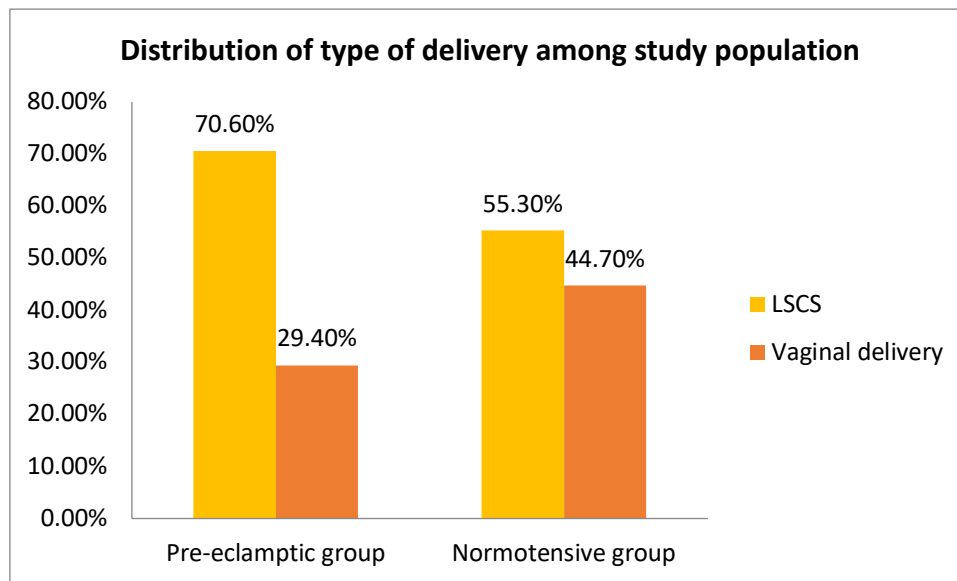 **Distribution of neonatal complication among pre-eclamptic group**

Among the pre-eclamptic group, neonatal complications were present in 44.7% of cases, while 55.3% had no complications.

Table 13: Distribution of neonatal complication among pre-eclamptic group

Neonatal complication	Frequency	Percentage
Absent (0)	47	55.3
Present (1)	38	44.7
Total	85	100

Graph 11: Distribution of neonatal complication among pre-eclamptic group



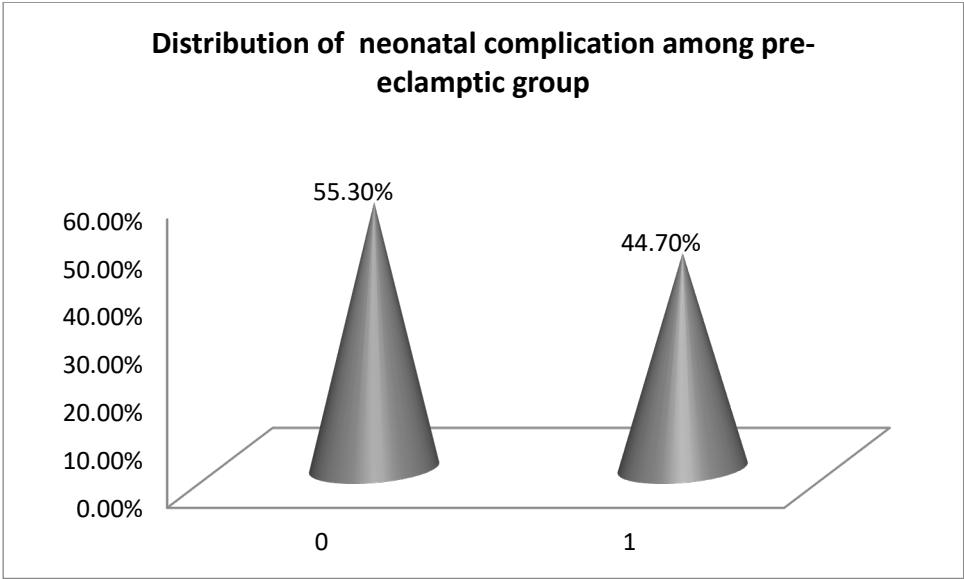

Distribution of NICU admission among pre-eclamptic group

Among the pre-eclamptic group, 47% of neonates required NICU admission, while 53% did not.

Table 14: Distribution of NICU admission among pre-eclamptic group

NICU admission	Frequency	Percentage
Absent (0)	45	53
Present (1)	40	47
Total	85	100

Graph 12: Distribution of NICU admission among pre-eclamptic group



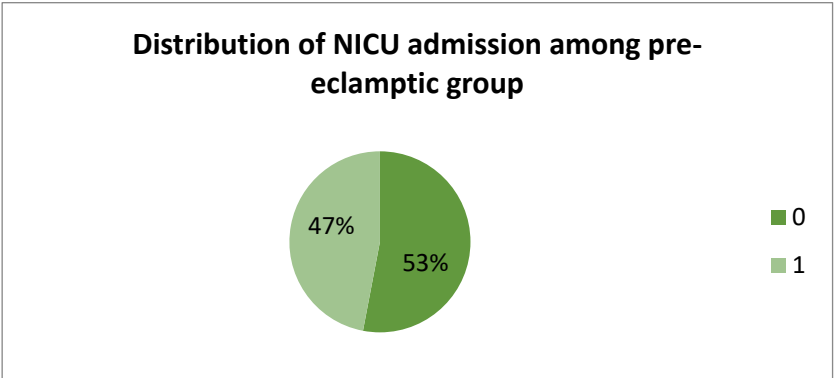

Comparison of mean values of Ophthalmic Artery Doppler (OAD) parameters between the pre-eclampsia group and control group

The mean values of ophthalmic artery Doppler (OAD) parameters were compared between the pre-eclamptic and control groups. The right resistive index (RI) was higher in the pre-eclamptic group (0.73 ± 0.54) compared to the control group (0.71 ± 0.21), with a statistically significant p-value of 0.00. Similarly, the left RI was significantly lower in the pre-eclamptic group (0.69 ± 0.65) than in the control group (0.71 ± 0.12 , $p = 0.01$). For pulsatility index (PI), both right and left PI were significantly lower in the pre-eclamptic group (1.3 ± 0.62 and 1.24 ± 0.45) than in the control group (1.78 ± 0.56 and 1.58 ± 0.53), with p-values of 0.00. Regarding peak systolic velocity (PSV), the right and left PSV values were lower in the pre-eclamptic group (29.25 ± 8.45 cm/sec and 29.76 ± 9.67 cm/sec) compared to the control group (32.10 ± 13.45 cm/sec and 34.02 ± 12.78 cm/sec), but the differences were not statistically significant ($p = 0.16$ and $p = 0.18$, respectively). For pre-diastolic velocity (PDV), the right PDV was significantly higher in pre-eclamptic participants (23.10 ± 6.45 cm/sec) than in the control group (19.87 ± 7.85 cm/sec, $p = 0.04$). Similarly, the left PDV was significantly higher in the pre-eclamptic group (25.67 ± 9.95 cm/sec) than in the control group (20.45 ± 7.56 cm/sec, $p = 0.00$). Finally, end-diastolic velocity (EDV) values were slightly higher in the pre-eclamptic group for both right (11.02 ± 4.56 cm/sec) and left (11.67 ± 3.54 cm/sec) sides, compared to the control group (8.23 ± 4.67 cm/sec and 7.98 ± 4.12 cm/sec). The statistical significance was also observed for the left EDV ($p = 0.05$) as well as right EDV ($p = 0.04$).

Table 15: Comparison of mean values of Ophthalmic Artery Doppler (OAD) parameters between the pre-eclampsia group and control group

Variables	Pre-eclamptic	Control group	T test	P value
Right RI Mean±SD	0.73±0.54	0.71±0.21	-4.43	0.00
Left RI Mean±SD	0.69±0.65	0.71±0.12	-3.89	0.01
Right PI Mean±SD	1.3±0.62	1.78±0.56	-3.43	0.00
Left PI Mean±SD	1.24±0.45	1.58±0.53	-4.56	0.00
Right PSV (cm/sec) Mean±SD	29.25±8.45	32.10±13.45	-2.02	0.16
Left PSV (cm/sec) Mean±SD	29.76±9.67	34.02±12.78	-1.85	0.18
Right PDV (cm/sec) Mean±SD	23.10±6.45	19.87±7.85	-2.37	0.04
Left PDV(cm/sec) Mean±SD	25.67±9.95	20.45±7.56	3.89	0.00
Right EDV(cm/sec) Mean±SD	11.02±4.56	8.23±4.67	3.46	0.04
Left EDV(cm/sec) Mean±SD	11.67±3.54	7.98±4.12	3.32	0.05

Comparison of BP and OAD metrics between patients with mild and severe pre-eclampsia

The comparison of blood pressure (BP) and ophthalmic artery Doppler (OAD) parameters between patients with mild and severe pre-eclampsia revealed significant differences in certain variables.

Blood Pressure (BP):

Patients with severe pre-eclampsia had significantly higher systolic blood pressure (SBP) (179.34 ± 22.53 mmHg) compared to those with mild pre-eclampsia (148.78 ± 8.65 mmHg, $p = 0.00$). Similarly, diastolic blood pressure (DBP) was significantly elevated in the severe pre-eclampsia group (110 ± 15.48 mmHg) compared to the mild group (98.23 ± 5.08 mmHg, $p = 0.02$).

Ophthalmic Artery Doppler (OAD) Parameters:

The right resistive index (RI) was significantly lower in the severe pre-eclampsia group (0.62 ± 0.58) than in the mild pre-eclampsia group (0.71 ± 0.76 , $p = 0.01$). Similarly, the right pulsatility index (PI) was significantly reduced in severe cases (1.06 ± 0.37) compared to mild pre-eclampsia (1.27 ± 1.78 , $p = 0.03$), suggesting altered vascular resistance in severe cases.

Other OAD parameters, including right peak systolic velocity (PSV), right pre-diastolic velocity (PDV), and right end-diastolic velocity (EDV), showed no significant differences between the groups ($p > 0.05$), indicating that while vascular resistance was affected, overall blood flow velocities did not significantly differ.

Table 16: Comparison of BP and OAD metrics between patients with mild and severe pre-eclampsia

Variables	Mild PE (n=46)	Severe PE (n=39)	t value	P value
SBP (mmhg) Mean±SD	148.78±8.65	179.34±22.53	5.67	0.00
DBP (mmhg) Mean±SD	98.23±5.08	110±15.48	6.45	0.02
Right RI Mean±SD	0.71±0.76	0.62±0.58	-2.98	0.01
Right PI Mean±SD	1.27±1.78	1.06±0.37	-2.89	0.03
Right PSV (cm/sec) Mean±SD	29.55±9.56	26.80±9.76	-0.44	0.78
Right PDV (cm/sec) Mean±SD	22.39±6.87	22.46±9.85	0.87	0.88
Right EDV(cm/sec) Mean±SD	9.73±3.03	10.41±4.39	0.98	0.57

ROC curve of Resistivity Index

The ROC curve confirms that Resistivity Index (RI) is a reliable marker for diagnosing pre-eclampsia, with an optimal cut-off of 0.77 and 83% sensitivity. This suggests that ophthalmic artery Doppler (OAD) can play a significant role in assessing cerebral hemodynamic changes in pre-eclamptic patients.

Resistivity Index (RI): AUC = 0.83 (95% CI: 0.75 - 0.90)

Graph 13: ROC curve of Resistivity Index

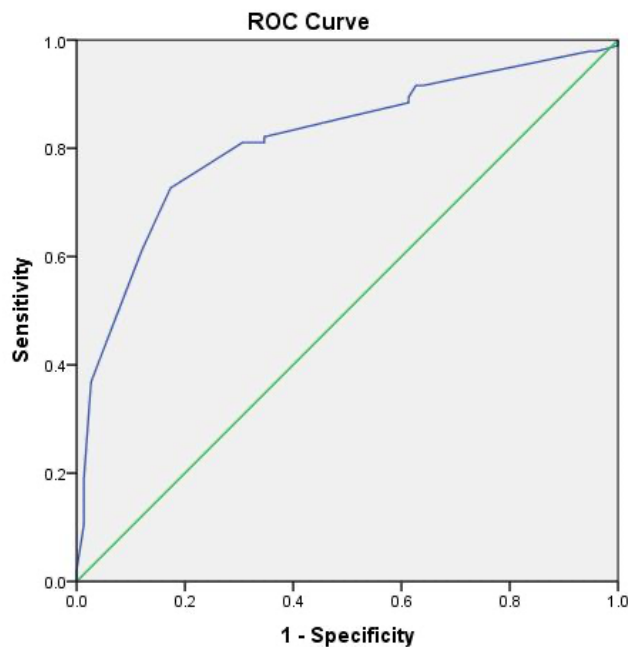

ROC curve of pulsatility index

The ROC curve confirms that Pulsatility Index (PI) is a highly effective marker for diagnosing pre-eclampsia, with a cut-off of 1.21 and 90% sensitivity. The findings suggest PI can reliably indicate altered cerebrovascular resistance in pre-eclamptic patients.

Pulsatility Index (PI): AUC = 0.90 (95% CI: 0.84 - 0.95)

Graph 14: ROC curve of pulsatility index

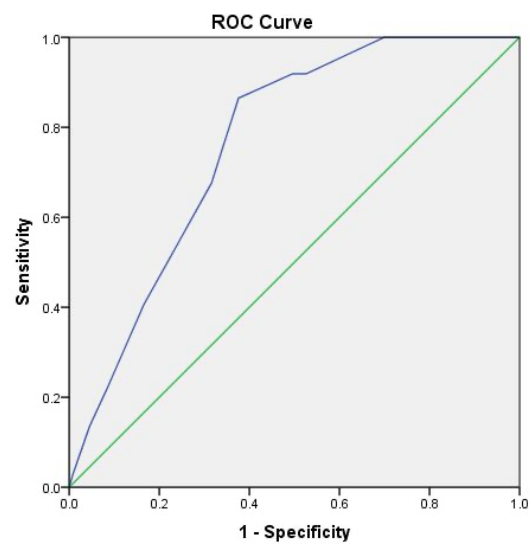

ROC curve of PSV

The ROC curve suggests that Peak Systolic Velocity (PSV) at a cut-off of 35 has a sensitivity of 60%, making it a less effective standalone marker for pre-eclampsia.

Peak Systolic Velocity (PSV): AUC = 0.60 (95% CI: 0.50 - 0.70)

Graph 15: ROC curve of PSV

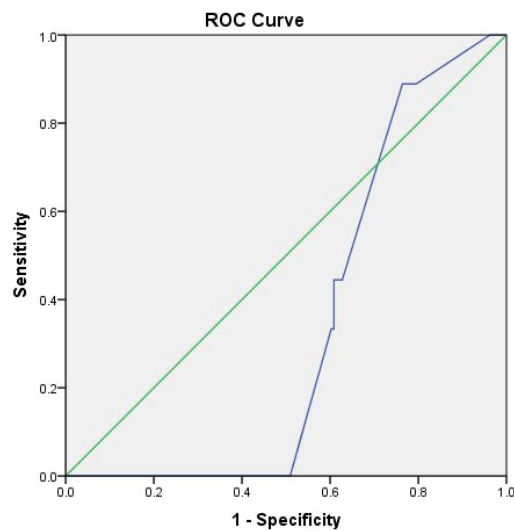

ROC curve of EDV

The ROC curve suggests that End-Diastolic Velocity (EDV) at a cut-off of 7 has a sensitivity of 75%, making it a moderate predictor for pre-eclampsia.

End-Diastolic Velocity (EDV): AUC = 0.75 (95% CI: 0.66 - 0.83)

Graph 16: ROC curve of EDV



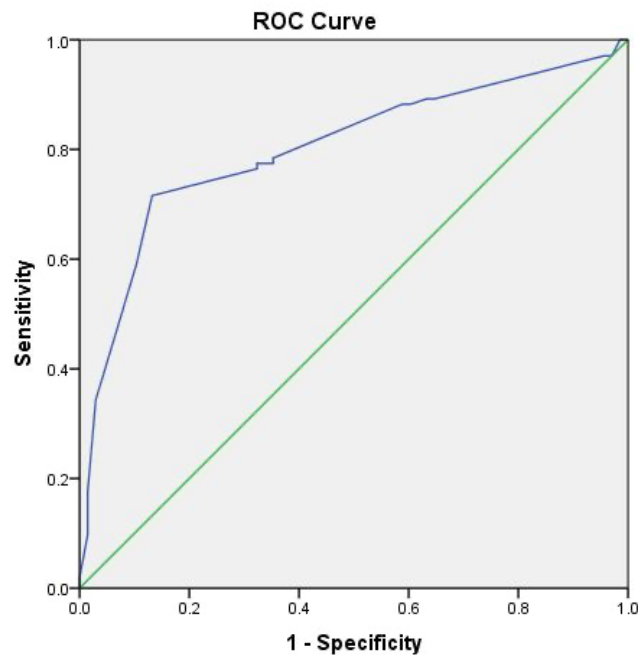

Box Plot of RI

The box plot shows that preeclamptic patients tend to have lower RI values, while normotensive individuals have higher RI values. This suggests that blood flow resistance is different between the two groups. The greater variation in RI among preeclamptic patients indicates that their blood flow patterns are more irregular. The presence of extremely low values in preeclampsia may reflect more severe cases. Overall, this implies that preeclampsia affects blood circulation, potentially leading to complications.

Graph 17: Box Plot of RI



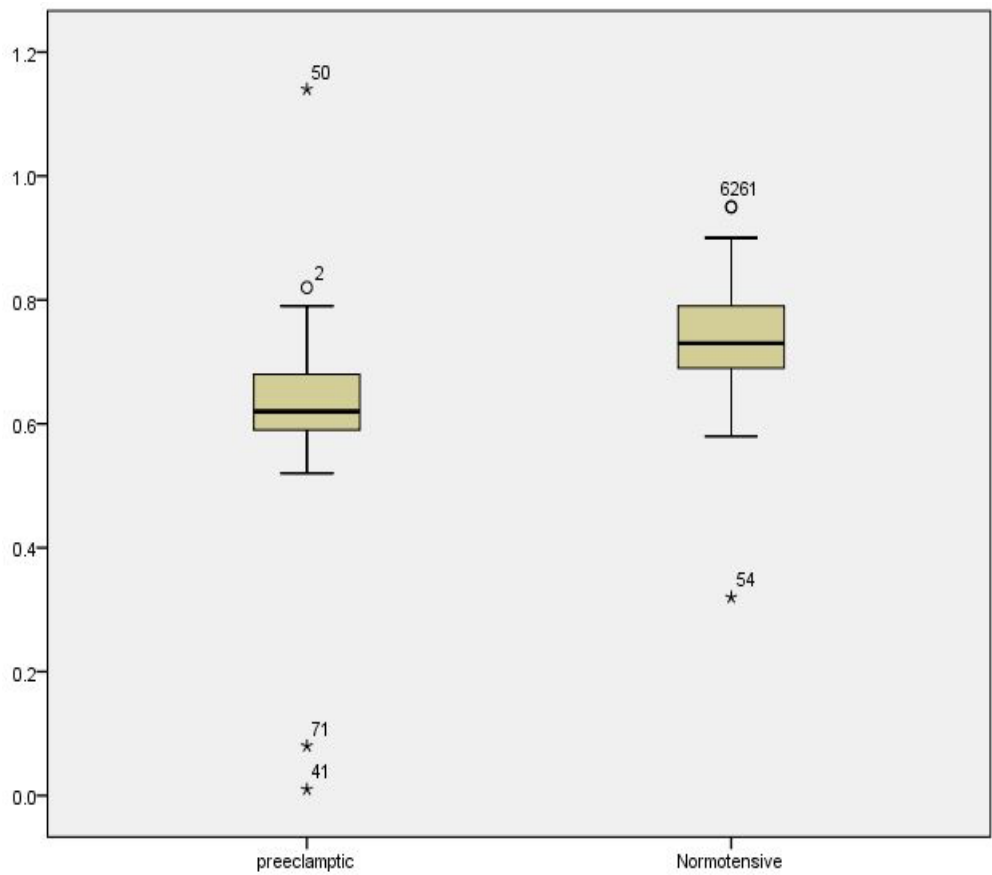

Box plot of pulsatility index

This box plot compares a specific measurement between preeclamptic and normotensive individuals. Normotensive individuals show greater variation and higher values, while preeclamptic individuals have more stable and lower values. The wider range and presence of outliers in the normotensive group suggest that their values are more spread out, while the preeclamptic group has a more consistent pattern. This implies that preeclampsia affects this measurement, possibly leading to reduced blood flow efficiency.

Graph 18: Box plot of pulsatility index



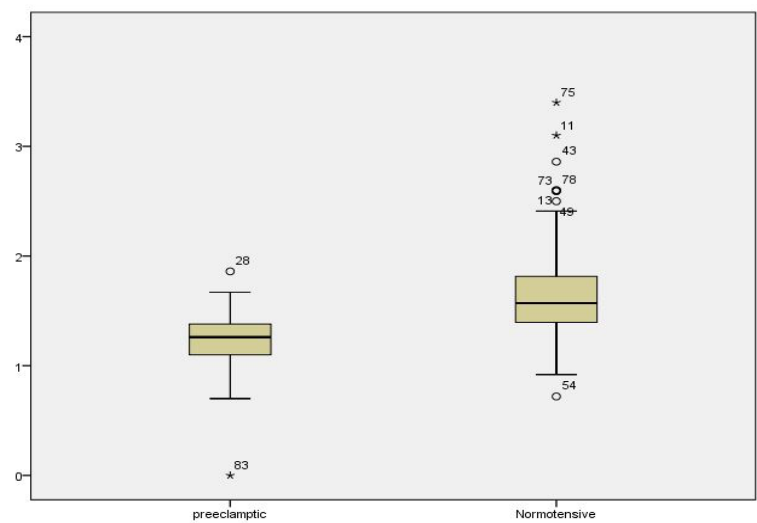

Box plot of EDV

The box plot compares the distribution of End-Diastolic Volume (EDV) between normotensive and preeclamptic patients. The median EDV appears slightly higher in preeclamptic patients, while the interquartile range (IQR) is similar between both groups, indicating a comparable spread of values. The whiskers extend to a similar range in both groups, suggesting that most EDV values fall within a stable range. However, both groups exhibit multiple outliers, with some patients showing significantly higher EDV values, reflecting individual variations in cardiac function. The slightly elevated median EDV in preeclamptic patients may indicate altered cardiac function due to increased vascular resistance or fluid shifts associated with the condition. Despite this, the overall distribution remains similar, suggesting that significant deviations in EDV are likely influenced by individual physiological differences rather than preeclampsia alone.

Graph 19: Box plot of EDV



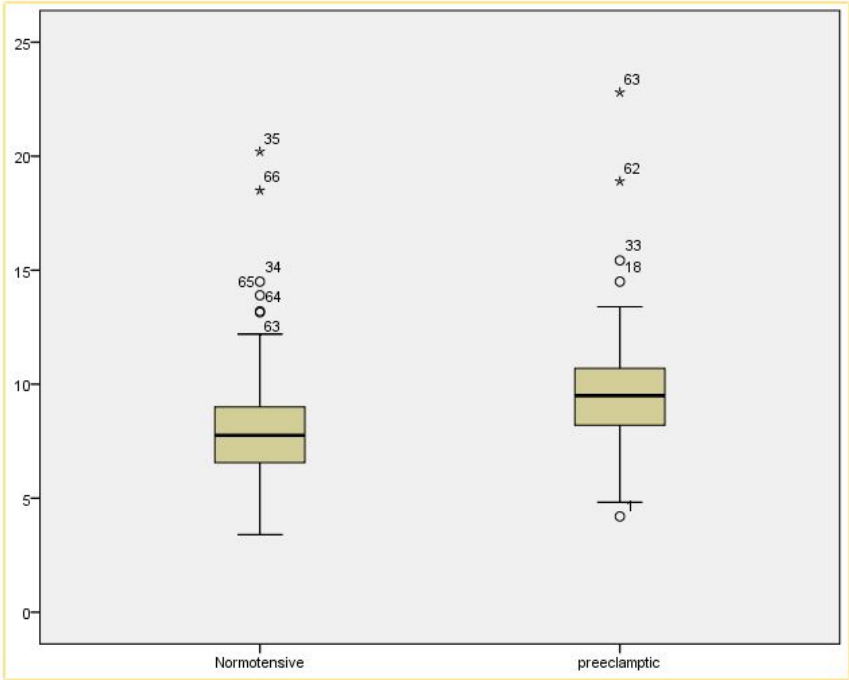

DISCUSSION

Pre-eclampsia is a leading cause of maternal mortality, and reducing its associated risks depends on three key factors: accurately predicting its onset, monitoring its progression, and identifying preventive measures. However, there is currently no effective intervention that significantly prevents the condition. Therefore, research efforts should prioritize enhancing predictive methods for early detection and assessing potential complications.

This study evaluated the association between maternal ophthalmic artery Doppler parameters and pre-eclampsia by comparing Doppler indices between pre-eclamptic and normotensive pregnant women. Additionally, differences between mild and severe pre-eclampsia were analyzed, along with maternal and neonatal outcomes.

The study included a total of 170 participants, with 85 pre-eclamptic patients (case group) and 85 normotensive pregnant women (control group).

Demographic and Clinical Characteristics

The most common age group in this study among normotensive women was 30-34 years (40%), whereas in pre-eclamptic patients, it was below 30 years (35.3%). This may be because younger women are more likely to have endothelial dysfunction and an exaggerated inflammatory response, predisposing them to pre-eclampsia. This is in contrast to the study by Ananth et al that documented increased PE among 30–34 year old women.⁵⁴ Another study by Olatunji RB et al,¹ stated higher mean age of pre-eclamptic patients compared to our study.

In our study, Gestational age (GA) was lower in pre-eclamptic women, with 53% having GA between 30-34 weeks compared to 63.5% of normotensive women having GA

between 35-39 weeks. This is in accordance with the studies by other researchers where the mean GA was 32 ± 2 weeks for patients with pre-eclampsia.⁵⁵⁻⁵⁸ The increased frequency of preterm delivery in pre-eclamptic patients in our study may be due to placental insufficiency and the need for early intervention to prevent maternal and fetal complications.

Parity distribution in our study showed that para 1 was the most common among normotensive women (41.2%), whereas nulliparity was more frequent in pre-eclamptic patients (35.3%). Nulliparous women have a higher risk of developing pre-eclampsia due to an immunological maladaptation to paternal antigens, leading to abnormal placentation.

Blood pressure differences were significant. Among normotensive women, the highest proportion (40%) had systolic BP of 110-119 mmHg, while in pre-eclamptic patients, most (54.1%) had BP between 160-179 mmHg. Similarly, diastolic BP was predominantly between 90-109 mmHg (58.8%) in pre-eclampsia cases, while in normotensive women, 44.7% had BP of 70-79 mmHg. The higher blood pressure in pre-eclampsia results from increased systemic vascular resistance, endothelial dysfunction, and an imbalance between vasodilatory and vasoconstrictive factors.

Similarly, edema was observed majorly among pre-eclamptic patients (83.5%) compared to 24.7% in normotensive patients. This can be attributed to endothelial damage and increased capillary permeability, leading to fluid extravasation and tissue swelling.

Hematological and Biochemical Parameters

Mean haemoglobin levels were lower in pre-eclamptic patients (10.39 ± 1.99 g/dL) compared to normotensive women (12.0 ± 11.9 g/dL). Anaemia in pre-eclampsia may result

from hemolysis due to microangiopathic changes and increased plasma volume expansion. The total count was elevated in pre-eclampsia ($13.4 \pm 3.6 \times 10^3/\text{mm}^3$), likely due to an inflammatory state and increased leukocyte activation in response to endothelial dysfunction. Platelet count was slightly lower ($189.1 \pm 71.3 \times 10^3/\text{mm}^3$ vs. $193.6 \pm 64.8 \times 10^3/\text{mm}^3$), possibly due to platelet consumption in microthrombi formation and the pro-coagulant state associated with pre-eclampsia. Serum albumin was significantly higher in pre-eclampsia (0.96 ± 1.9 g/dL vs. 0.38 ± 0.48 g/dL), which may be linked to increased protein leakage due to endothelial dysfunction and altered hepatic function in severe cases.

Maternal and Neonatal Outcomes

Preterm delivery was more common in pre-eclampsia (34.1%) compared to normotensive women (14.1%). This is often due to iatrogenic preterm birth induced to prevent maternal and fetal complications arising from worsening hypertension and placental insufficiency. The rate of LSCS was higher in pre-eclampsia (70.6% vs. 55.3%), possibly due to fetal distress, failure to progress in labor due to vascular compromise, and the higher incidence of complications such as abruptio placentae. Neonatal complications were more frequent (44.7% vs. 21.2%), with NICU admissions required in 47% of neonates born to pre-eclamptic mothers compared to 28.2% in the normotensive group. This could be due to prematurity, intrauterine growth restriction (IUGR), and respiratory distress syndrome secondary to placental insufficiency.

Comparison of Ophthalmic Artery Doppler (OAD) Parameters

OAD parameters showed significant differences. Right RI was higher in pre-eclamptic patients (0.73 ± 0.54 vs. 0.71 ± 0.21 , $p = 0.00$), while left RI was lower ($0.69 \pm$

0.65 vs. 0.71 ± 0.12 , $p = 0.01$). The higher resistance in the right ophthalmic artery suggests increased cerebrovascular resistance, possibly due to vasoconstriction secondary to elevated blood pressure. Both right and left PI were lower in pre-eclampsia (1.3 ± 0.62 and 1.24 ± 0.45 vs. 1.78 ± 0.56 and 1.58 ± 0.53 , $p = 0.00$), indicating altered cerebral autoregulation and compensatory vasodilation in response to hypertension-induced hypoperfusion. The lower values of RI and PI found in our study are similar to the findings of several studies by other researchers, where they noted lower values of PI and RI in pre-eclampsia.⁵⁹⁻⁶¹ However, our study contradicts those studies in the fact that right RI was higher in our pre-eclampsia population.

Pre-diastolic velocity (PDV) was significantly higher in pre-eclampsia for both right (23.10 ± 6.45 cm/sec vs. 19.87 ± 7.85 cm/sec, $p = 0.04$) and left (25.67 ± 9.95 cm/sec vs. 20.45 ± 7.56 cm/sec, $p = 0.00$). EDV was also significantly higher among the pre-eclampsia group for both right and left eyes. This may reflect increased downstream resistance due to endothelial dysfunction. However, there were no significant differences observed in right and left PSV between normotensive and pre-eclamptic patients, possibly due to individual variations in vascular response and autoregulation mechanisms.

Differences Between Mild and Severe Pre-Eclampsia

Blood pressure was significantly higher in severe pre-eclampsia (SBP: 179.34 ± 22.53 mmHg vs. 148.78 ± 8.65 mmHg, $p = 0.00$; DBP: 110 ± 15.48 mmHg vs. 98.23 ± 5.08 mmHg, $p = 0.02$). This may be due to greater endothelial dysfunction and exaggerated vasoconstriction in severe disease. Right RI was lower in severe cases (0.62 ± 0.58 vs. 0.71 ± 0.76 , $p = 0.01$), and right PI was also lower (1.06 ± 0.37 vs. 1.27 ± 1.78 , $p = 0.03$), which may indicate cerebral autoregulatory mechanisms attempting to maintain perfusion in response to systemic hypertension. But these values are in contrast to several studies that

state that higher level of RI was observed in severe pre-eclampsia cases.^{62,63} There were no significant differences between mild and severe pre-eclampsia groups in terms of right PSV, right PDV, and right EDV, suggesting that beyond a certain severity threshold, the cerebrovascular compensatory mechanisms reach a plateau.

Diagnostic Value of OAD Parameters

ROC analysis revealed RI (cut-off: 0.77, 83% sensitivity) and PI (cut-off: 1.21, 90% sensitivity) as reliable markers for pre-eclampsia. This shows that RI values below 0.77 suggest progression to severe PE. This is in close comparison to the cutoff value of 0.657 (sensitivity 73.3%, specificity 88.8%) defined by de Oliveira et al⁵⁶ in their Brazilian population. The higher sensitivity of RI and PI may be due to their direct correlation with increased cerebrovascular resistance and impaired vasodilation. PSV (cut-off: 35, 60% sensitivity) was less effective, while EDV (cut-off: 7, 75% sensitivity) showed moderate predictive ability. The limited predictive value of PSV may be attributed to individual hemodynamic variations, while increased variability in RI suggests altered cerebrovascular hemodynamics in pre-eclamptic patients, possibly due to persistent hypertension and endothelial dysfunction.

SUMMARY

Age Distribution

The most common age group among normotensive women was 30-34 years (40%), while in pre-eclamptic patients, 35.3% were below 30 years. This suggests that younger women may have a higher predisposition to pre-eclampsia, possibly due to endothelial dysfunction and an exaggerated inflammatory response.

Gestational Age (GA)

The majority of normotensive women had GA 35-39 weeks (63.5%), whereas pre-eclamptic women had a lower GA, with 53% between 30-34 weeks. This indicates a higher incidence of preterm delivery in pre-eclamptic patients, likely due to placental insufficiency and the need for early intervention.

Parity Distribution

Among normotensive women, 41.2% were para 1, whereas among pre-eclamptic patients, nulliparity was more common (35.3%). Nulliparous women are at a higher risk of developing pre-eclampsia due to immunological maladaptation and abnormal placentation.

Blood Pressure (BP)

- Systolic BP: Most normotensive women had 110-119 mmHg (40%), whereas pre-eclamptic patients predominantly had 160-179 mmHg (54.1%).
- Diastolic BP: Among normotensives, 44.7% had BP 70-79 mmHg, while in pre-eclamptic patients, 58.8% had 90-109 mmHg.
- The higher BP in pre-eclampsia is due to increased systemic vascular resistance, endothelial dysfunction, and an imbalance between vasodilatory and vasoconstrictive factors.

Edema

83.5% of pre-eclamptic patients had edema, compared to only 24.7% in normotensive women. The presence of edema in pre-eclampsia is linked to endothelial damage, increased capillary permeability, and fluid extravasation.

Hematological and Biochemical Parameters

- Hemoglobin levels were lower in pre-eclampsia (10.39 ± 1.99 g/dL) than in normotensive women (12.0 ± 11.9 g/dL), likely due to hemolysis and plasma volume expansion.
- Total count (TC) was significantly elevated in pre-eclampsia ($13.4 \pm 3.6 \times 10^3/\text{mm}^3$) compared to normotensives (121.0 ± 947.9 cells/ mm^3), suggesting an inflammatory state.
- Platelet count (PLT) was slightly lower in pre-eclampsia ($189.1 \pm 71.3 \times 10^3/\text{mm}^3$ vs. $193.6 \pm 64.8 \times 10^3/\text{mm}^3$), reflecting platelet consumption in microthrombi formation.
- Serum albumin levels were significantly higher in pre-eclamptic patients (0.96 ± 1.9 g/dL) compared to normotensive women (0.38 ± 0.48 g/dL), likely due to protein leakage and hepatic dysfunction.

Maternal and Neonatal Outcomes

- Preterm delivery was more frequent in pre-eclampsia (34.1% vs. 14.1% in normotensives), likely due to placental insufficiency.
- LSCS rate was higher in pre-eclampsia (70.6% vs. 55.3% in normotensives), often due to fetal distress and labor complications.
- Neonatal complications were more common in pre-eclampsia (44.7% vs. 21.2% in normotensive women).

- NICU admissions were required in 47% of pre-eclamptic neonates compared to 28.2% in normotensives, possibly due to IUGR and respiratory distress syndrome.

Ophthalmic Artery Doppler (OAD) Parameters

- Resistive Index (RI) was higher on the right in pre-eclampsia (0.73 ± 0.54 vs. 0.71 ± 0.21 , $p = 0.00$) but lower on the left (0.69 ± 0.65 vs. 0.71 ± 0.12 , $p = 0.01$).
- Pulsatility Index (PI) was significantly lower in pre-eclamptic patients (1.3 ± 0.62 and 1.24 ± 0.45) compared to normotensive controls (1.78 ± 0.56 and 1.58 ± 0.53 , $p = 0.00$), suggesting altered cerebral autoregulation.
- Pre-diastolic velocity (PDV) was significantly higher in pre-eclamptic patients for both right and left eyes ($p = 0.04$ and $p = 0.00$, respectively), possibly reflecting increased downstream resistance.
- End-diastolic velocity (EDV) was also significantly higher in pre-eclamptic women for both eyes.

ROC Curve Analysis

- Resistivity Index (RI) had an AUC of 0.83, with a cut-off of 0.77 and 83% sensitivity, making it a reliable marker for pre-eclampsia.
- The Pulsatility Index (PI) was even more effective, with an AUC of 0.90, a cut-off of 1.21, and 90% sensitivity, indicating significant cerebrovascular alterations.
- Peak Systolic Velocity (PSV) had a cut-off of 35 cm/sec but only 60% sensitivity, making it a less effective standalone marker.
- End-diastolic velocity (EDV) had a cut-off of 7 cm/sec and 75% sensitivity, suggesting moderate predictive ability.

Box Plot Analysis

- Resistivity Index (RI) Box Plot: Pre-eclamptic patients had lower RI values, indicating altered blood flow resistance and greater variability, which may reflect disease severity.
- Pulsatility Index (PI) Box Plot: Normotensive individuals had higher and more variable PI, while pre-eclamptic patients had more stable but lower values, signifying reduced cerebrovascular efficiency.
- End-Diastolic Velocity (EDV) Box Plot: There was a greater range of EDV values in pre-eclampsia, with some outliers showing extreme variations, which might suggest underlying circulatory dysfunction.

Comparison of Mild and Severe Pre-Eclampsia

- Severe pre-eclampsia had significantly higher SBP (179.34 ± 22.53 mmHg) and DBP (110 ± 15.48 mmHg) compared to mild pre-eclampsia (148.78 ± 8.65 mmHg and 98.23 ± 5.08 mmHg, $p < 0.05$).
- Right RI was lower in severe cases (0.62 ± 0.58 vs. 0.71 ± 0.76 , $p = 0.01$), while Right PI was also reduced (1.06 ± 0.37 vs. 1.27 ± 1.78 , $p = 0.03$), indicating more severe cerebral vascular alterations.
- No significant differences were observed in PSV, PDV, and EDV between mild and severe cases.

CONCLUSION

This study highlights the significant alterations in maternal ophthalmic artery Doppler parameters in pre-eclamptic women compared to normotensive pregnant women. Increased resistance in the right ophthalmic artery and lower pulsatility indices suggest cerebrovascular dysfunction and impaired autoregulation in pre-eclampsia. The study also demonstrates that resistivity index and pulsatility index serve as reliable markers for predicting the severity of pre-eclampsia, with lower RI values indicating disease progression. Additionally, pre-eclamptic patients exhibited higher rates of adverse maternal and neonatal outcomes, including preterm delivery, increased cesarean section rates, and neonatal complications requiring NICU admission. Despite its limitations, this study reinforces the potential role of ophthalmic artery Doppler as a non-invasive tool for assessing cerebrovascular changes in pre-eclampsia and aiding in early identification of high-risk patients. Further large-scale, multicenter studies are needed to validate these findings and explore their clinical applicability in routine obstetric care.

LIMITATIONS

- Being a single-centre study, its findings may not be generalizable to a broader population.
- The small sample size reduces statistical power and may limit the robustness of the conclusions.
- The absence of longitudinal follow-up prevents the assessment of postpartum changes in Doppler parameters.
- Potential confounding factors, such as comorbidities and medication use, were not accounted for, which may have influenced the results.
- Neonatal outcomes were not extensively evaluated due to a lack of detailed follow-up.

BIBLIOGRAPHY

1. Olatunji, R.B. et al. (2015) Maternal ophthalmic artery Doppler velocimetry in pre-eclampsia in Southwestern Nigeria: I.J.W.H., International Journal of Women's Health. Dove Press journal.
Available at: <https://doi.org/10.2147/IJWH.S86314> (Accessed: February 4, 2023).
2. Barbosa Alexandre Simões et al. (2010) "Ophthalmic artery-resistive index and evidence of over perfusion-related encephalopathy in severe pre-eclampsia," Hypertension, 55(1), pp. 189–193. Available at:
<https://doi.org/10.1161/hypertensionaha.109.143586>.
3. Sarno, M. et al. (2020) "Ophthalmic Artery Doppler in the prediction of pre-eclampsia at 35–37 weeks' gestation," Ultrasound in Obstetrics & Gynecology, 56(5), pp. 717–724. Available at: <https://doi.org/10.1002/uog.22184>.
4. Kane, S.C., Brennecke, S.P. and da Silva Costa, F. (2016) "Ophthalmic Artery Doppler Analysis: A window into the cerebrovasculature of women with pre-eclampsia," Ultrasound in Obstetrics & Gynecology, 49(1), pp. 15–21.
Available at: <https://doi.org/10.1002/uog.17209>.
5. Melo, P. et al. (2022) "Ophthalmic artery doppler in the complementary diagnosis of pre-eclampsia: A systematic review and meta-analysis." Available at:
<https://doi.org/10.21203/rs.3.rs-2267202/v1>.
6. Phipps E, Prasanna D, Brima W, Jim B. Preeclampsia: updates in pathogenesis, definitions, and guidelines. Clinical Journal of the American Society of Nephrology. 2016 Jun 1;11(6):1102-13.

7. Tranquilli AL. Introduction to ISSHP new classification of preeclampsia. *Pregnancy Hypertension: An International Journal of Women's Cardiovascular Health*. 2013 Apr 1;3(2):58-9.
8. Von Dadelszen P, Magee LA, Roberts JM. Subclassification of preeclampsia. *Hypertension in pregnancy*. 2003 Jan 1;22(2):143-8.
9. Tanner MS, Davey MA, Mol BW, Rolnik DL. The evolution of the diagnostic criteria of preeclampsia-eclampsia. *American Journal of Obstetrics and Gynecology*. 2022 Feb 1;226(2):S835-43.
10. Abalos E, Cuesta C, Grosso AL, Chou D, Say L. Global and regional estimates of preeclampsia and eclampsia: a systematic review. *European journal of obstetrics & gynecology and reproductive biology*. 2013 Sep 1;170(1):1-7.
11. Macedo TC, Montagna E, Trevisan CM, Zaia V, de Oliveira R, Barbosa CP, Laganà AS, Bianco B. Prevalence of preeclampsia and eclampsia in adolescent pregnancy: A systematic review and meta-analysis of 291,247 adolescents worldwide since 1969. *European Journal of Obstetrics & Gynecology and Reproductive Biology*. 2020 May 1;248:177-86.
12. Minire A, Mirton M, Imri V, Lauren M, Aferdita M. Maternal complications of preeclampsia. *Med Arch*. 2013 Oct;67(5):339-41.
13. NISELL H, PALM K, WOLFF K. Prediction of maternal and fetal complications in preeclampsia. *Acta obstetricia et gynecologica Scandinavica*. 2000 Jan;79(1):19-23.
14. de Souza Rugolo LM, Bentlin MR, Trindade CE. Preeclampsia: effect on the fetus and newborn. *NeoReviews*. 2011 Apr 1;12(4):e198-206.
15. Backes CH, Markham K, Moorehead P, Cordero L, Nankervis CA, Giannone PJ. Maternal preeclampsia and neonatal outcomes. *Journal of pregnancy*. 2011;2011(1):214365.

16. Ganesh KS, Unnikrishnan B, Nagaraj K, Jayaram S. Determinants of pre-eclampsia: a case–control study in a district hospital in South India. *Indian journal of community medicine*. 2010 Oct 1;35(4):502-5.
17. Agrawal S, Walia G. Prevalence and risk factors for symptoms suggestive of pre-eclampsia in Indian women. *J Women’s Health*. 2014 Oct;3(6):2-9.
18. Duckitt K, Harrington D. Risk factors for pre-eclampsia at antenatal booking: systematic review of controlled studies. *Bmj*. 2005 Mar 10;330(7491):565.
19. Vaibhav, Shandilya., Sandhya, Rani. 1. Preeclampsia: Prevalence, Risk Factors, and Impact on Mother and Fetus. *Indian journal of cardiovascular disease in women*, (2023). doi: 10.25259/ijcdw_32_2023.
20. Anoop, N., Tandur., Anju, Kuriakose., Samuel, K., Laldinpuia., Gita, Nataraj., K, Lokeshwari. 3. Assessment of prevalence and risk factors of pre-eclampsia and eclampsia in tertiary care hospital. *International journal of reproduction, contraception, obstetrics and gynecology*, (2024). doi: 10.18203/2320-1770.ijrcog20240128.
21. Priya, Das., Tanu, Das., Partha, Pratim, Das., Tamal, Roy. 2. An association of deficiencies in balanced dietary practices and inadequate iron and folic acid supplement’s intake during pregnancy and increasing risk of pre-eclampsia or eclampsia among Indian women. *PLOS global public health*, (2024). doi: 10.1371/journal.pgph.0001633.
22. Jigisha, Chauhan., Sejal, M., Patel. 5. Study of fetomaternal outcome in pre-eclampsia at tertiary care centres, South Gujarat. *International journal of reproduction, contraception, obstetrics and gynecology*, (2023). doi: 10.18203/2320-1770.ijrcog20231558.

23. Burton GJ, Redman CW, Roberts JM, Moffett A. Pre-eclampsia: pathophysiology and clinical implications. *Bmj*. 2019 Jul 15;366.
24. Williams DJ, De Swiet M. The pathophysiology of pre-eclampsia. *Intensive care medicine*. 1997 Jun 1;23(6):620.
25. Uzan J, Carbonnel M, Piconne O, Asmar R, Ayoubi JM. Pre-eclampsia: pathophysiology, diagnosis, and management. *Vascular health and risk management*. 2011 Jul 19;467-74.
26. Zeeman GG. Neurologic complications of pre-eclampsia. In *Seminars in perinatology* 2009 Jun 1 (Vol. 33, No. 3, pp. 166-172). WB Saunders.
27. Thomas SV. Neurological aspects of eclampsia. *Journal of the neurological sciences*. 1998 Feb 18;155(1):37-43.
28. Radha Bai Prabhu T. Serious visual (ocular) complications in pre-eclampsia and eclampsia. *The Journal of Obstetrics and Gynecology of India*. 2017 Oct;67:343-8.
29. Miller EC, Vollbracht S. Neurology of preeclampsia and related disorders: an update in neuro-obstetrics. *Current pain and headache reports*. 2021 Jun;25:1-2.
30. Oehm E, Hetzel A, Els T, Berlis A, Keck C, Will HG, Reinhard M. Cerebral hemodynamics and autoregulation in reversible posterior leukoencephalopathy syndrome caused by pre-/eclampsia. *Cerebrovascular diseases*. 2006;22(2-3):204-8.
31. Hammer ES, Cipolla MJ. Cerebrovascular dysfunction in preeclamptic pregnancies. *Current hypertension reports*. 2015 Aug;17:1-8.
32. Zunker P, Ley-Pozo J, Louwen F, Schuierer G, Holzgreve W, Ringelstein EB. Cerebral hemodynamics in pre-eclampsia/eclampsia syndrome. *Ultrasound in Obstetrics and Gynecology: The Official Journal of the International Society of Ultrasound in Obstetrics and Gynecology*. 1995 Dec 1;6(6):411-5.

33. Lopez-Mendez MA, Martinez-Gaytan V, Cortes-Flores R, Ramos-Gonzalez RM, Ochoa-Torres MA, Garza-Veloz I, Martinez-Acuña MI, Badillo-Almaraz JI, Martinez-Fierro ML. Doppler ultrasound evaluation in preeclampsia. BMC research notes. 2013 Dec;6:1-6.
34. O'Gorman N, Nicolaides KH, Poon LC. The use of ultrasound and other markers for early detection of preeclampsia. Women's Health. 2016 Mar;12(2):199-207.
35. Apollon KM, Robinson JN, Schwartz RB, Norwitz ER. Cortical blindness in severe preeclampsia: computed tomography, magnetic resonance imaging, and single-photon-emission computed tomography findings. Obstetrics & Gynecology. 2000 Jun 1;95(6 Part 2):1017-9.
36. Dahmus MA, Barton JR, Sibai BM. Cerebral imaging in eclampsia: magnetic resonance imaging versus computed tomography. American journal of obstetrics and gynecology. 1992 Oct 1;167(4):935-41.
37. Jindal MA, Gaikwad HS, Hasija BD, Vani K. Comparison of neuroimaging by CT and MRI and correlation with neurological presentation in eclampsia. International Journal of Reproduction, Contraception, Obstetrics and Gynecology. 2013 Mar 1;2(1):84.
38. Belfort MA, Giannina G, Herd JA. Transcranial and orbital Doppler ultrasound in normal pregnancy and preeclampsia. Clinical obstetrics and gynecology. 1999 Sep 1;42(3):479.
39. Diniz AL, Meneses VF, Freitas MA, Paes MM, Naves WU, Sass N. Performance of ophthalmic artery Doppler velocimetry in the complementary diagnosis of preeclampsia. The Journal of Maternal-Fetal & Neonatal Medicine. 2022 Dec 12;35(25):9078-85.

40. Michalinos A, Zogana S, Kotsiomititis E, Mazarakis A, Troupis T. Anatomy of the ophthalmic artery: a review concerning its modern surgical and clinical applications. *Anatomy Research International*. 2015;2015(1):591961.
41. Tatemichi TK, Chamorro A, Petty GW, Khandji A, Oropeza LA, Duterte DI, Mohr JP. Hemodynamic role of ophthalmic artery collateral in internal carotid artery occlusion. *Neurology*. 1990 Mar;40(3_part_1):461-.
42. Maulik D, Lees CC, editors. *Doppler ultrasound in obstetrics and gynecology*. Heidelberg: Springer; 2005 Aug 3.
43. Barnett SB, Maulik D. Guidelines and recommendations for safe use of Doppler ultrasound in perinatal applications. *Journal of Maternal-Fetal Medicine*. 2001 Jan 1;10(2):75-84.
44. Dilek TU. Doppler Ultrasound and its Use in Obstetrics. *Fetal Heart: Screening, Diagnosis & Intervention*. 2019 Aug 31:124.
45. Eastwood KA, Mohan AR. Imaging in pregnancy. *The Obstetrician and Gynaecologist*. 2019 Aug 7.
46. Shreya, Shetty., M., Siddappa., Praveen, Ramegowda., Shashwat, Anand. 1. Ophthalmic Artery Doppler as a Reliable Tool for Screening and Diagnosing Preeclampsia in a Rural South Indian Population. *International journal of science and research*, (2024). doi: 10.21275/sr24513152328.
47. T., Mansukhani., A., Wright., A., Arechvo., A., Laich., Manuel, J., Fernández, Iglesias., Marietta, Charakida., K., H., Nicolaides. 4. Ophthalmic artery Doppler at 36 weeks' gestation in prediction of pre-eclampsia: validation and update of previous model. *Ultrasound in Obstetrics & Gynecology*, (2024). doi: 10.1002/uog.27464.

48. E., R., Selima., Ahmed, Magdy, Abar., Basma, Abdel, Moneim, Dessouky. 5. Role of Ophthalmic Artery Doppler in Prediction of Preeclampsia. The Egyptian Journal of Hospital Medicine, (2022). doi: 10.21608/ejhm.2022.231664.
49. Mamta, Bhushan, Singh. 2. Evaluation of Maternal Ophthalmic Artery Doppler Indices and Its Correlation with Mean Arterial Blood Pressure in Pregnant Indian Women: A Cross-Sectional Observational Study. European journal of medical and health sciences, (2024). doi: 10.24018/ejmed.2024.6.5.2190.
50. Leonardo, Roever., Fabricio, da, Silva, Costa., Daniel, L., Rolnik., Angélica, Lemos, Debs, Diniz. 6. Ophthalmic artery Doppler in the complementary diagnosis of preeclampsia: a systematic review and meta-analysis. BMC Pregnancy and Childbirth, (2023). doi: 10.1186/s12884-023-05656-9.
51. Menêses VFS de C. Pontos de corte dos índices dopplervelocimétricos da artéria oftálmica para diagnóstico da pré-eclâmpsia: nova abordagem. 2020 Jun 17;
52. Adlakha E, Khanijo V, Unni J, Bapat A, Thakar S. Predictive value of ophthalmic artery doppler in pre-eclampsia development. International journal of reproduction, contraception, obstetrics and gynecology. 2024 Nov 28;13(12):3691–701.
53. Gyokova EH, Hristova-Atanasova E, Iskrov G. Preeclampsia Management and Maternal Ophthalmic Artery Doppler Measurements between 19 and 23 Weeks of Gestation. Journal of Clinical Medicine. 2024 Feb 7;
54. Ananth CV, Keyes KM, Wapner RJ. Pre-eclampsia rates in the United States, 1980–2010: age-period-cohort analysis. BMJ. 2013;347: f6546.
55. Kasiulevicius V, Sapoka V, Filipaviciute R. Sample size calculation in epidemiological studies. Gerontologija. 2006;7:225–231.

56. Ohno Y, Kawai M, Wakahara Y, Kitagawa T, Kakiyama M, Arii Y. Ophthalmic artery velocimetry in normotensive and pre-eclamptic women with or without photophobia. *Obstet Gynecol.* 1999;94:361–363.
57. Takata M, Nakatsuka M, Kudo T. Differential blood flow in uterine, ophthalmic, and brachial arteries of pre-eclamptic women. *Obstet Gynecol.* 2002;100:931–938.
58. de Oliveira CA, Moreira de Sa RA, Velarde LGC, da Silva FC, do Vale FA, Netto HC. Change in ophthalmic artery Doppler indices in hypertensive disorders during pregnancy. *J Ultrasound Med.* 2013;32:609–616.
59. Lieb WE, Cohen SM, Merton DA, Shields JA, Mitchell DG, Goldberg BB. Color Doppler imaging of the eye and orbit. *Arch Ophthalmol.* 1991;103:527–531.
60. Hata T, Senoh D, Hata K, Kitao M. Ophthalmic artery velocimetry in pregnant women. *Lancet.* 1992;340:182–183.
61. Diniz AL, Moron AF, Santos MC, Sass N, Pires CR, Debs CL. Ophthalmic artery Doppler as a measure of severe pre-eclampsia. *Int J Gynaecol Obstet.* 2008;100:216–220.
62. Carneiro RS, Sass N, Diniz AL, Souza EV, Torloni MR, Moron AF. Ophthalmic artery Doppler velocimetry in healthy pregnancy. *Int J Gynecol Obstet.* 2008;100:211–215.
63. Nakatsuka M, Takata M, Tada K, Kudo T. Effect of a nitric oxide donor on the ophthalmic artery flow velocity waveform in pre-eclamptic women. *J Ultrasound Med.* 2002;21:309–313.

ANNEXURES

CONSENT FORM

BLDE. (DEEMED TO BE UNIVERSITY)

S.H.R.I. B.M.PATIL MEDICAL COLLEGE HOSPITAL AND RESEARCH CENTER, BIJAPUR-586103

INFORMED CONSENT FOR PARTICIPATION IN DISSERTATION/RESEARCH

I, the undersigned, _____, D/O W/O _____, aged ____ years, ordinarily resident of _____ do hereby state/declare that Dr SHARANABASAVA S KULKARNI of Shri. B. M. Patil Medical College Hospital and Research Centre have examined me thoroughly on _____ at _____ (place), and it has been explained to me in my own language about the intervention being performed on me, its progression and possible complications. Further, Dr Sharanabasava S Kulkarni informed me that he/she is conducting a dissertation/research titled "PROSPECTIVE CASE CONTROL STUDY ON MATERNAL OPHTHALMIC ARTERY DOPPLER VELOCIMETRY IN EVALUATION OF HEMODYNAMICS IN PRE ECLAMPSIA." under the guidance of Dr.Shreedevi Kori, requesting my participation in the study. The doctor has also informed me that adverse results may be encountered during this procedure. Among the above complications, most of them are treatable but are not anticipated; hence there is a chance of aggravation of my condition, and in rare circumstances, it may prove fatal despite the anticipated diagnosis and best treatment made available. Further, the Doctor has informed me that my participation in this study would help in the evaluation of the results of the study, which is a useful reference to the treatment of other similar cases shortly, and also, I may benefit from getting relieved of suffering or cure of the disease I am suffering.

The doctor has also informed me that information given by me, observations made, photographs, and video graphs taken upon me by the investigator will be kept secret and will not be assessed by a person other than my legal hirer or me except for academic purposes. The Doctor did inform me that though my participation is purely voluntary, based on the information I gave, I can ask for any clarification during the course of treatment/study related to diagnosis, the procedure of treatment, the result of treatment, or prognosis. At the same time, I have been informed that I can withdraw from my participation in this study at any time

if I want, or the investigator can terminate me from the study at any time study but not the procedure of treatment and follow-up unless I request to be discharged. After understanding the nature of the dissertation or research, the diagnosis made, mode of treatment, I, the undersigned Smt _____, under my fully conscious state of mind, agree to participate in the said research/dissertation.

Date:

Signature of the patient:

Place:

Signature of Doctor:

B.L.D.E (DEEMED TO BE UNIVERSITY)**ಶ್ರೀ ಬಿ.ಎಂ.ಪಟ್ಟೇಲ್ ಮೆಡಿಕಲ್ ಕಾಲೇಜು, ಆಸ್ಪತ್ರೆ ಮತ್ತು ಸಂಶೋಧನಾ ಕೇಂದ್ರ, ವಿಜಯಪುರ-586103****ಪ್ರಬಂಧ/ಸಂಶೋಧನೆಯಲ್ಲಿ ಪಾಲ್ಗೊಳ್ಳಲು ಮಾಹಿತಿ ಪಡೆದ ಸಮ್ಮತಿ**

ನಾನು, ಕೆಳಗಿನವರು _____ ಸಹಿಯಿಟ್ಟವರು, ಮಗ/ಮಗಳು/ಪತ್ನಿಯ _____ ವಯಸ್ಸು _____ ವರ್ಷಗಳು, ಸಾಮಾನ್ಯವಾಗಿ ನಿವಾಸಿಸುವ ಸ್ಥಳದ ಹೆಸರು _____, ಇಲ್ಲಿ ಹೇಳಿದ್ದೇನೆ/ಘೋಷಿಸುತ್ತೇನೆ ಡಾಕ್ಟರ್ ಹೆಸರು _____ ಅವರು ಆಸ್ಪತ್ರೆ ಹೆಸರು _____ ಅವರು ನನ್ನನ್ನು ಪೂರ್ಣವಾಗಿ ಪರೀಕ್ಷಿಸಿದರು ದಿನಾಂಕದಲ್ಲಿ _____ ಸ್ಥಳ ಹೆಸರು _____ ಮತ್ತು ನನಗೆ ನನ್ನ ಭಾಷೆಯಲ್ಲಿ ವಿವರಿಸಲಾಗಿದೆ ನಾನು ಒಂದು ರೋಗ (ಸ್ಥಿತಿ) ಅನುಭವಿಸುತ್ತಿದ್ದೇನೆ. ಮುಂದುವರಿದು ಡಾಕ್ಟರ್ ನನಗೆ ತಿಳಿಸಿದ್ದಾರೆ ಅವರು ಒಂದು ಪದ್ಧತಿ/ಸಂಶೋಧನೆ ನಡೆಸುತ್ತಿದ್ದಾರೆ ಶೀರ್ಷಿಕೆಯುಳ್ಳ _____ ಡಾಕ್ಟರ್ _____ ಮಾರ್ಗದರ್ಶನದಲ್ಲಿ ನನ್ನ ಪಾಲ್ಗೊಳ್ಳುವಿಕೆಯನ್ನು ಕೇಳಿದ್ದಾರೆ ಅಧ್ಯಯನದಲ್ಲಿ.

ಡಾಕ್ಟರ್ ನನಗೆ ಇದನ್ನು ಕೂಡಾ ತಿಳಿಸಿದ್ದಾರೆ ಈ ಕ್ರಮದ ನಡೆವಳಿಕೆ ಪ್ರತಿಕೂಲ ಫಲಿತಾಂಶಗಳನ್ನು ಎದುರಿಸಬಹುದು. ಮೇಲೆ ಹೇಳಿದ ಪ್ರಕಟಣೆಗಳಲ್ಲಿ, ಅಧಿಕಾಂಶವು ಚಿಕಿತ್ಸಿಸಬಹುದಾದರೂ ಅದನ್ನು ನಿರೀಕ್ಷಿಸಲಾಗುತ್ತಿಲ್ಲ ಆದ್ದರಿಂದ ನನ್ನ ಸ್ಥಿತಿಯ ಹಿರಿದಾಗುವ ಅವಕಾಶವಿದೆ ಮತ್ತು ಅಪರೂಪದ ಸಂದರ್ಭಗಳಲ್ಲಿ ಅದು ಮರಣಕಾರಕವಾಗಿ ಪರಿಣಮಿಸಬಹುದು ಹೊಂದಿದ ರೋಗನಿರ್ಧಾರ ಮತ್ತು ಯಥಾಶಕ್ತಿ ಚಿಕಿತ್ಸೆ ಮಾಡಲು ಹೊಂದಿದರೂ. ಮುಂದುವರಿದು ಡಾಕ್ಟರ್ ನನಗೆ ತಿಳಿಸಿದ್ದಾರೆ ನನ್ನ ಪಾಲ್ಗೊಳ್ಳುವಿಕೆ ಈ ಅಧ್ಯಯನದ ಫಲಿತಾಂಶಗಳ ಮೌಲ್ಯಮಾಪನದಲ್ಲಿ ಸಹಾಯಕವಾಗುತ್ತದೆ ಇತರ ಸಮಾನ ಪ್ರಕರಣಗಳ ಚಿಕಿತ್ಸೆಗೆ ಉಪಯುಕ್ತ ಉಲ್ಲೇಖವಾಗಿದೆ, ಮತ್ತು ನಾನು ಅನುಭವಿಸುವ ರೋಗದಿಂದ ವಿಮುಕ್ತಿ ಅಥವಾ ಗುಣಮುಖಗೊಳ್ಳುವಲ್ಲಿ ನನಗೆ ಪ್ರಯೋಜನವಾಗಬಹುದು.

ಡಾಕ್ಟರ್ ನನಗೆ ಇದನ್ನು ಕೂಡಾ ತಿಳಿಸಿದ್ದಾರೆ ನನ್ನಿಂದ ನೀಡಿದ ಮಾಹಿತಿ, ಮಾಡಿದ ಪರಿಶೀಲನೆಗಳು / ಫೋಟೋಗ್ರಾಫ್‌ಗಳು / ವೀಡಿಯೋ ಗ್ರಾಫ್‌ಗಳು ನನ್ನ ಮೇಲೆ ತೆಗೆದುಕೊಳ್ಳಲಾಗುವ ಅನ್ವೇಷಕರು ರಹಸ್ಯವಾಗಿ ಇಡುವರು ಮತ್ತು ನಾನು ಅಥವಾ ನನಗೆ ಕಾನೂನು ದೃಷ್ಟಿಯಲ್ಲಿ ಸಂಬಂಧಿತರನ್ನು ಹೊರತುಪಡಿಸಿ ಇತರ ವ್ಯಕ್ತಿಯಿಂದ ಮೌಲ್ಯಮಾಪನ ಮಾಡಲಾಗುವುದಿಲ್ಲ. ಡಾಕ್ಟರ್ ನನಗೆ ತಿಳಿಸಿದ್ದಾರೆ ನನ್ನ ಪಾಲ್ಗೊಳ್ಳುವಿಕೆ ಶುದ್ಧವಾಗಿ ಸ್ವೇಚ್ಛಾಯಿತ, ನನ್ನಿಂದ ನೀಡಿದ ಮಾಹಿತಿಯ ಆಧಾರದ ಮೇಲೆ, ಚಿಕಿತ್ಸೆ / ಅಧ್ಯಯನದ ಸಂಬಂಧದಲ್ಲಿ ರೋಗನಿರ್ಧಾರ, ಚಿಕಿತ್ಸೆಯ ವಿಧಾನ, ಚಿಕಿತ್ಸೆಯ ಫಲಿತಾಂಶ ಅಥವಾ ಆ ಭವಿಷ್ಯದ ಪ್ರವೃತ್ತಿಗಳು ಬಗ್ಗೆ ಯಾವುದೇ ಸ್ಪಷ್ಟತೆ ಕೇಳಬಹುದು. ಅದೇ ಸಮಯದಲ್ಲಿ ನನಗೆ ತಿಳಿಸಲಾಗಿದೆ ನಾನು ಯಾವುದೇ ಸಮಯದಲ್ಲಿ ಈ ಅಧ್ಯಯನದಲ್ಲಿ ನನ್ನ ಪಾಲ್ಗೊಳ್ಳುವಿಕೆಯನ್ನು ನಿಲ್ಲಿಸಬಹುದು ನಾನು ಬಯಸಿದರೆ ಅಥವಾ ಅನ್ವೇಷಕರು ಅಧ್ಯಯನದಿಂದ ಯಾವುದೇ ಸಮಯದಲ್ಲಿ ನನ್ನನ್ನು ನಿಲ್ಲಿಸಬಹುದು.

ಪ್ರಬಂಧ ಅಥವಾ ಸಂಶೋಧನೆಯ ಸ್ವಭಾವ, ಮಾಡಿದ ರೋಗನಿರ್ಧಾರ ಮತ್ತು ಚಿಕಿತ್ಸೆಯ ವಿಧಾನವನ್ನು ಅರ್ಥಮಾಡಿಕೊಂಡು, ನಾನು ಕೆಳಗಿನ ಶ್ರೀ / ಶ್ರೀಮತಿ _____ ನನ್ನ ಪೂರ್ಣವಾದ ಪ್ರಜ್ಞೆಯ ಸ್ಥಿತಿಯಲ್ಲಿ ಹೇಳಿದ ಸಂಶೋಧನೆ / ಪ್ರಬಂಧದಲ್ಲಿ ಪಾಲ್ಗೊಳ್ಳಲು ಒಪ್ಪುತ್ತೇನೆ.

ರೋಗಿಯ ಸಹಿ

ಡಾಕ್ಟರನ ಸಹಿ

ಸಾಕ್ಷಿಗಳು

1)

2)

PERFORMA

“PROSPECTIVE CASE-CONTROL STUDY ON MATERNAL OPHTHALMIC ARTERY DOPPLER VELOCIMETRY IN EVALUATION OF PRE-ECLAMPSIA”

NAME:		DATE OF ADMISSION:	
AGE/SEX:		PHONE NUMBER:	
IP NUMBER		ADDRESS:	

CHIEF COMPLAINTS:

ANY IMMINENT SIGNS :

OBSTETRIC HISTORY:

LAST MENSTRUAL PERIOD:
DELIVERY:

PERIOD OF GESTATION:

A.N.C.: 1ST TRIMESTER:

2ND TRIMESTER:

3RD TRIMESTER:

PAST HISTORY:

GENERAL PHYSICAL EXAMINATION:

MARITAL HISTORY:

EXPECTED DATE OF

PULSE:

BLOOD PRESSURE:

PALLOR:

BREAST:

ICTERUS:

SPINE:

CYANOSIS:

THYROID:

CLUBBING:

LYMPHADENOPATHY:

EDEMA:

CARDIOVASCULAR SYSTEM:

RESPIRATORY SYSTEM:

PER ABDOMEN:

INVESTIGATIONS:

CBC		U/R		LFT		RFT		OTHERS
HB		ALB		TB		UREA		UA
TC		SUGAR		DB		CREAT		
PLT		RBC		SGOT		NA		
				SGPT		K		
				ALP		CL		

- MATERNAL OPHTHALMIC ARTERY DOPPLER REPORT:

	<u>RIGHT</u>	<u>LEFT</u>
RESISTIVITY INDEX		
PULSATILITY INDEX		
PEAK SYSTOLIC VELOCITY		
PEAK DIASTOLIC VELOCITY		
END-DIASTOLIC VELOCITY		

OBSTETRIC OUTCOME:

PRE-TERM /TERM

VAGINAL DELIVERY/ LSCS

NEONATAL OUTCOME

Baby details

- Gender:
- Date of delivery:
- Time of delivery:
- Birth weight:
- APGAR Score:
- Fetal complication
- NICU ADMISSION = YES /NO

MASTERCHART

NAME	AGE	IP NUMBER	ANY/IMMINENT SIGNS	OBS HISTORY	PG	PAST HISTORY	PR(BPM)	BP(MM HG)	EDEMA	HB TC	PLT	U/L	TB	DB	SGOT	SGPT	ALP	UREA	CREAT	RI	PI	PSV	PDV	EDV	RI	PI	PSV	PDV	EDV	TERM	LSCS	NEONATAL COMPLICATION	NICU ADMISSION			
POOJA	22	123055		0 G3P11	38		0	88	110	70	0	115	1209	196								0.84	241	442	7	5.43					1	0		0		
SWATI	28	990692		0 PRMGA/AVDA	38		0	78	110	70	0	104	851	172								0.79	139	188	52	5.29	0.72	1.4	20.01	5.3	5.32		0		0	
AKSHITHA	23	155606		1 PRMGA/AVDA	37		0	84	140	90	1	118	1376	159	1	0.3	0.1	25	15	228	16	0.5	0.61	134	39.29	154	15.43	0.63	108	38.6	15.2	15.6	1	1		0
SHRUTI	22	194302		0 PRMGA/AVDA	37		0	86	130	90	0	121	85	162								0.61	139	184.5	6.8	6.84	0.64	12	16.01	6.6	6.8		0		1	
DEEPA	22	1002		0 G3P11A1	38		0	72	100	60	0	86	116	269								0.66	132	22.9	7.8	7.84	0.7	13.8	22.6	7.9	7.8		1		0	
BRAGYASHREE	20	229437		1 PRMGA/AVDA	31		0	90	150	100	0	112	17.8	197	1	0.3	0.1	21	14	169	12	0.5	0.57	0.96	21.32	9.07	9.08	0.6	0.95	22.4	9.05	9.85	0	1		1
JYOTHI	22	232326		1 PRMGA/AVDA	41		0	120	150	100	1	11.9	21	180	1	0.4	0.2	17	55	13	0.8	0.6	113	27	10.9	11	0.62	132	29	11	11.3		1	1		
MAHANANDA	22	226999		0 PRMGA/AVDA	41		0	82	160	90	1	104	121	251	1	0.7	0.3	44	25	216	14	0.4	0.62	133	22.4	8.6	8.51	0.64	136	21.1	8.7	8.4	1	1		0
SAVITRI	21	237758		0 PRMGA/AVDA	41		0	86	130	80	0	9.8	171	277								0.67	101	43	14.8	14.5	0.66	112	41.7	14.3	14.2		1	0	0	
BASAMMA	29	237663		0 G3P12	39		0	80	120	70	0	9.8	8	136								0.67	111	42	13.66	11.9	0.66	12	41	13.46	13.01		0		1	
PREETI	19	237672		0 G3P11	38		0	86	130	70	0	121	10.24	211								0.84	259	371	5.86	5.85	0.82	26	36.5	5.68	5.8		1	0	0	
KAVYA	24			0 PRMGA/AVDA	41		0	86	120	80	0	13	9	230								0.7	151	43.2	131	13.15	0.71	16	40.2	13.3	13.2		1	0	0	
ASHWINI	24			0 G3P12	37		0	88	130	90	0	112	10.2	160	1	0.4	0.2	0.2	30	42	12	0.6	0.64	128	23.7	8.7	8.57	0.66	121	22.6	8.4	8.5	1	1		0
MAYAKKA	23			0 G3P12	36		0	82	110	70	0	8.9	101	201								0.8	206	31.7	6.4	6.5	0.81	233	30.8	6.5	6.4	0	0		1	
BRADYA				0 G3P11	35		0	86	120	70	0	11.2	8.8	164	1							0.76	212	30.1	6.4	6.6	0.78	202	29	6.9	7.2	0	0		1	
SONU	26	1082		0 G3P12	39		0	78	120	80	0	11.1	11.4	186								0.9	2.86	35.4	5.86	6.2	0.86	2.6	33.2	5.4	7.9		1	1	0	
DANAMMA	25			0 G3P11A1	38		0	86	120	80	0	11.2	9.4	14								0.86	2.4	18.8	6.8	7.4	0.84	29	38.6	7.1	8.1		1	1	0	
AARTI	20	466		0 G3P11	42		0	86	110	70	0	121	6.8	168								0.84	31	35.1	3.6	7.8	0.86	34	33.2	3.4	7.4		1	1	0	
SWATI	24	1068		0 PRMGA/AVDA	40		0	84	130	70	0	9.8	111	186								0.79	34	38.1	3.8	8.2	0.8	3.6	36.9	3.6	8.1		1	1	0	
KALAMMA	24	271782		0 G3P12	37		0	86	120	80	0	10.5	9.25	222								0.84	2.3	44	71	7.2	0.86	2.2	42	7.8	8.1		1	1	0	
LAXMI	25	265267		0 G4P3	41		0	80	110	80	0	10.8	11.2	146								0.68	134	23	7.9	7.9	0.7	14.8	24	7.8	8.2		1	0	0	
POOJA	24	264855		0 PRMGA/AVDA	38		0	80	120	80	0	14.2	8700	259	1							0.77	1.4	20.1	5.4	5.6	0.76	1.5	21	5.6	5.8		1	1	0	
BHISMILI	18	259372		0 PRMGA/AVDA	40		0	94	110	80	0	10.6	145.1	236								0.84	2.6	37	61	6.2	0.82	24	35	6.2	6.2		1	1	1	
POOJA	23	1115460		0 G3P11A1	39		0	86	130	0	0	9.6	145.6	152								0.7	152	43.1	132	13.4	0.68	16	42.6	14.2	14.6		1	0	0	
RAJESHWARI	26	276133		0 G4P2A1	37		0	88	180	100	1	9.8	1261	182	1	0.6	0.2	3.4	16	271	22	0.8	0.57	0.96	22.4	9.8	9.6	0.54	0.8	24.3	9.9	8.6	0	1	0	0
KALAVATI	24	266025		0 G3P12	37		0	84	120	80	0	10.8	131	183								0.72	1.4	19.86	5.2	5.4	0.77	1.8	22.3	5.6	5.5	1	1		1	
SHIPA	23	274266		0 PRMGA/AVDA	39		0	86	110	70	0	10.8	14.8	231								0.66	241	44.2	7.02	0.79	25	42.2	6.9	7.01		1	0	0		
FARANA	27	183474		0 G3P12	40		0	88	120	80	0	14.2	8700	259	1							0.66	134	231	7.9	7.92						1	1	0	0	
JYOTHI	24	274876		0 G3P11	38		0	88	110	70	0	11.2	5.4	264	1							0.72	1.4	34	8.7	8.76	0.72	16	32.1	19.8	8.7		0	0	0	
SANGEETHA	22	257690		0 PRMGA/AVDA	41		0	98	110	80	0	11.3	18.5	307								0.74	1.7	34.1	20.1	20.2	0.72	1.68	34.5	27.2	21.4		1	0	0	
MAYAKKA	38	259438		0 PRMGA/AVDA	33		0	86	120	60	0	9	289	246	1							0.73	139	19.86	5.2	5.3	0.74	1.5	20.5	5.4	5.45		1	1	1	
LAXMI	25			0 G4P3	41		0	86	120	70	0	10.2	121	160								0.81	2.5	44.2	71	7.2	0.84	24	40.1	7.06	7.05		1	0	0	
AARTI	27	196439		0 G3P11	39		0	86	110	70	0	10.6	8.9	140								0.68	1.6	43	34.5	0.7	16.7	40	15.2		1	0	0	0		
SARASWATI	24	252785		1 G3P12	35		0	83	100	100	0	11	111	1.5		1.1	0.1	19	14	201	13	0.4	0.6	13.8	32	10.7	10.9	1	11	0.64	1.4	30	10.6	10.7	1	1
LAVANIA	24	271923		1 PRMGA/AVDA	37		0	92	150	100	1	132	11.91	148	1	0.2	0.1	28	18	365	20	0.8	0.64	1.3	34.6	18.8	0.65	12	25.1	18.6	18.8		1	1	1	
NAZHIN	22	274424		0 PRMGA/AVDA	38		0	86	120	70	0	7	7.65	369								0.76	1.52	43	131	13.2	0.98	16	40	12.6	12.7		0	0	1	
NAZIM	27	266089		0 G3P12	37		0	88	120	80	0	13.2	12.5	240	1	0.5	0.1	30	27	275	15	0.5	0.64	1.3	34.6	18.6	18.5	20.7	14	25.4	8.5	8.6		1	1	0
ASUTA	21	20139		0 G2A1	40		0	112	130	90	0	81	9.89	247								0.71	1.4	19.8	5.6	5.7	0.74	1.6	20.1	5.5	5.6		1	1	1	
AKHONA	29	261789		0 G3P11	39		0	78	110	70	0	10.2	10.86	292								0.79	2.05	36.6	26.6	6.46	0.78	21	29.1	6.5	6.4		1	1	0	
SUPRIYA	26	287795		0 G2A1	39		0	112	130	90	0	10.7	16.13	227								0.89	2.16	40	131	13.2	0.72	2.8	40.1	12.6	12.61		1	1	0	
LAXMI	23	308846		0 PRMGA/AVDA	39		0	90	130	80	0	9.8	12.4	160								0.82	1.82	18.2	10.2	5.5	0.74	1.5	18.4	8.4	5.56		1	0	0	
ROOPA	21	34988		0 G3P11	35		0	90	130	80	1	10.6	16.4	198								0.58	1.78	17.9	7.4	6.9	0.61	1.86	17.8	7.4	6.92		1	0	0	
TANUJ	20	38848		0 PRMGA/AVDA	38		0	88	120	86	0	10.6	14.8	154								0.76	1.54	18.9	8.2	5.9	0.77	2.03	18.4	8.3	6.9		1	1	0	
LAUTHA	25	40784		0 G3P11A1	38		0	86	130	80	0	10.8	17.4	163								0.82	1.45	17.2	3.8	4.2	0.83	1.45	17.4	3.9	4.5		1	0	0	
AKSHITHA	26	40789		0 G3P11	40		0	90	130	80	0	9.8	16	163								0.71	1.42	19.2	37.2	8.3	8.32	0.74	10.8	8.3	8.2		1	1	0	
SHRUTI	25	42086		0 G3P11	38		0	86	130	90	0	11.2	14	210								0.78	1.34	1.9	6.2	5.9	0.78	1.25	1.9	6.2	5.9		1	0	0	
VASANTA	26	42082		0 G3P11A1	39		0	90	120	70	0	11.2	15.4	196								0.10	0.72	19.1	7.2	7.9	0.33	0.79	19.2	7.2	7.4		1	1	0	
VAISHNU	33	376517		0 G3P2A2	39		0	92	120	80	0	11.2	12.9	460																						

Sl No	Name	Age	Sex	Religion	Marital Status	Education	Occupation	Income	Assets	Liabilities	Net Worth	Health	Family	Community	Other	Remarks
22	SAN Name Box	4218	0	GP302	37	0	102	114	80	0	10.8	9.8	198	0		0.71 1.81 30.9 16.1 7.6 0.7 1.8 32 19.6 8.7 1 0 0
23	ASHA	4493	0	GP311	39	0	88	106	70	0	9.8	16.1	174	0		0.69 1.69 32.9 16.6 8.9 0.72 1.76 30.8 18 7.2 1 0 0
25	BHAVANA	4567	0	PRIMGRAVIDA	37	0	98	140	90	1	9.8	11.4	146	1	0.6	0.2 56 48 114 32 0.6 0.62 1.55 31.1 19.6 10.6 0.69 1.29 29.9 24 10 1 0 1
22	PADMINI	4663	0	GP311	37	0	86	118	74	0	12.1	13.6	206	0		0.68 1.57 31.9 18.3 8.3 0.71 1.73 32.2 17.7 7.9 1 0 0
25	RAJESHWARI	4884	0	G2A1	37	1	102	150	100	1	9	8.4	98	1	1.4	0.4 88 46 148 40 1.1 0.66 1.32 31.3 23.6 9.8 0.74 1.88 32.4 17.8 9 1 0 1
25	RENJKA	4905	0	GP303	38	0	90	110	70	0	11.1	10.9	198	0		0.74 1.88 32.4 17.8 9 0.73 1.54 30.6 19.1 6.7 1 0 0
23	ROOPA	4981	0	GP311	40	0	104	116	70	0	10.6	14.1	202	0		0.7 1.65 30.5 20 7.8 0.72 1.9 33.1 18.7 8.5 1 1 0
24	BASAMMA	5005	0	GP311	37	0	86	110	70	0	10.1	11.1	219	0		0.75 1.58 32.2 17.4 9.2 0.69 1.83 21.7 19.3 6.9 1 0 0
24	SAVITHI	5246	1	PRIMGRAVIDA	36	1	106	150	100	1	10.4	14.1	190	1	0.7	0.3 52 23 106 24 0.6 0.62 1.41 26.6 21.8 10.4 0.68 1.23 28.6 20 9.7 0 1 0
22	CHINAMMA	5321	0	PRIMGRAVIDA	40	0	90	130	80	0	11	15.4	194	0		0.75 1.58 32.2 17.7 9.2 0.7 1.79 31.1 19.3 6.9 1 0 0
24	ASHWINI	5493	0	GP311	37	0	90	110	70	0	11	11.4	160	0		0.73 1.6 33.5 19.4 9 0.72 1.82 30.2 18.8 8.5 1 1 0
27	GEETA	5529	0	GP302	38	0	90	106	70	0	11	16.4	201	0		0.74 1.55 31.3 16.4 9.4 0.68 1.8 30.2 18.8 7.5 1 1 0
21	SANA	5987	0	PRIMGRAVIDA	39	0	96	110	70	0	10.4	12.4	198	0		0.68 1.8 31.1 18.1 7.3 0.7 1.74 30.3 17.6 8.6 1 0 0
23	BHAGRATHI	5914	0	GP311	40	0	90	124	70	0	10.6	15.4	211	0		0.72 1.63 31.8 20.1 7 0.69 1.71 31 18.9 7.6 1 1 0
35	AISHA	5517	1	GP311	36	1	96	170	100	1	9.6	7.1	123	1	1.1	0.3 40 32 109 24 0.8 0.61 1.33 29.1 19.2 10.4 0.62 1.41 31.8 21 10.5 0 1 1
23	SHABANA	5362	1	PRIMGRAVIDA	34	1	106	170	106	1	10.6	18.1	160	1	1	0.2 28 0.9 0.58 1.23 30.3 22.7 9.7 0.63 1.25 22.3 20.6 9.9 0 1 1
26	NANDINI	5755	1	GP303	37	1	116	180	110	1	11.1	13.1	214	1	0.6	0.1 42 40 136 40 1.1 0.58 1.23 30.3 22.7 9.7 0.63 1.25 28.3 20.6 9.9 1 1 1
24	SHAMSHAD	6183	0	GP311	38	0	96	160	90	1	11.6	17.4	246	1	0.8	0.1 46 34 148 30 0.7 0.6 1.54 28.8 21.8 9.6 0.62 1.54 29.8 23.8 10.6 1 0 0
34	INDIRA	5812	0	GP311A1	35	0	90	140	90	1	12.6	21.1	214	1	0.6	0.1 41 28 131 28 0.6 0.69 1.21 30.1 20.5 10.2 0.63 1.32 30.5 19.5 10.8 0 1 0
22	INDRA	6894	1	PRIMGRAVIDA	39	0	104	180	100	1	8.8	14.1	186	1	0.6	0.1 84 56 116 30 0.8 0.66 1.55 33.6 23.4 9.8 0.6 1.4 30.2 22 10.5 1 1 0
34	PREETI	7351	0	PRIMGRAVIDA	38	0	94	140	90	1	8.1	16.4	210	1	1.2	0.2 46 24 116 34 0.6 0.61 1.12 27.2 23.1 11.3 0.75 1.5 27.4 22.4 11.4 1 1 0
22	NIDA	7394	0	PRIMGRAVIDA	36	0	90	140	90	0	12.1	9.1	260	1	0.6	0.2 52 30 110 34 0.6 0.62 1.67 24.7 18.2 9.8 0.61 1.62 24.5 18.24 9.7 0 1 0
24	ROOPA	7320	1	GP311A1	37	1	90	180	100	1	10.4	9.4	180	1	0.7	0.2 96 58 134 40 0.9 0.55 1.1 28.9 19.7 10.6 0.57 1.12 27.1 18.9 10.5 1 1 1
24	JYOTHI	7342	0	GP311	39	1	92	150	100	1	0.9	16.1	190	1	1.4	0.4 91 52 161 39 0.7 0.7 1.35 34.1 20.3 10.1 0.69 1.43 33.5 20.4 10.5 1 1 1
20	ANJUME	7543	0	PRIMGRAVIDA	39	0	90	150	90	1	11.3	11.2	206	1	0.7	0.2 66 41 106 26 0.6 0.58 1.4 26.3 22.5 11 0.6 1.3 25.3 21.8 11.2 1 1 0
22	POOJA	7710	0	PRIMGRAVIDA	39	0	90	160	100	1	10.1	17.1	183	1	0.7	0.2 90 42 118 34 0.6 0.6 1.53 31.5 21.9 9.4 0.61 1.55 30.8 20.6 9.8 1 1 0
27	VIDYA	7740	0	PRIMGRAVIDA	39	0	98	164	98	1	9.9	10.53	168	1	5.1	1.1 58 110 134 25 0.8 0.68 1.01 29.7 24.3 10.3 0.66 1.09 28.7 24.1 10.1 0 1 1
22	NIDA	7929	0	PRIMGRAVIDA	36	0	90	150	90	0	10.8	12.02	190	0.6	0.1	28 13 130 15 0.4 0.57 1.28 33.2 19.8 10.8 0.6 1.25 32.1 19.7 10.5 0 0 0
25	LAXMI	8404	1	PRIMGRAVIDA	38	1	90	190	110	1	13.1	12.08	136	1	0.5	0.1 28 13 114 18 0.6 0.64 1.15 25.4 25.1 9.5 0.6 1.1 24.9 25.2 9.8 1 1 1
31	PARVATI	8005	0	PRIMGRAVIDA	35	0	92	150	96	1	10.3	12.2	209	1	0.5	0.1 16 12 129 10 0.5 0.63 1.32 27.8 21.4 11.2 0.61 1.28 25.1 22.4 11 0 1 0
25	SABHA	8621	1	PRIMGRAVIDA	28	1	102	190	110	1	12	8.04	140	1	0.8	0.2 80 48 136 30 0.9 0.59 1.6 32.4 22.8 10.9 0.6 1.58 31.4 21.8 10.2 0 0 1
20	BHAGYASHREE	8606	1	PRIMGRAVIDA	24	1	118	180	110	1	9.9	12.1	150	1	0.5	0.1 64 44 160 26 0.9 0.61 1.23 28.2 23.2 9.7 0.62 1.39 26.1 20.3 10.2 0 0 1
29	BEMILA	8743	0	GP311A1	36	0	88	150	90	0	12.5	10.25	162	1	0.7	0.2 36 24 110 26 0.4 0.66 1.39 26.1 20.6 10.2 0.72 1.46 30.6 19.3 10 0 1 0
27	NASIMA	8929	0	GP302	37	0	88	150	90	1	8.1	13.2	180	1	0.6	0.1 34 26 108 26 0.6 0.72 1.46 30.6 19.3 10 0.69 1.28 28.5 22.1 10.4 1 1 0
22	ASMA	9696	0	PRIMGRAVIDA	40	0	91	140	100	0	11.2	13.1	184	1	0.5	0.2 34 28 112 22 0.6 0.69 1.29 28.5 22.1 10.4 0.61 1.26 29.1 20.8 11.1 1 0 0
22	BHAGYASHREE	9703	0	GP21	39	0	88	150	110	1	11.6	10.1	231	1	0.8	0.2 40 28 114 30 0.7 0.01 1.26 29.1 20.8 11.1 0.58 1.32 31 21.5 9.9 1 1 0
20	PREMA	9735	1	PRIMGRAVIDA	35	0	98	160	110	1	9.9	11.44	361	1	0.6	0.2 39 26 110 28 0.6 0.58 1.32 31 29.5 9.9 0.62 1.1 27.3 20.4 10.4 0 1 1
24	SWATI	9925	0	GP304	39	0	98	140	100	0	12.6	19.1	209	1	1	0.2 40 28 121 27 0.8 0.62 1.1 27.3 20.4 10.7 0.63 1.5 30.1 18.5 10.2 1 0 0
37	KAVYA	10158	0	GP304A1	39	0	76	150	90	0	12.4	16.3	250	1	0.4	0.1 40 31 109 28 0.6 0.64 1.51 30 18.7 10.3 0.62 1.5 30.1 18.5 10.2 1 0 0
20	LAXMI	10019	1	PRIMGRAVIDA	35	0	110	160	120	1	12.4	7.4	188	1	0.8	0.2 46 32 116 40 0.9 0.62 1.08 33.5 22.3 9.6 0.58 1.4 25.4 21.2 10.5 0 0 1
21	SIDALINGAMMA	10124	1	PRIMGRAVIDA	38	0	106	170	100	1	12.4	16.34	154	1	0.7	0.2 62 31 170 30 0.8 0.56 1.42 25.6 21 10.5 0.62 1.4 31.2 20.5 10.5 1 1 0
22	SHRDEVI	10256	0	PRIMGRAVIDA	39	0	106	150	110	1	10.1	20.1	230	1	0.8	0.2 77 51 109 32 0.7 0.63 1.38 31.2 20.5 11 0.61 1.27 32.1 23.8 9.4 1 1 0
24	SANGEETA	10361	0	PRIMGRAVIDA	36	0	106	160	100	0	9.9	12.4	186	1	0.5	0.1 42 30 110 30 0.6 0.6 1.28 32.2 23.9 9.3 0.64 1.4 26.4 21.7 10.4 0 0 0
23	VEDNA	10388	0	GP311	40	0	104	180	100	1	11	12.1	260	1	0.4	0.1 38 24 110 31 0.5 0.65 1.6 27.4 22.7 10.8 0.64 1.38 33.6 24.1 11.4 1 1 0
22	SUMA	10264	1	PRIMGRAVIDA	34	0	90	160	110	1	12.1	8.1	208	1	0.9	0.2 52 31 108 30 0.8 0.67 1.34 33.7 24 11.5 0.58 1.26 28.7 19.1 9.7 1 1 1
37	SHANTAMMA	10504	1	GP304A2	33	0	110	170	100	1	10.1	12.4	192	1	0.6	0.2 48 26 109 28 0.6 0.59 1.27 28.8 19.2 9.8 0.68 1.2 30.1 21.7 10 0 1 1
20	TANYA	10122	0	PRIMGRAVIDA	35	0	106	170	106	1	8.8	13.1	196	1	0.4	0.1 42 28 123 28 0.6 0.08 1.21 30.1 21.8 10.4 0.61 1.44 34.6 22.7 10.3 0 1 1
19	NETRAVATI	10889	0	PRIMGRAVIDA	29	1	88	150	110	1	7.4	15.34	300	1	0.9	0.2 42 31 129 33 0.8 0.67 1.1 26.7 19.4 10.9 0.57 1.32 32.9 23 10.4 0 0 1
22	AKSHATA	11192	1	GP311A1	39	0	88	160	110	1	10.1	13.08	90	1	0.8	0.2 39 24 112 29 0.7 0.57 1.32 32.9 23 10.4 0.62 1.33 29.3 20 9.6 1 1 0
20	POOJA	11302	0	PRIMGRAVIDA	31	0	104	150	100	1	11	20.9	337	1	0.5	0.2 49 32 116 32 0.6 0.62 1.33 29.3 20 9.6 0.56 1.2 31.9 21.3 10.7 0 0 1

ETHICAL COMMITTEE CLEARANCE




BLDE
(DEEMED TO BE UNIVERSITY)
Declared as Deemed to be University u/s 3 of UGC Act, 1956
Accredited with 'A' Grade by NAAC (Cycle-2)
The Constituent College

SHRI B. M. PATIL MEDICAL COLLEGE, HOSPITAL & RESEARCH CENTRE, VIJAYAPURA
BLDE (DU)/IEC/ 897/2022-23 10/4/2023

INSTITUTIONAL ETHICAL CLEARANCE CERTIFICATE

The Ethical Committee of this University met on **Saturday, 18th March, 2023 at 11.30 a.m. in the CAL Laboratory, Dept. of Pharmacology**, scrutinizes the Synopsis/ Research Projects of Post Graduate Student / Under Graduate Student /Faculty members of this University /Ph.D. Student College from ethical clearance point of view. After scrutiny, the following original/ corrected and revised version synopsis of the thesis/ research projects has been accorded ethical clearance.

TITLE: "PROSPECTIVE CASE-CONTROL STUDY ON MATERNAL OPHTHALMIC ARTERY DOPPLER VELOCIMETRY IN EVALUATION OF PRE-ECLAMPSIA".

NAME OF THE STUDENT/PRINCIPAL INVESTIGATOR: DR.SHARANABASAVA S KULKARNI

NAME OF THE GUIDE: DR.SHREEDEVI KORI , ASSOCIATE PROFESSOR, DEPT. OF OBSTETRICS AND GYNAECOLOGY.

Dr. Santoshkumar Jeevangi
Chairperson
IEC, BLDE (DU),
VIJAYAPURA

**Chairman,
Institutional Ethical Committee,
BLDE (Deemed to be University)
Vijayapura**



Dr. Akram A. Naikwadi
Member Secretary
IEC, BLDE (DU),
VIJAYAPURA

**MEMBER SECRETARY
Institutional Ethics Committee
BLDE (Deemed to be University)
Vijayapura-586103, Karnataka**

Following documents were placed before Ethical Committee for Scrutinization.

- Copy of Synopsis/Research Projects
- Copy of inform consent form
- Any other relevant document

Smt. Bangaramma Sajjan Campus, B. M. Patil Road (Sholapur Road), Vijayapura - 586103, Karnataka, India.
BLDE (DU): Phone: +918352-262770, Fax: +918352-263303, Website: www.bldeu.ac.in, E-mail: office@bldeu.ac.in
College: Phone: +918352-262770, Fax: +918352-263019, E-mail: bnpmc.principal@bldeu.ac.in

PLAGIARISM

Sharan Kulkarni

PROSPECTIVE CASE-CONTROL STUDY ON MATERNAL
OPHTHALMIC ARTERY DOPPLER VELOCIMETRY IN EVALUATI...

BLDE University

Document Details

Submission ID
trn:oid:::3618:86389672

Submission Date
Mar 17, 2025, 6:51 PM GMT+5:30

Download Date
Mar 17, 2025, 6:54 PM GMT+5:30

File Name
FULL THESIS plaggggggggg (1).docx

File Size
2.2 MB

116 Pages

17,235 Words

104,421 Characters

10% Overall Similarity

The combined total of all matches, including overlapping sources, for each database.

Filtered from the Report

- Bibliography
- Quoted Text
- Small Matches (less than 10 words)

Exclusions

- 1 Excluded Website

Match Groups

- 107 Not Cited or Quoted 9%
Matches with neither in-text citation nor quotation marks
- 8 Missing Quotations 1%
Matches that are still very similar to source material
- 0 Missing Citation 0%
Matches that have quotation marks, but no in-text citation
- 0 Cited and Quoted 0%
Matches with in-text citation present, but no quotation marks

Top Sources

- 9% Internet sources
- 8% Publications
- 0% Submitted works (Student Papers)

Integrity Flags

0 Integrity Flags for Review
No suspicious text manipulations found.

Our system's algorithms look deeply at a document for any inconsistencies that would set it apart from a normal submission. If we notice something strange, we flag it for you to review.

A Flag is not necessarily an indicator of a problem. However, we'd recommend you focus your attention there for further review.

YT Mu

